Anatomy of the Chest on Images

David S. Feigin, MD
COL, MC, USA
Professor of Radiology
USUHS



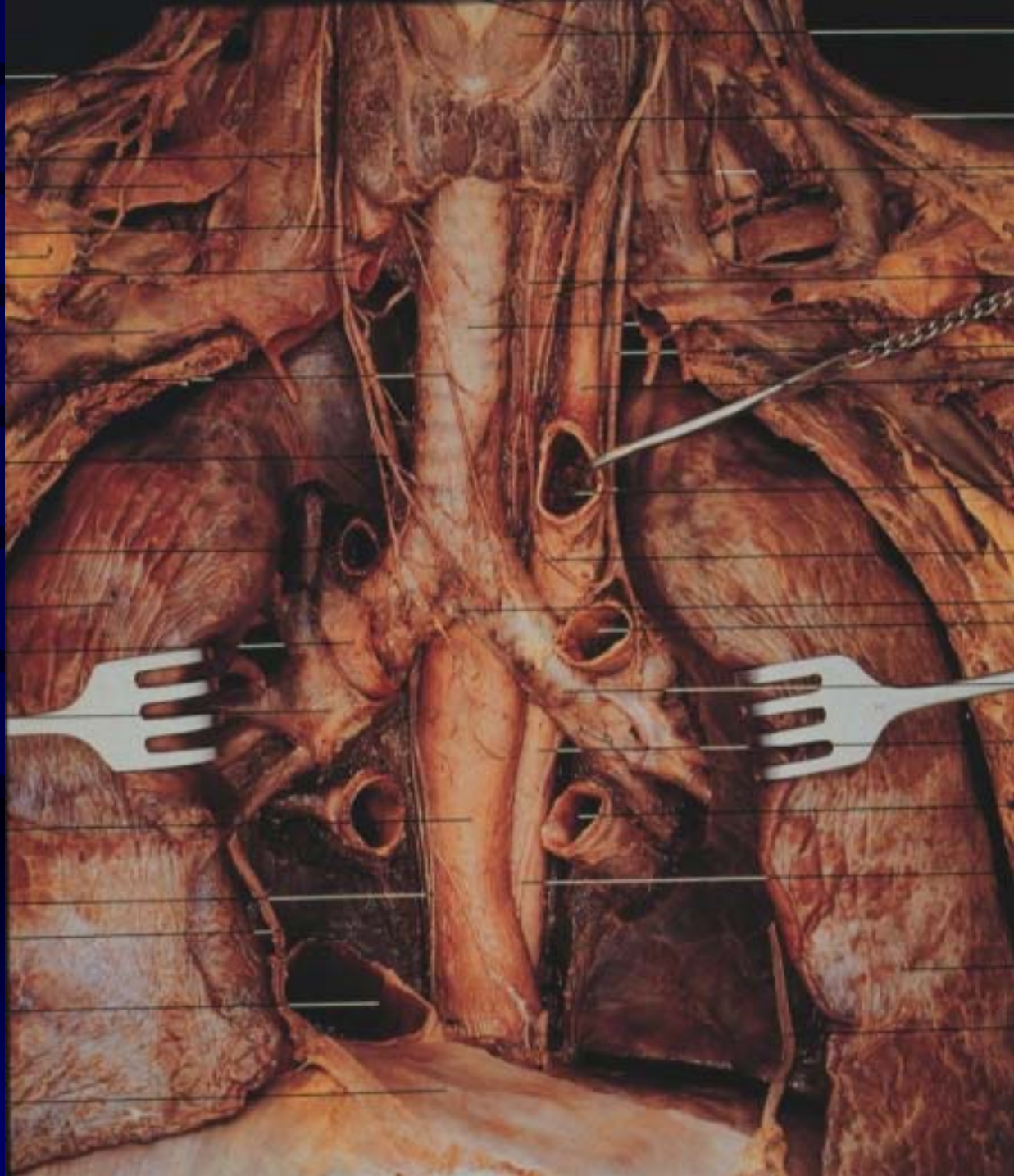

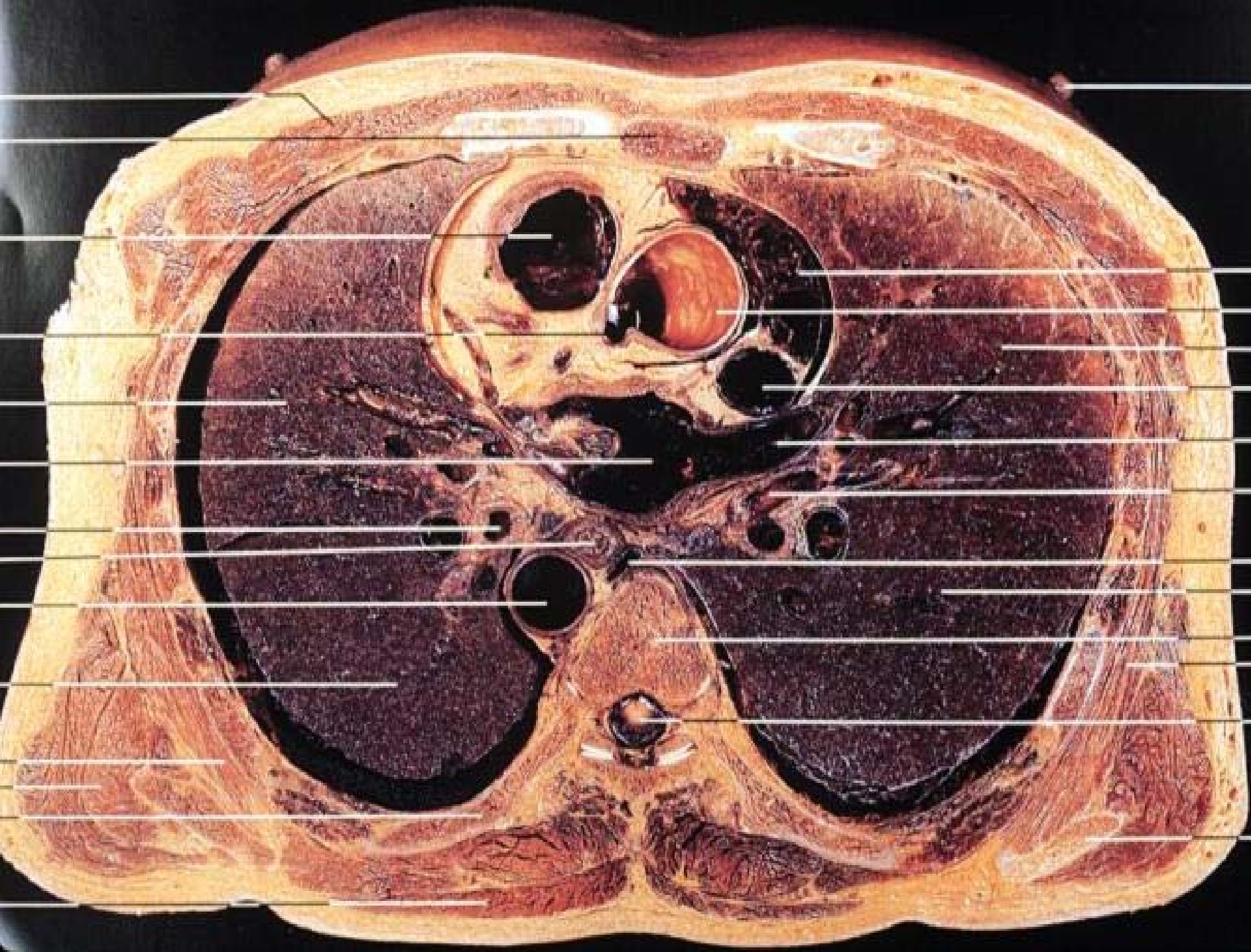

Images for Anatomy

Air in lungs and airways

Blood in vessels

Correlation with clinical medicine



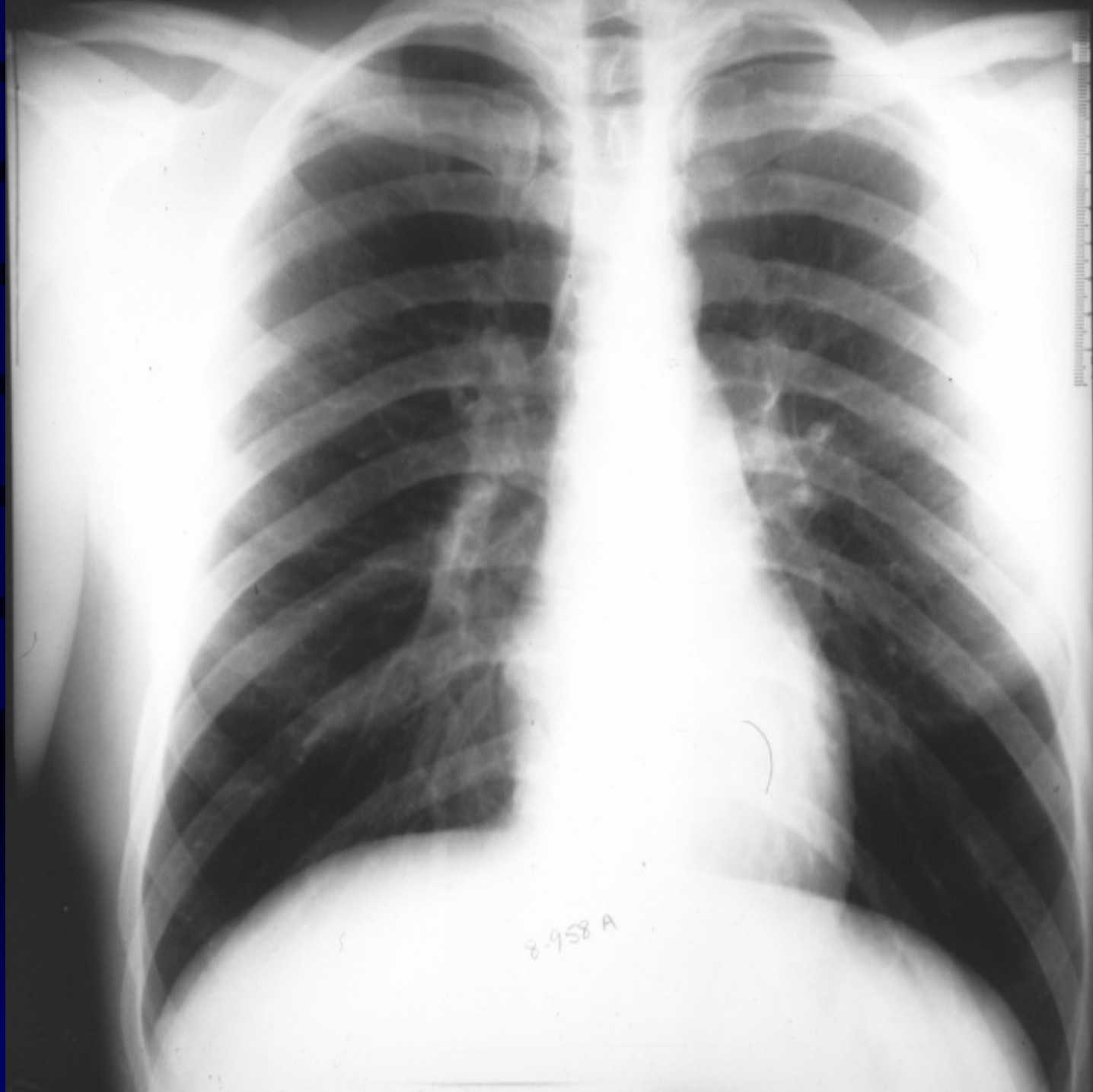

Plain Film Densities

- Air
- Soft tissues including fat and blood
 - Calcium
- Contrast and metals

Im:11 +C

MAY 10, 2000
512

DFOV 32.0cm
STND



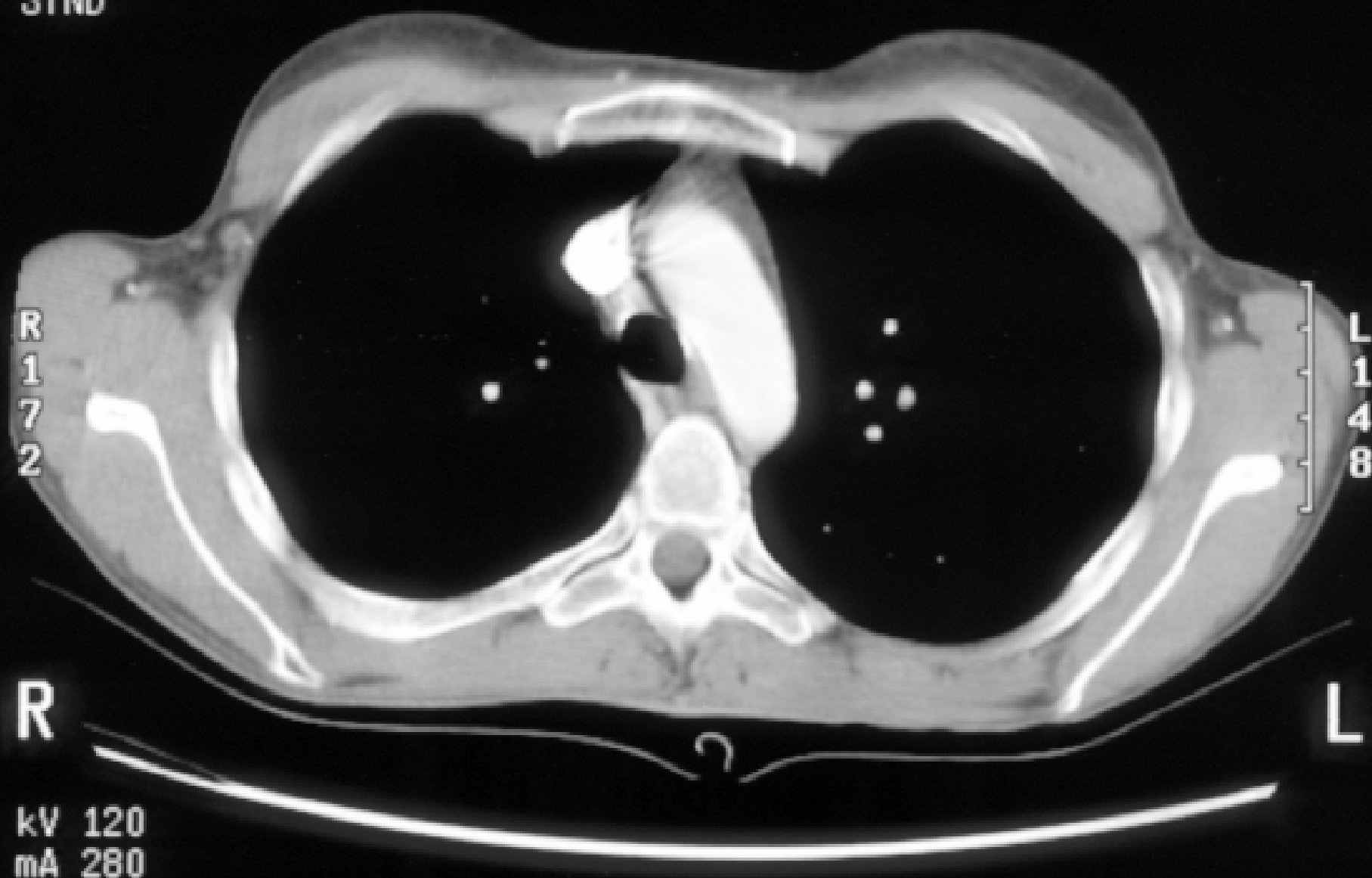

CT Densities

- Air
- Fat
- Clear fluids and transudates
- Soft tissue including blood
 - Calcium
- Metal and Contrast material

Intravenous Contrast
makes blood appear
as metal

CT for Anatomy of the Chest

- Cross sections
 - eliminate overlap
- More densities
 - more structures visible

SN I117.7

Im:15 +C

MAY 10, 2000

512

DFOV 32.0cm

STND

R
1
7
2

L
1
4
8

R

L

kV 120

mA 280



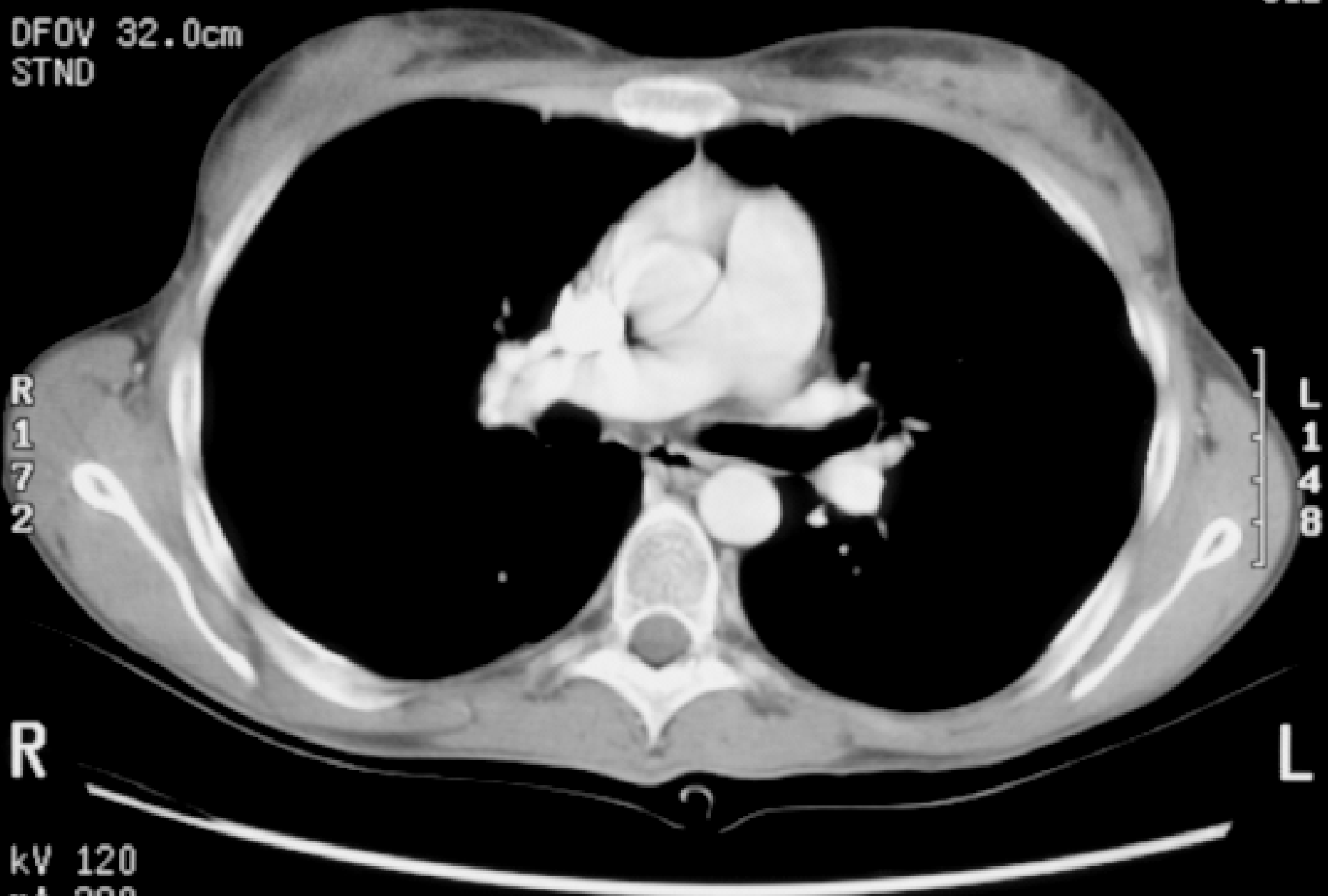

SN 1117.7

Im:15 +C

MAY 10, 2000

512

DFOV 32.0cm

LUNG

R
1
7
2

L
1
4
8

R

L

kV 120

mA 280



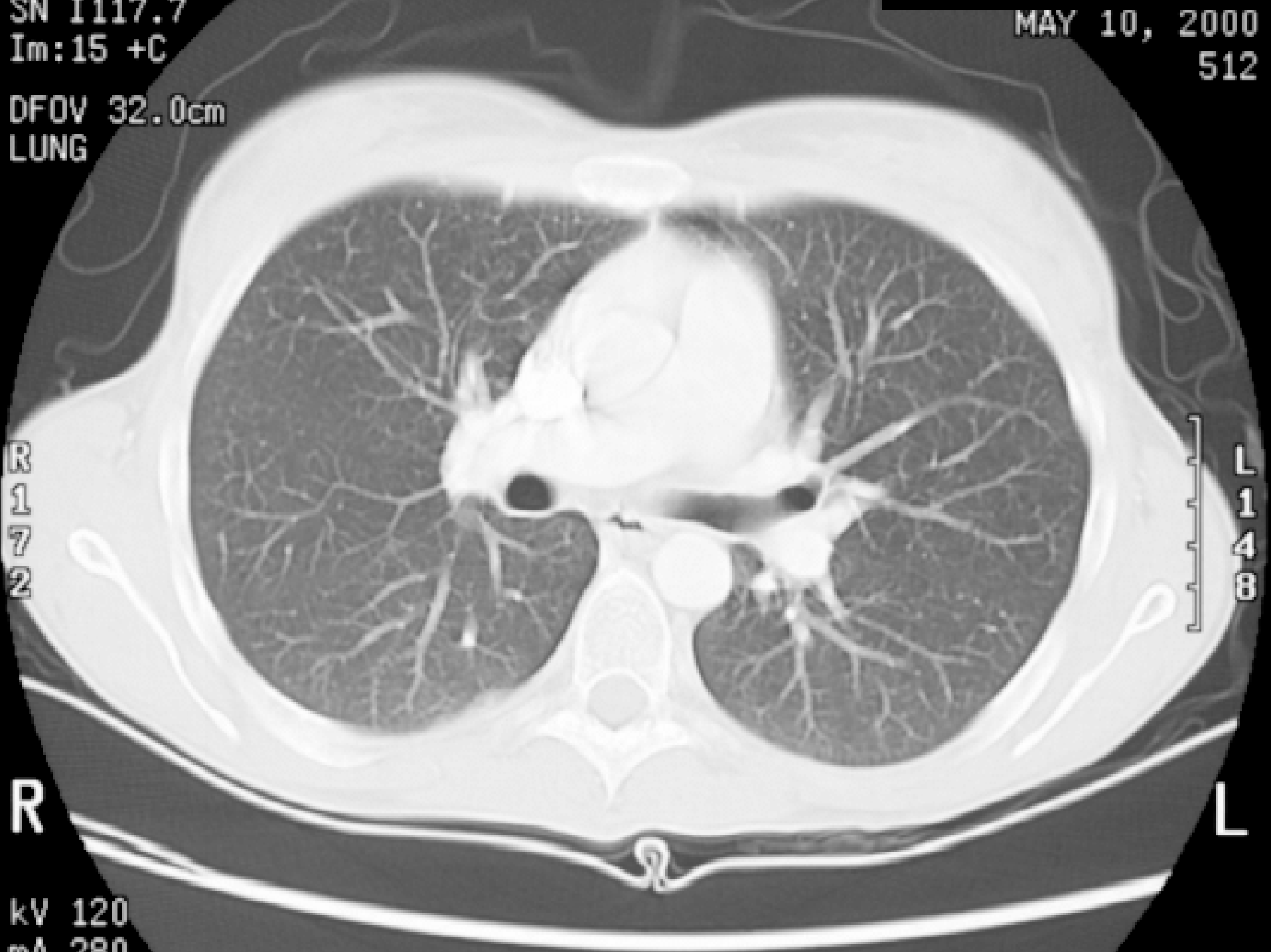

Lungs

- Vessels - pulmonary arteries and veins
 - symmetric
 - branch, taper and diverge
- Fissures
 - visible as watersheds
 - (gaps between vessel groups)

SN 1117.7

Im:15 +C

MAY 10, 2000

512

DFOV 32.0cm

LUNG

R
1
7
2

L
1
4
8

R

L

kV 120

mA 280



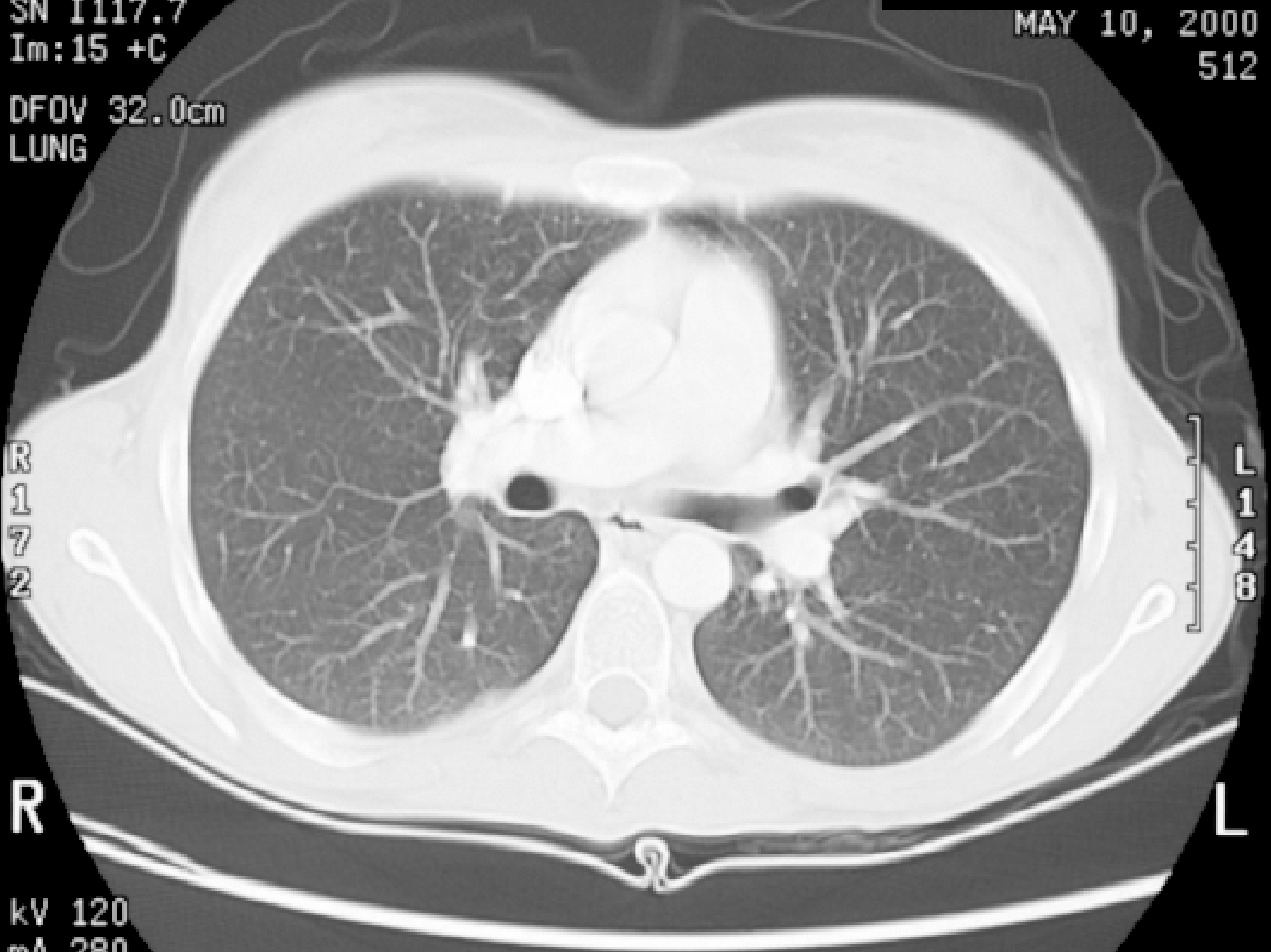

Trachea and Main Bronchi

Carina - just below aortic arch

Right bronchus

- Divides in mediastinum

- Upper lobe - highest bronchus

- Intermedius to middle and lower lobes

Left bronchus

- Divides in hilum





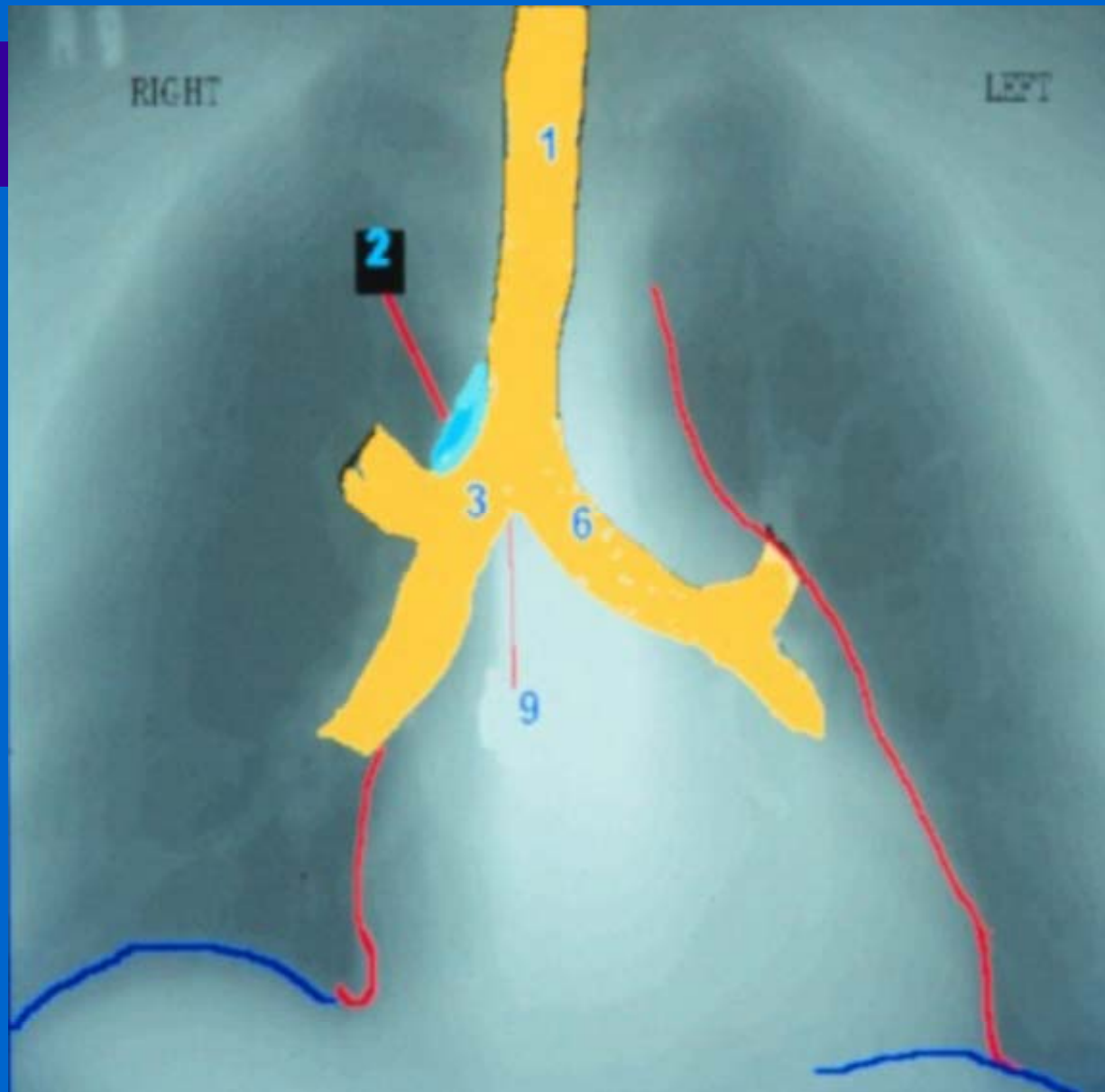

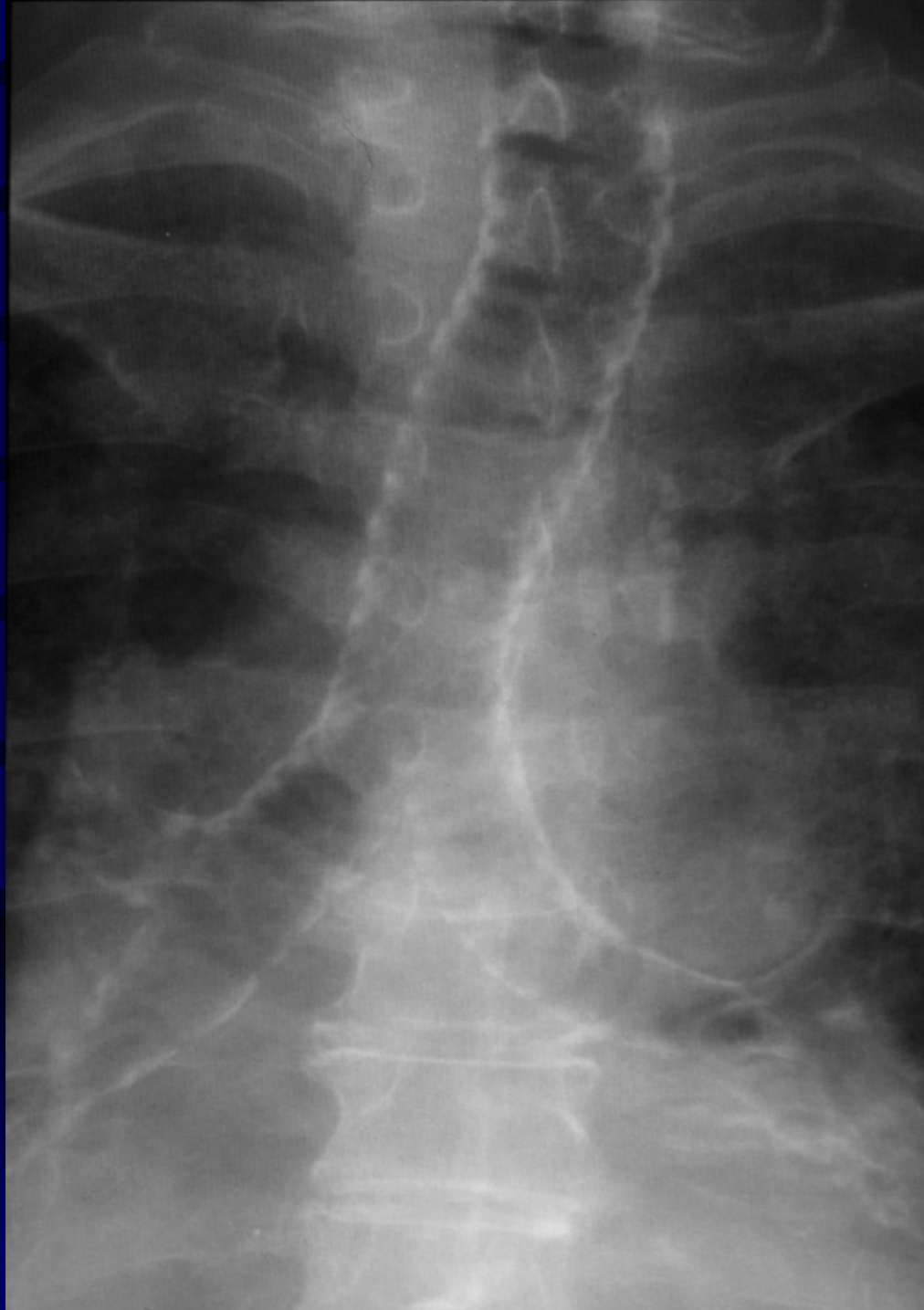

Esophagus

Posterior to
trachea
and heart



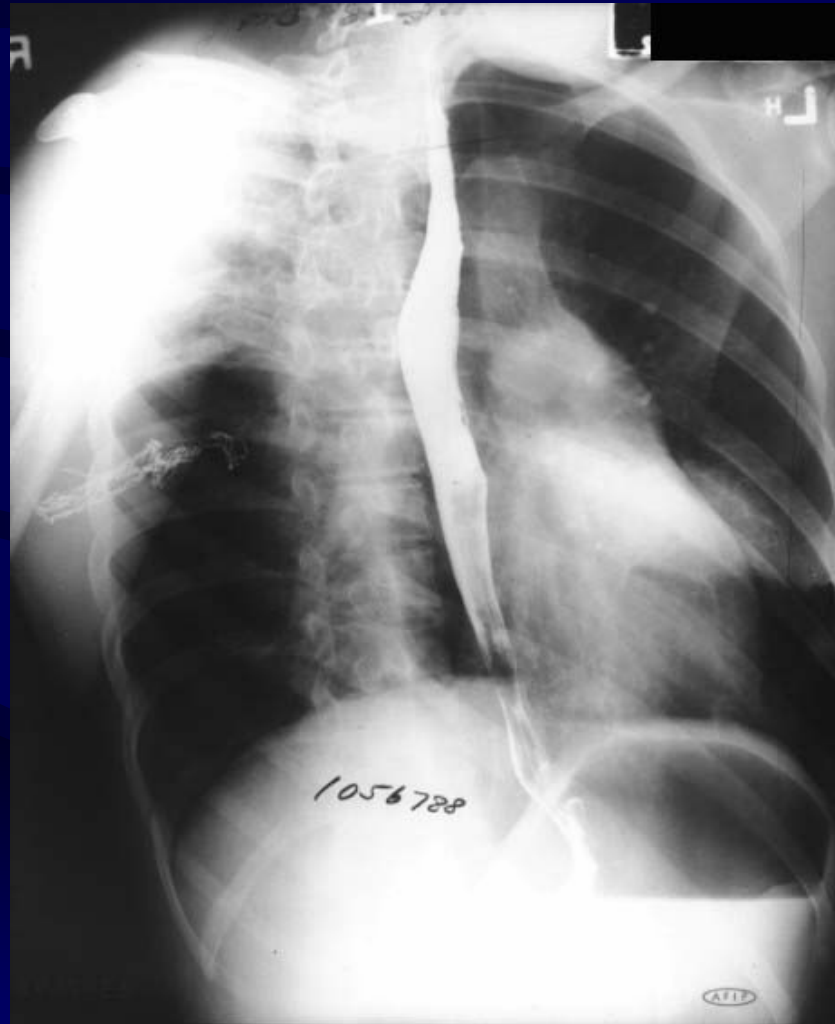

Pathway of Blood in the Chest

- Systemic veins
- Right heart
- Pulmonary arteries
- Pulmonary veins
- Left heart
- Aorta and systemic arteries

Systemic veins

Anterior to arteries and trachea

Right margin of mediastinum

SVC formed at level of aortic arch by
brachiocephalic veins



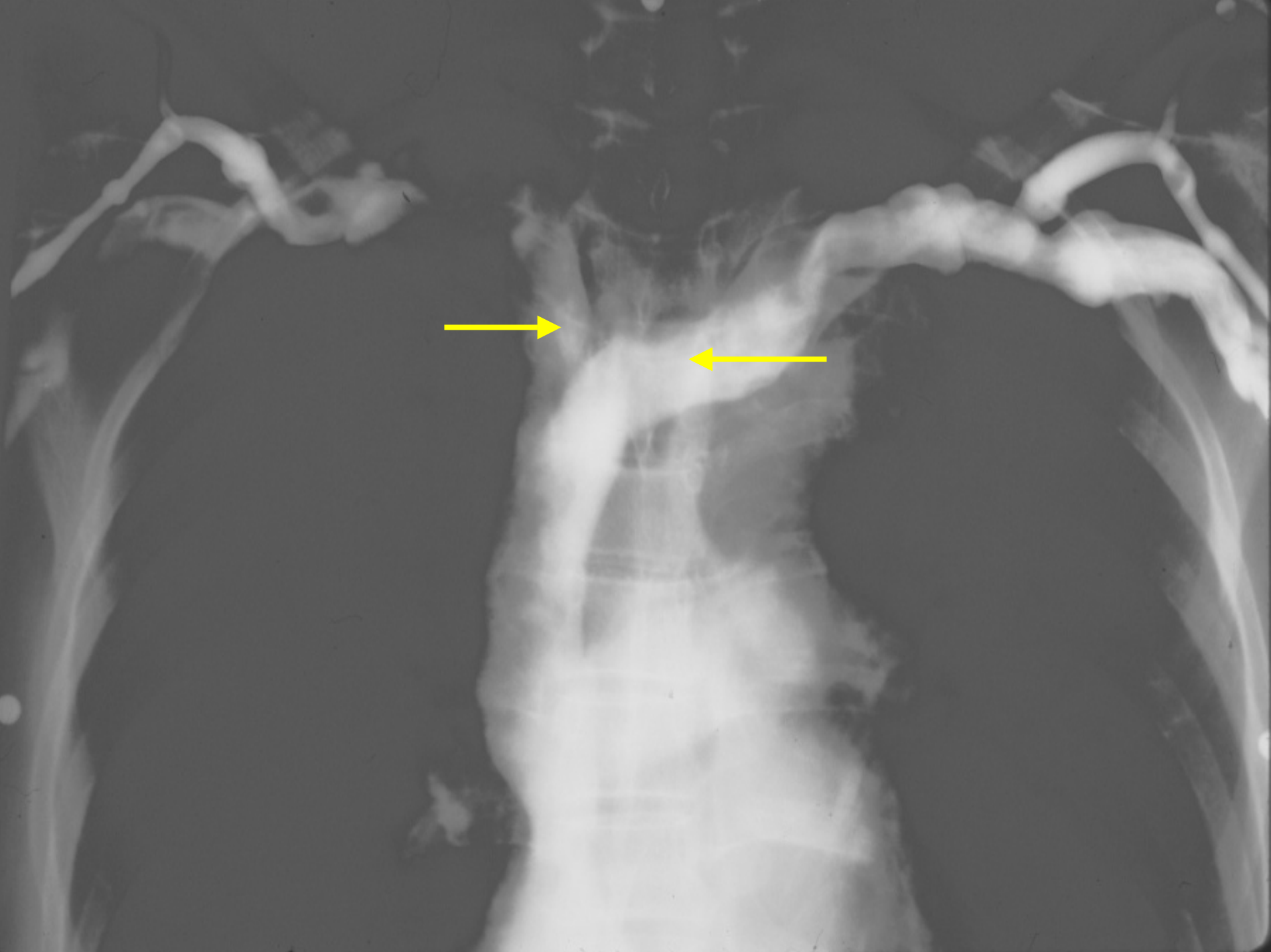

RIGHT





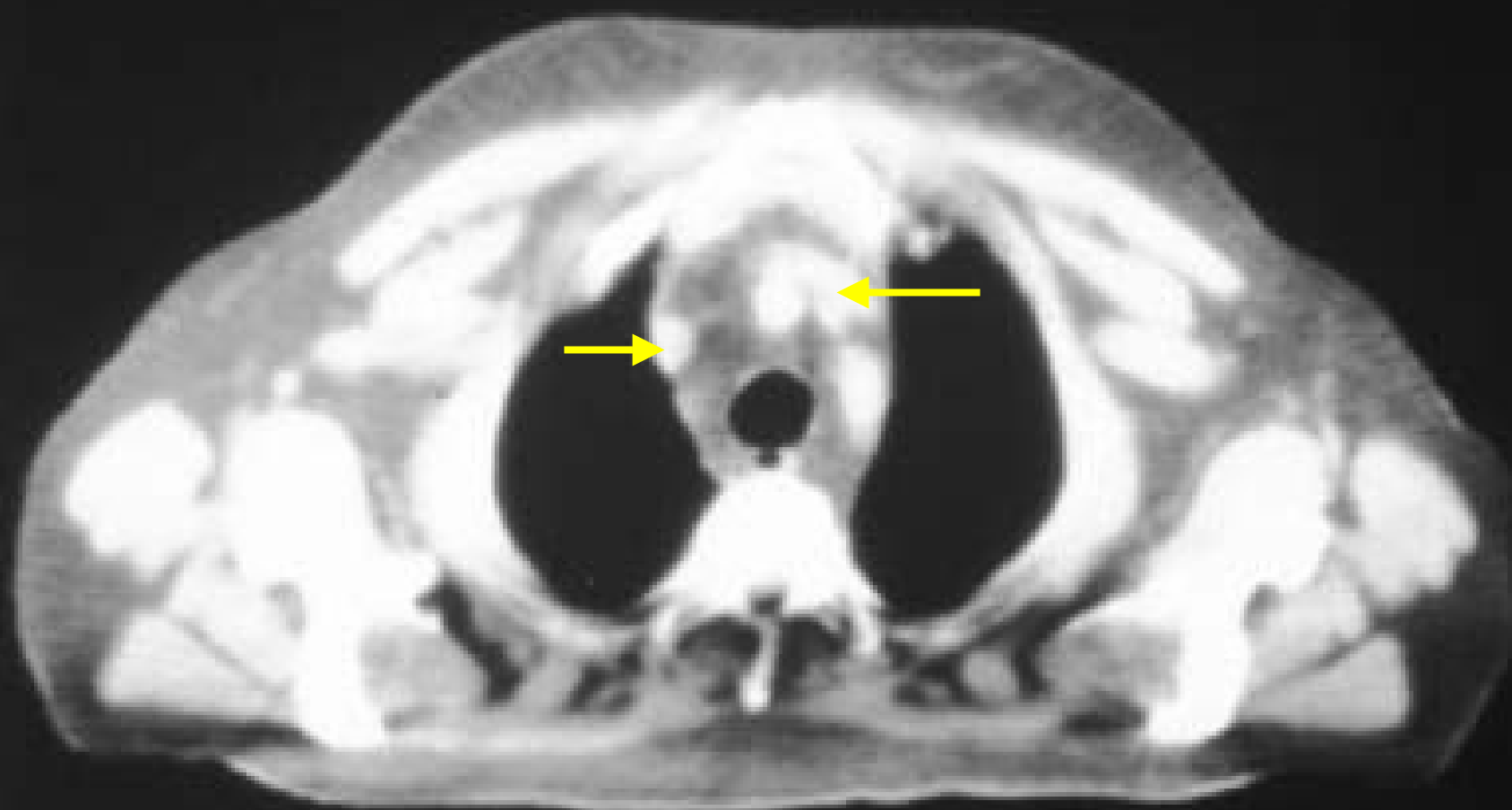

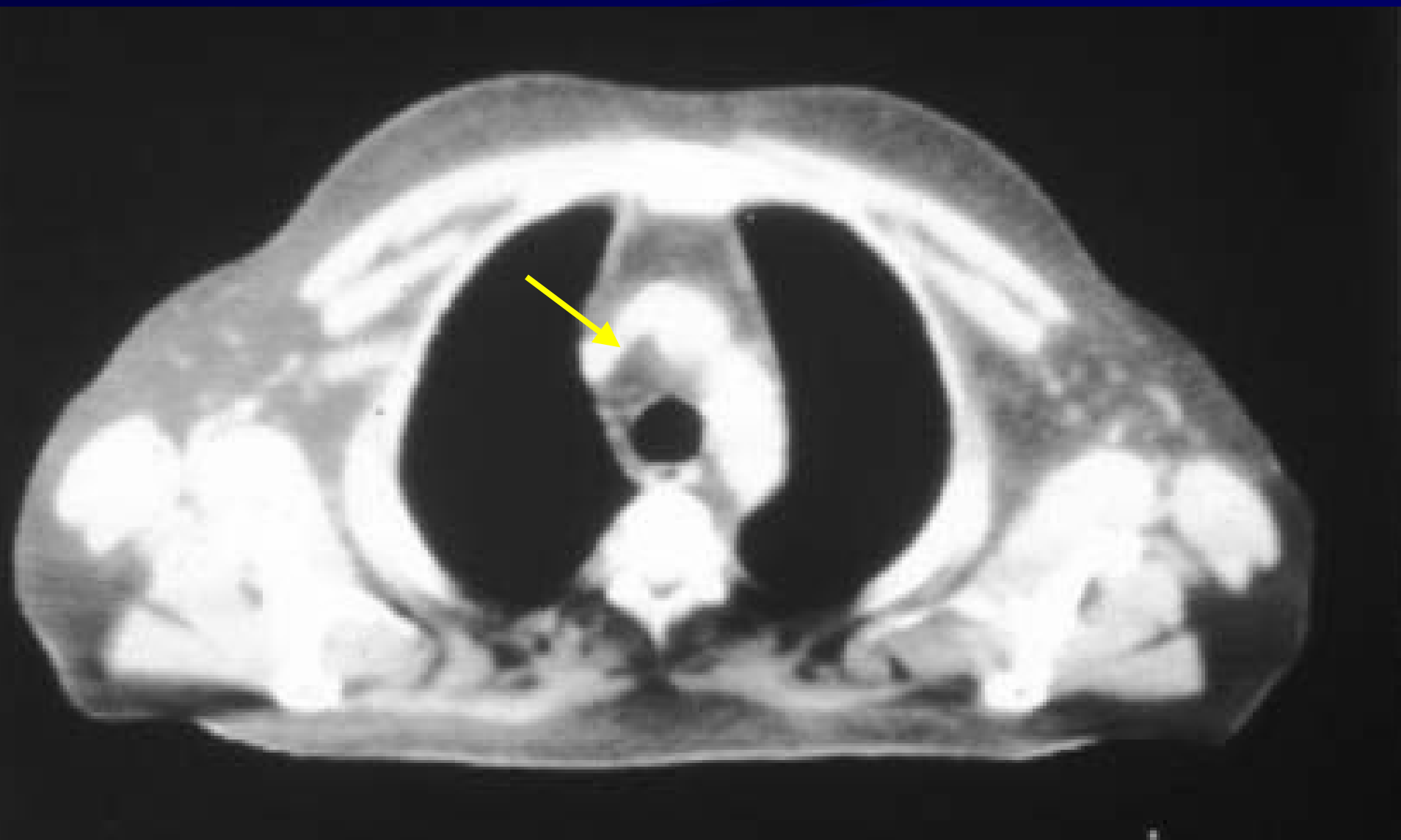

SN 168.7

Im:8 +C

MAY 10, 2000

512

DFOV 32.0cm

STND



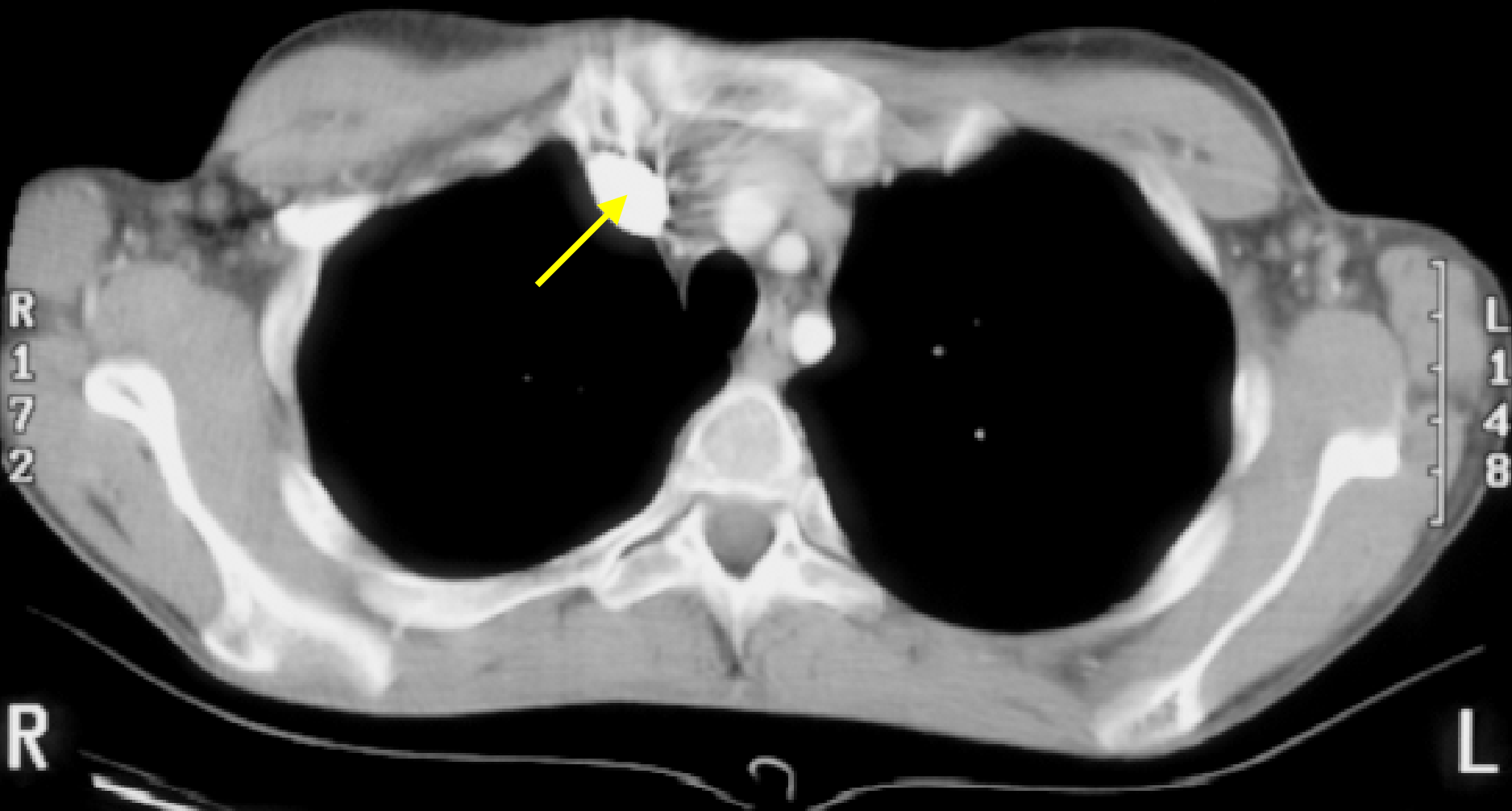

R
1
7
2

L
1
4
8

R

L

kV 120

mA 280

Im:11 +C

MAY 10, 2000
512

DFOV 32.0cm
STND



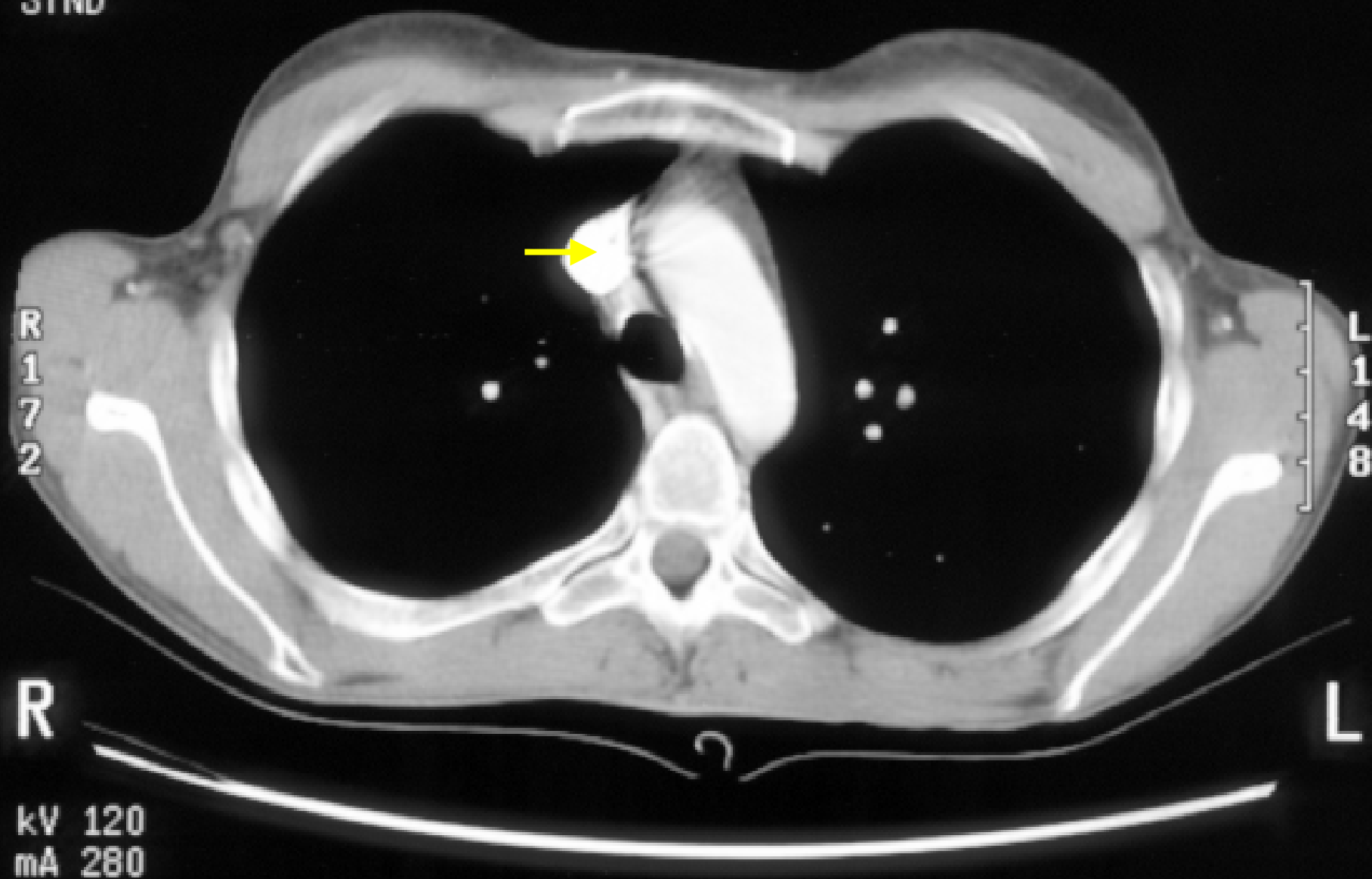

RIGHT



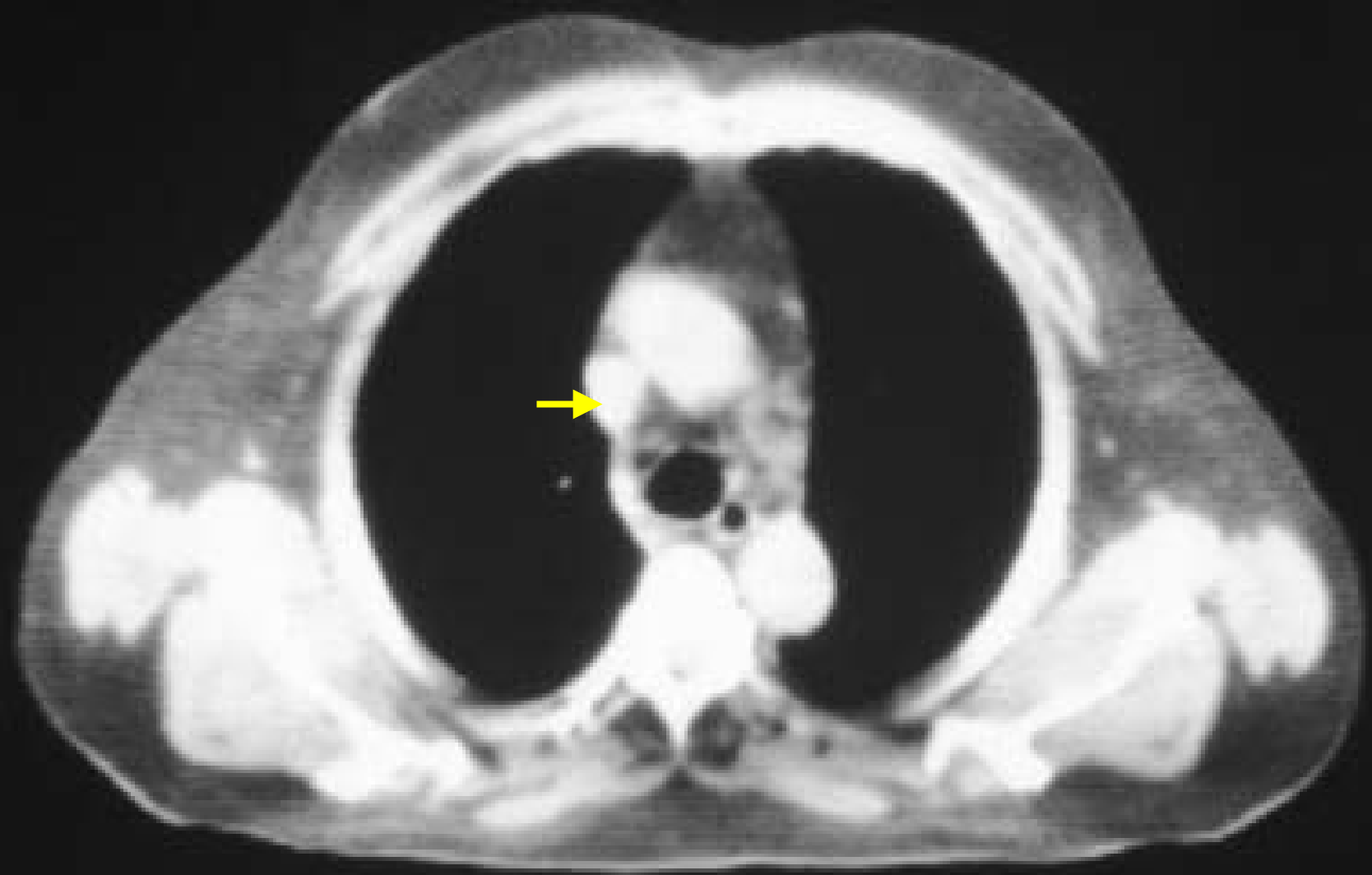

Azygous System

- Arch of azygous
 - enters posterior SVC
 - above right main bronchus
 - around right side of trachea
- Azygous vein
 - right and posterior to esophagus
 - anterior to spine
- Hemiazygous - left

RIGHT



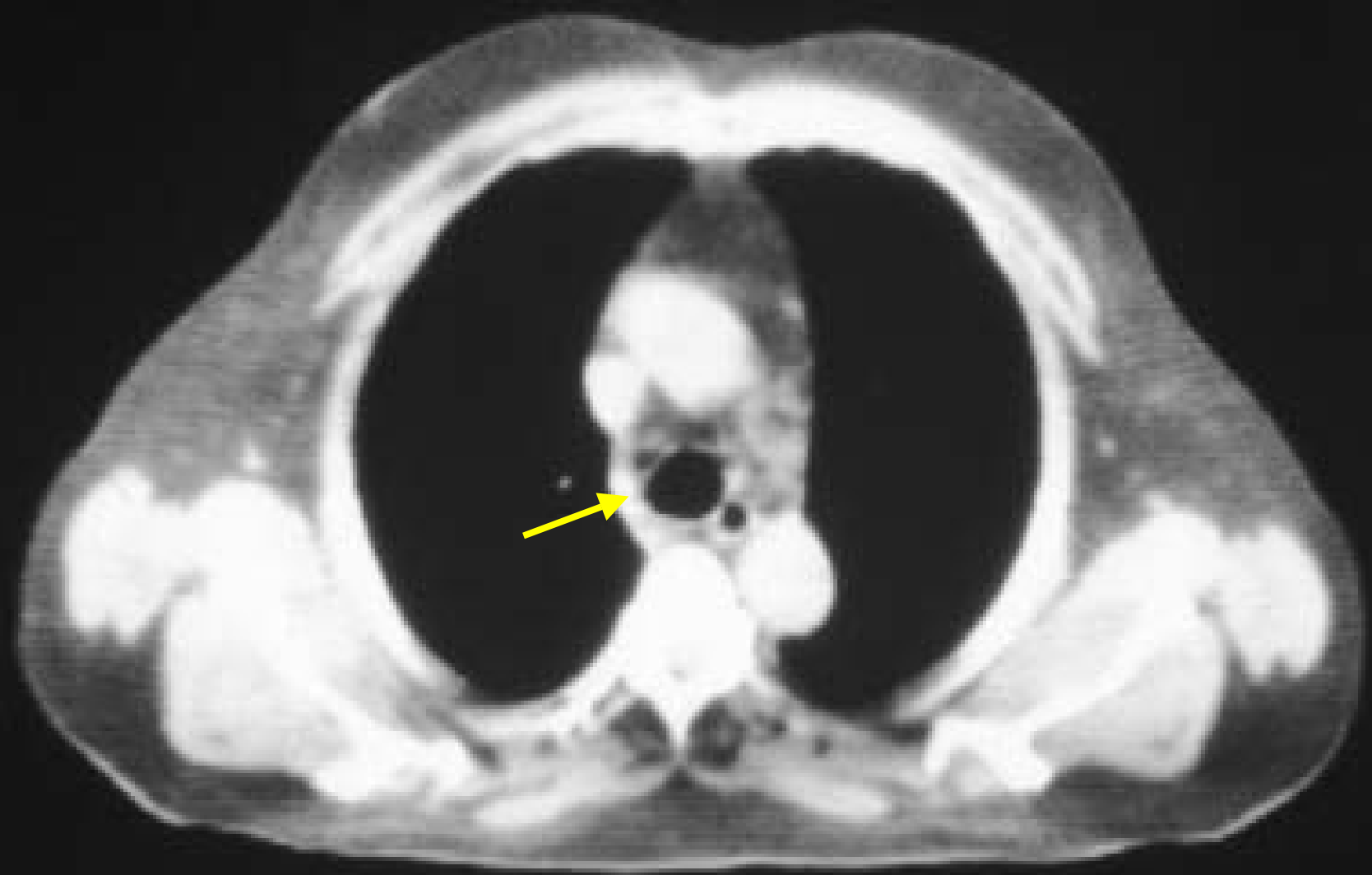

SN 1103.7

Im:13 +C

MAY 10, 2000

512

DFOV 32.0cm

STND



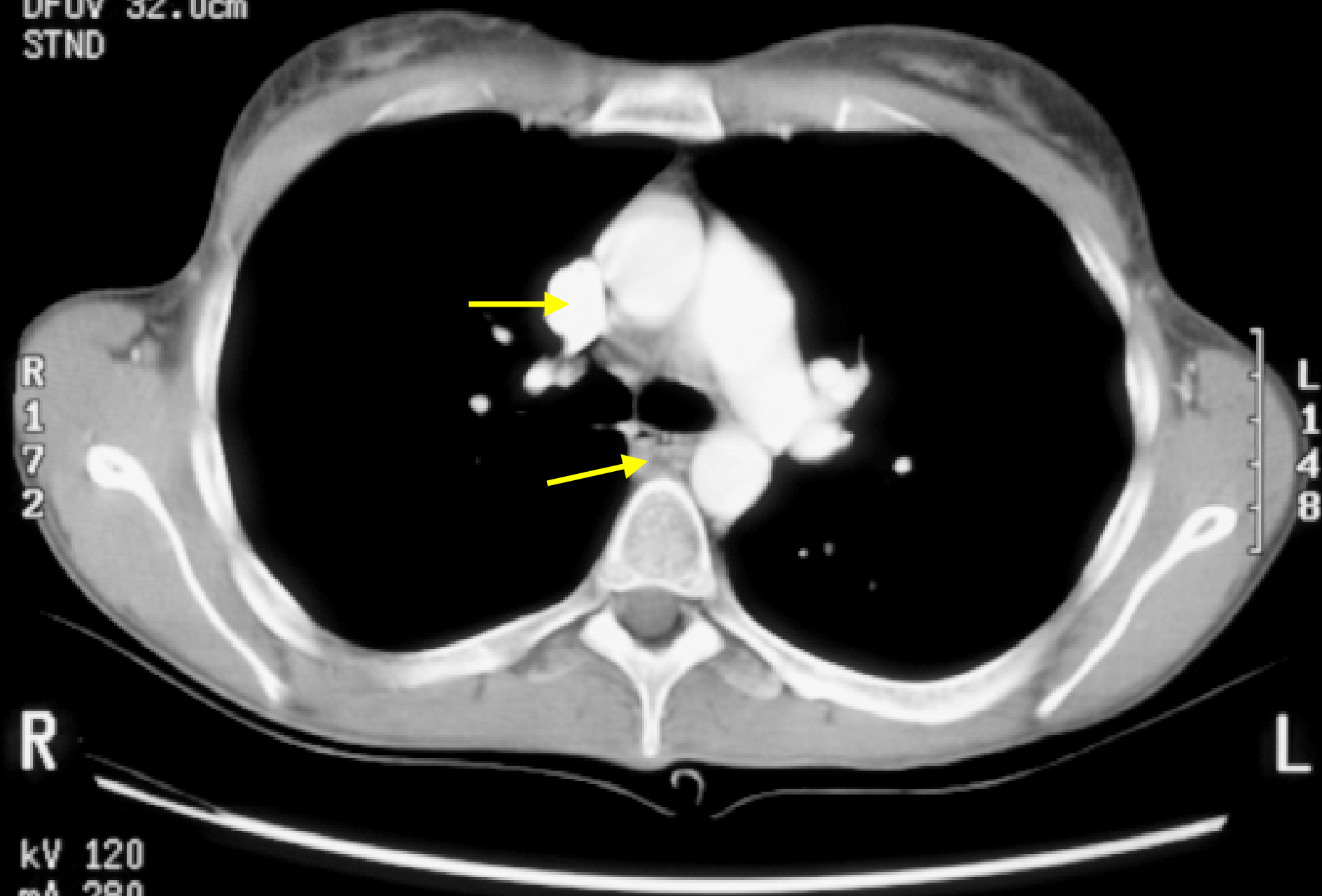

R
1
7
2

L
1
4
8

R

L

kV 120

mA 280

SN I110.7

Im:14 +C

MAY 10, 2000

512

DFOV 32.0cm

STND

R
1
7
2

L
1
4
8

R

L

kV 120

mA 280



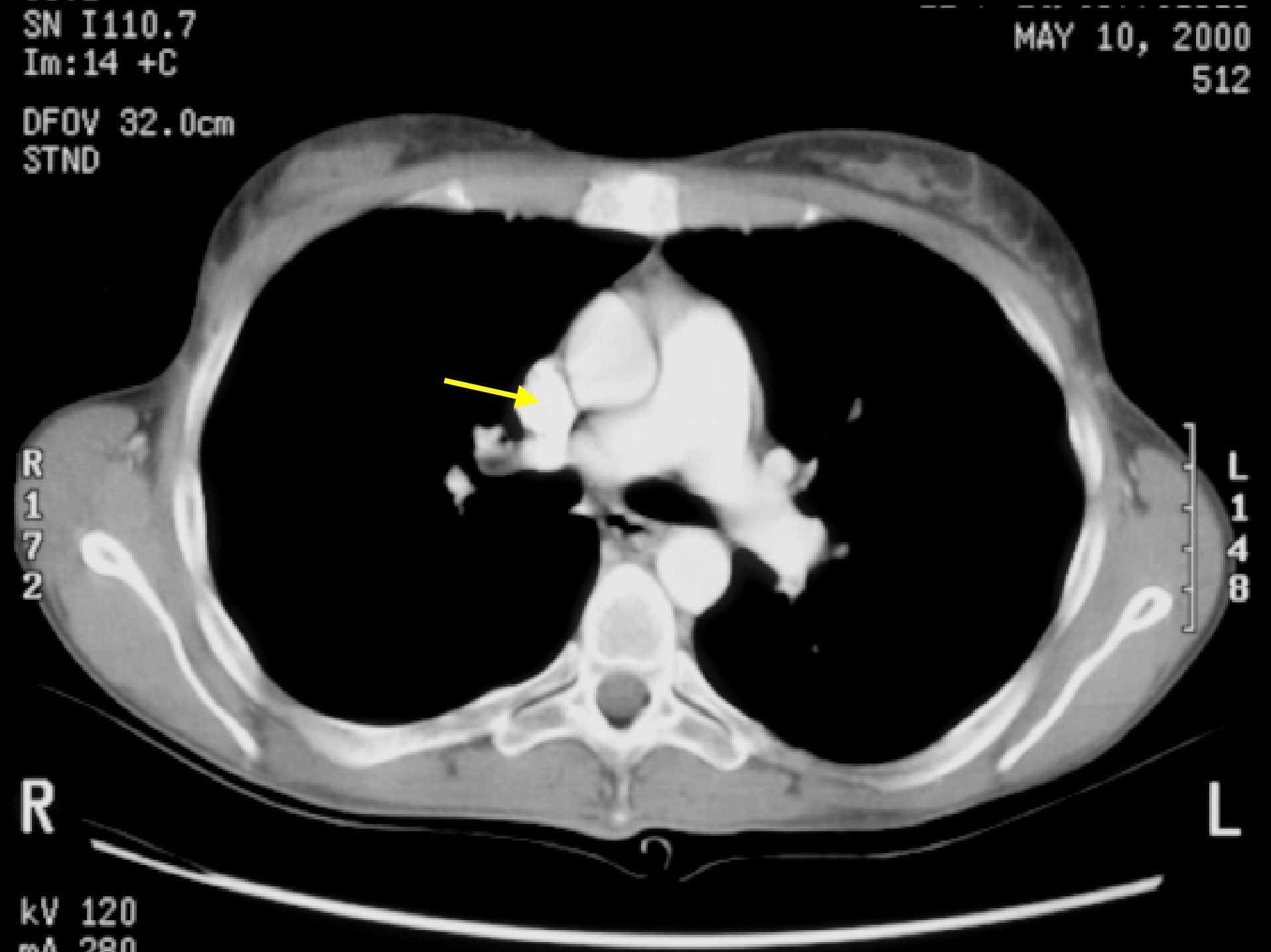

SN I131.7

Im:17 +C

MAY 10, 2000

512

DFOV 32.0cm

STND

R
1
7
2

L
1
4
8

R

L

kV 120

mA 200



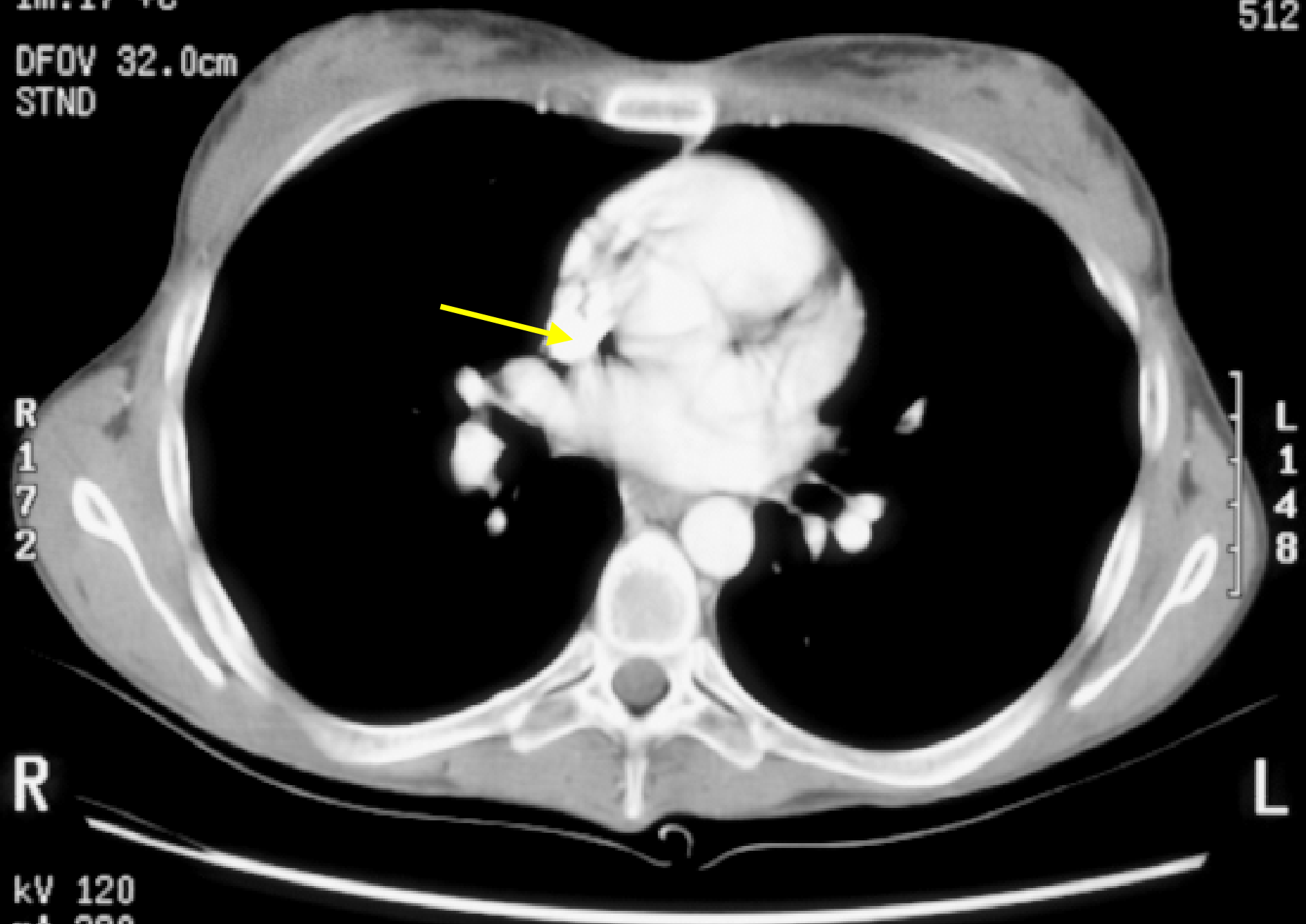

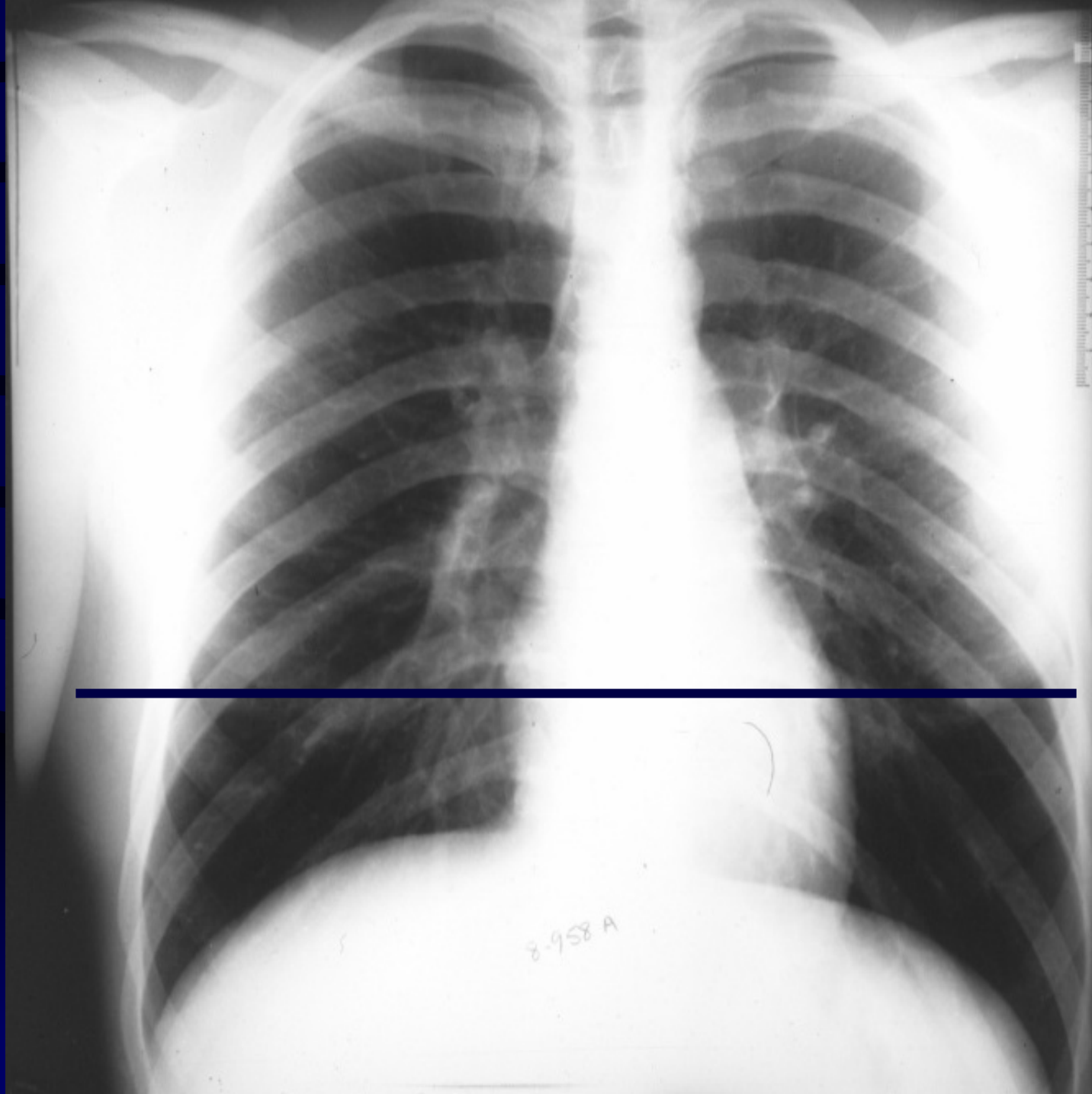

2015

9

220108

032



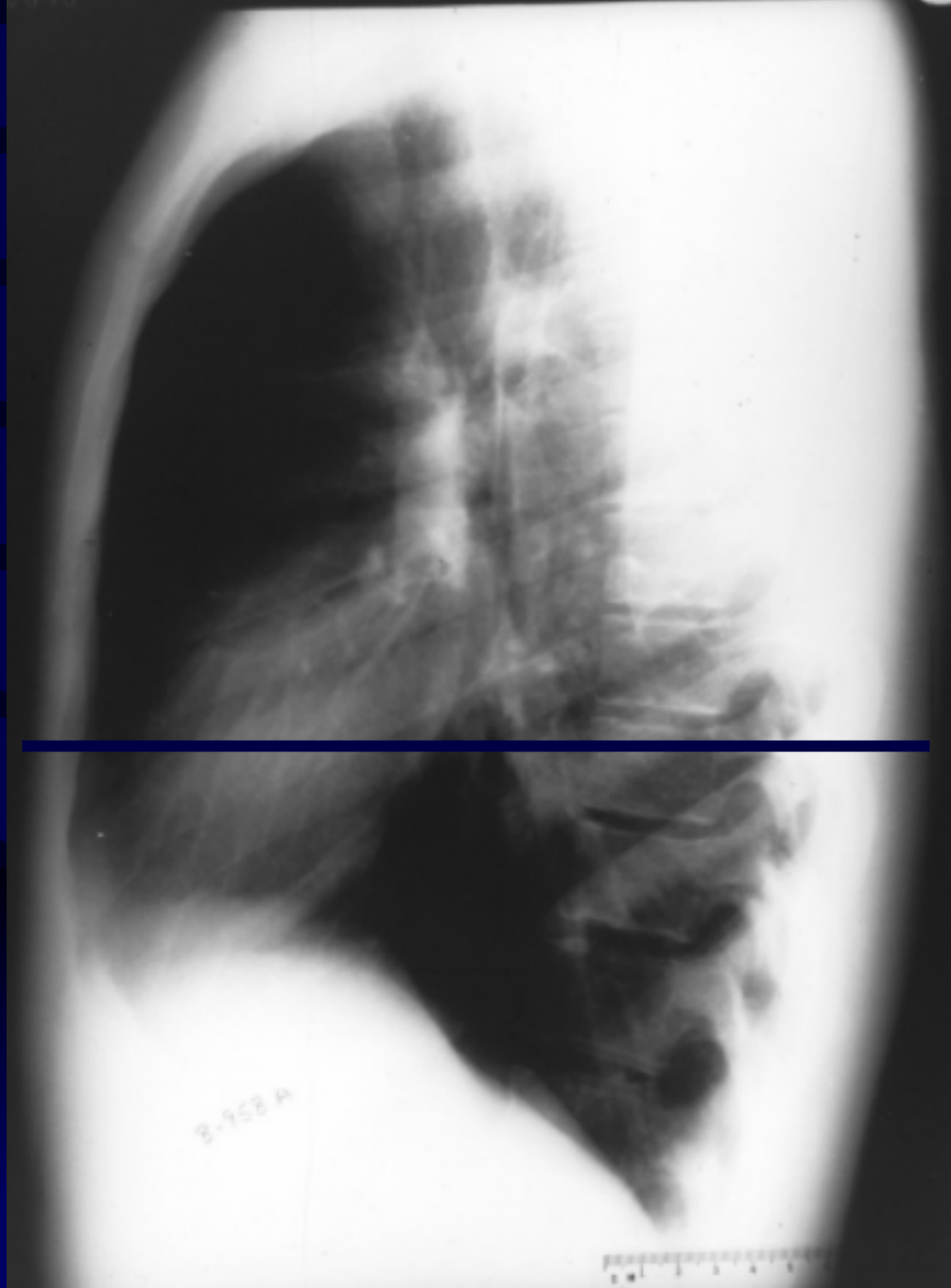

Right Atrium

- Entire right heart border
- IVC enters inferior aspect
- SVC enters superior aspect

SN 1159.7

Im:21 +C

DFOV 32.0cm

STND

MAY 10, 2000

512

R
1
7
2

L
1
4
8

R

L

kV 120

mA 280



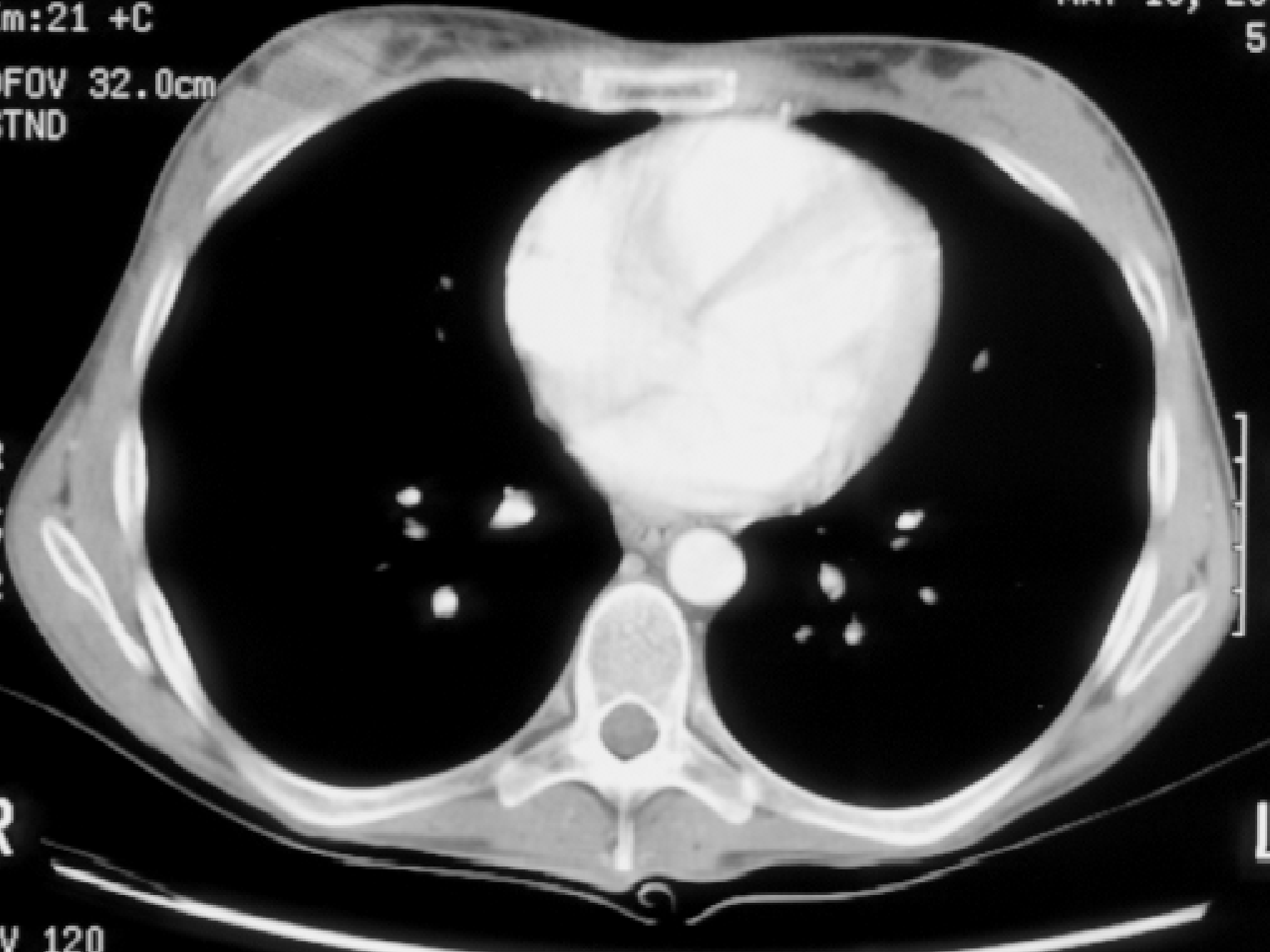

SN 1159.7

Im:21 +C

DFOV 32.0cm

STND

MAY 10, 2000

512

R
1
7
2

L
1
4
8

R

L

kV 120

mA 280



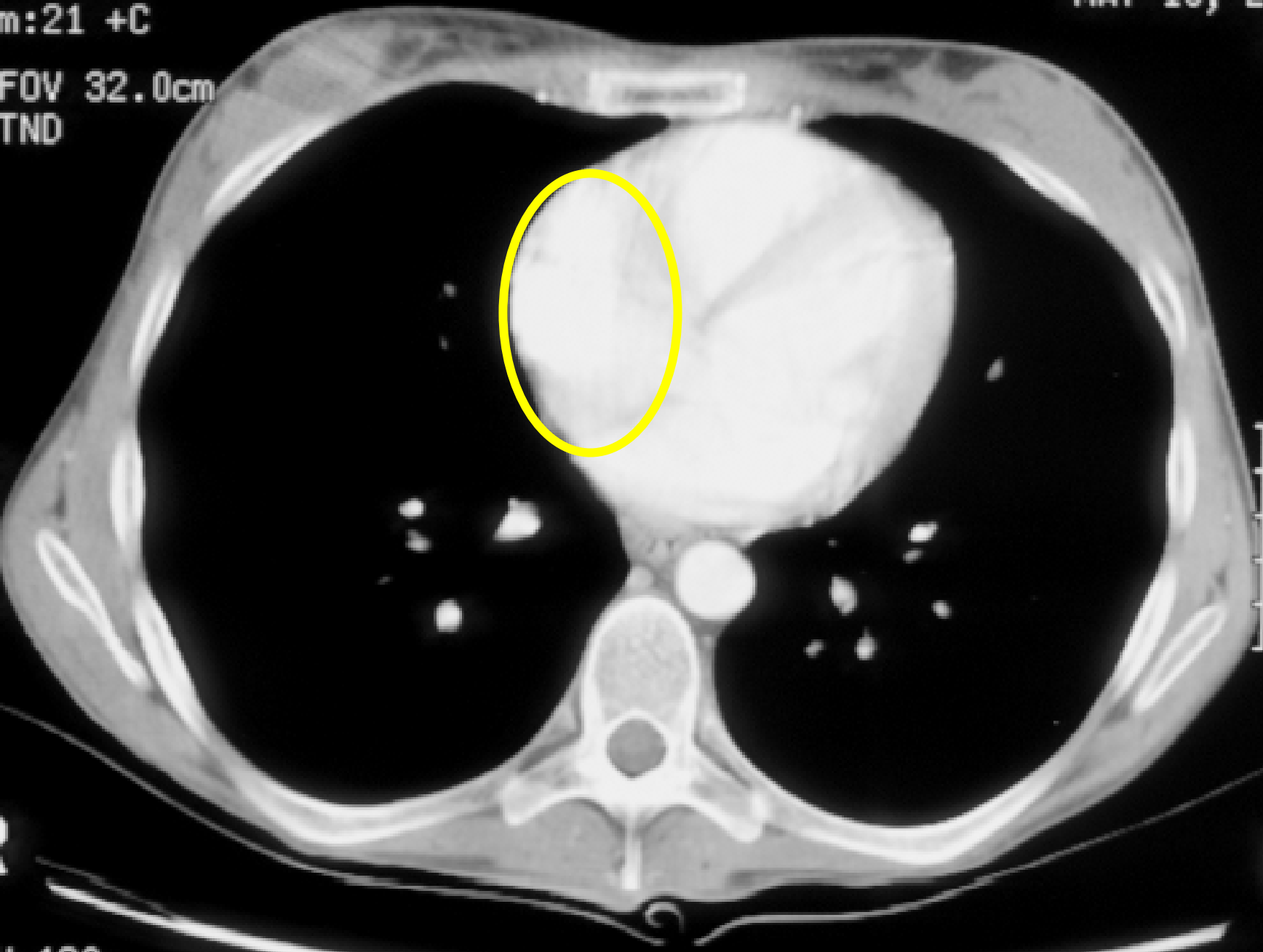

SN I159.7

Im:21 +C

DFOV 32.0cm

STND

MAY 10, 2000

512

R
1
7
2

L
1
4
8

R

L

LV 120



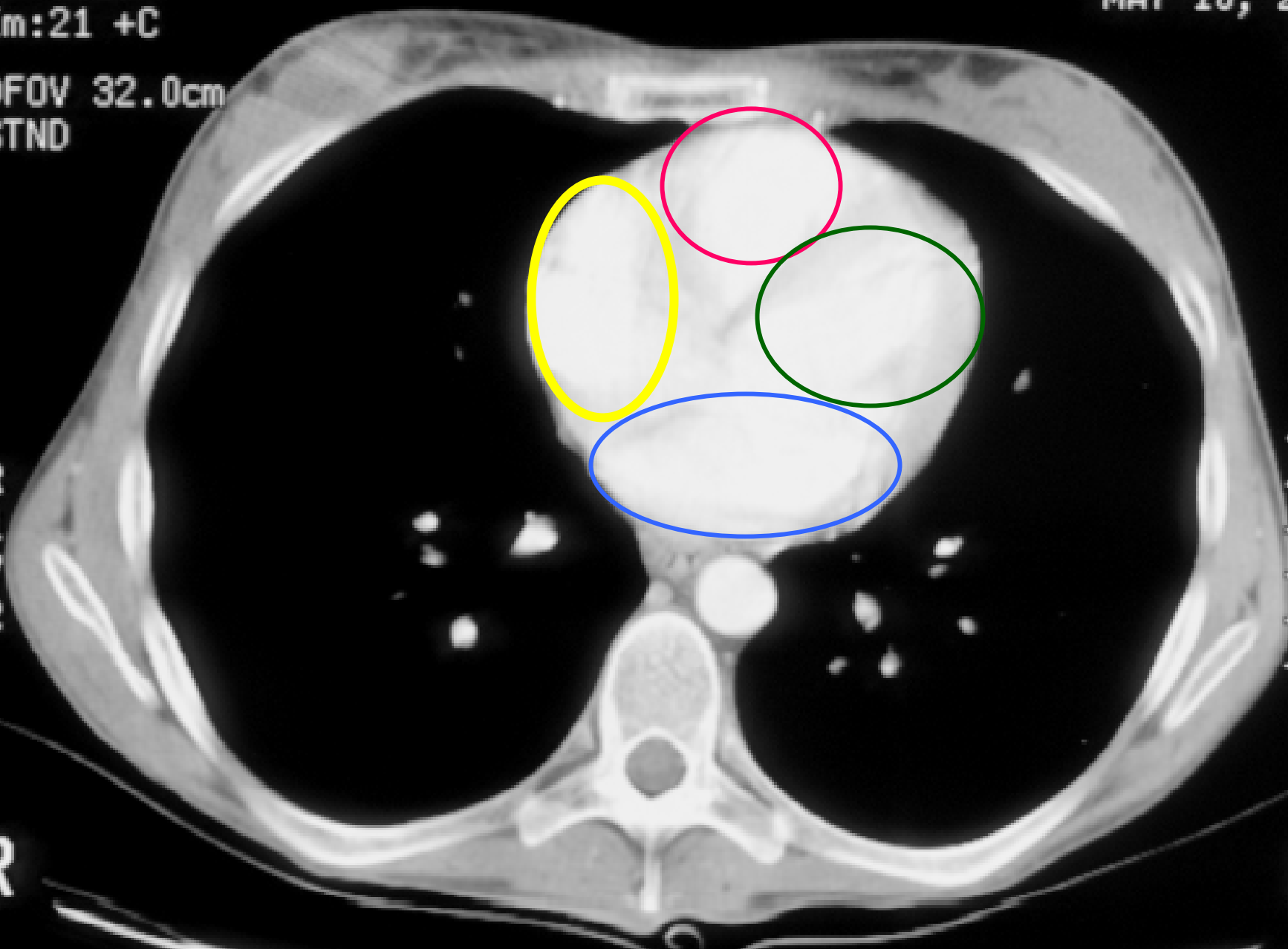

SN 1159.7

Im:21 +C

DFOV 32.0cm

STND

MAY 10, 2000

512

R
1
7
2

L
1
4
8

R

L

kV 120

mA 280



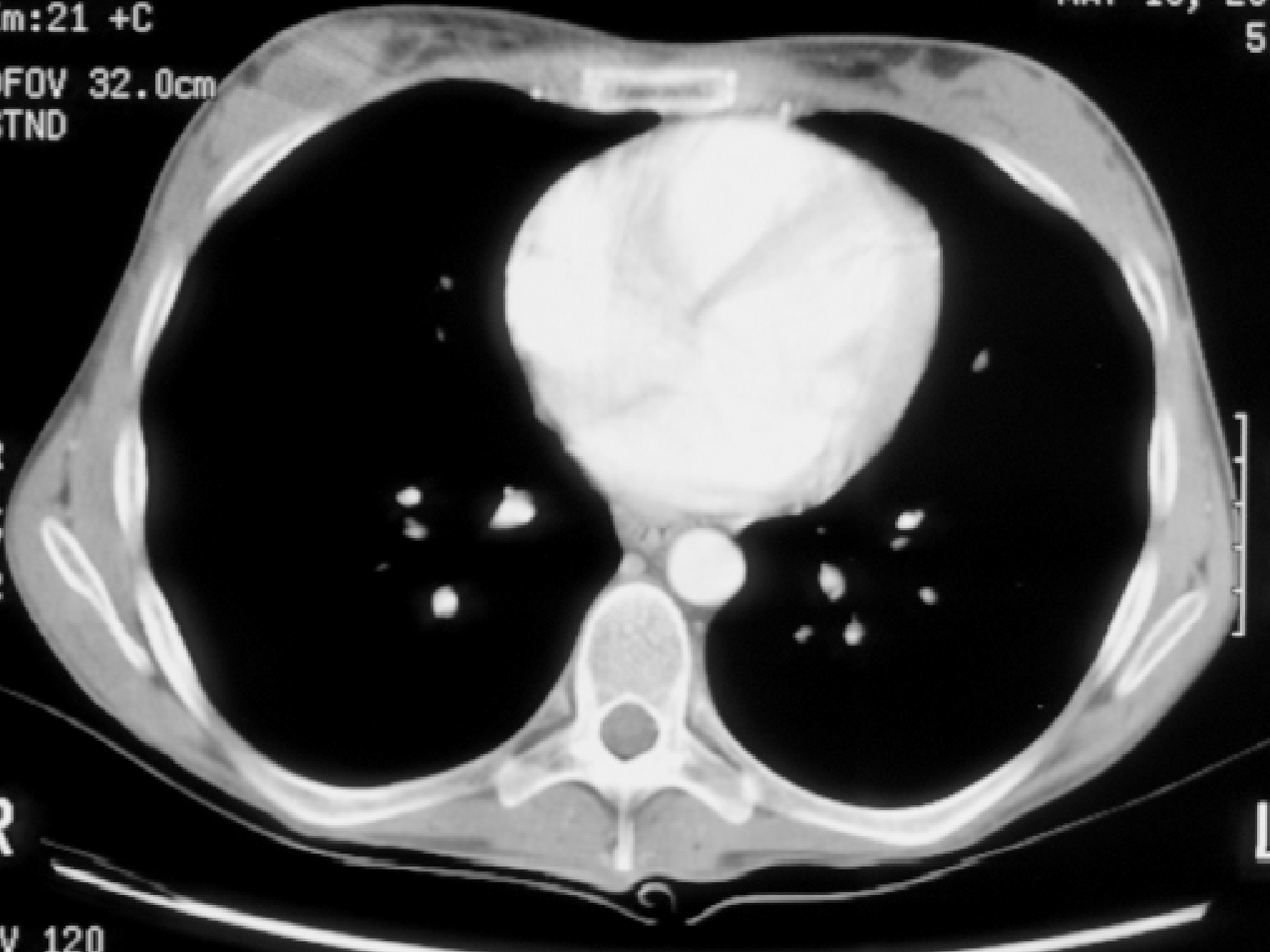

Stu: 00362
Ser: 003/08
Ima: 004/014

A138

R
151

L
161

2+

P182



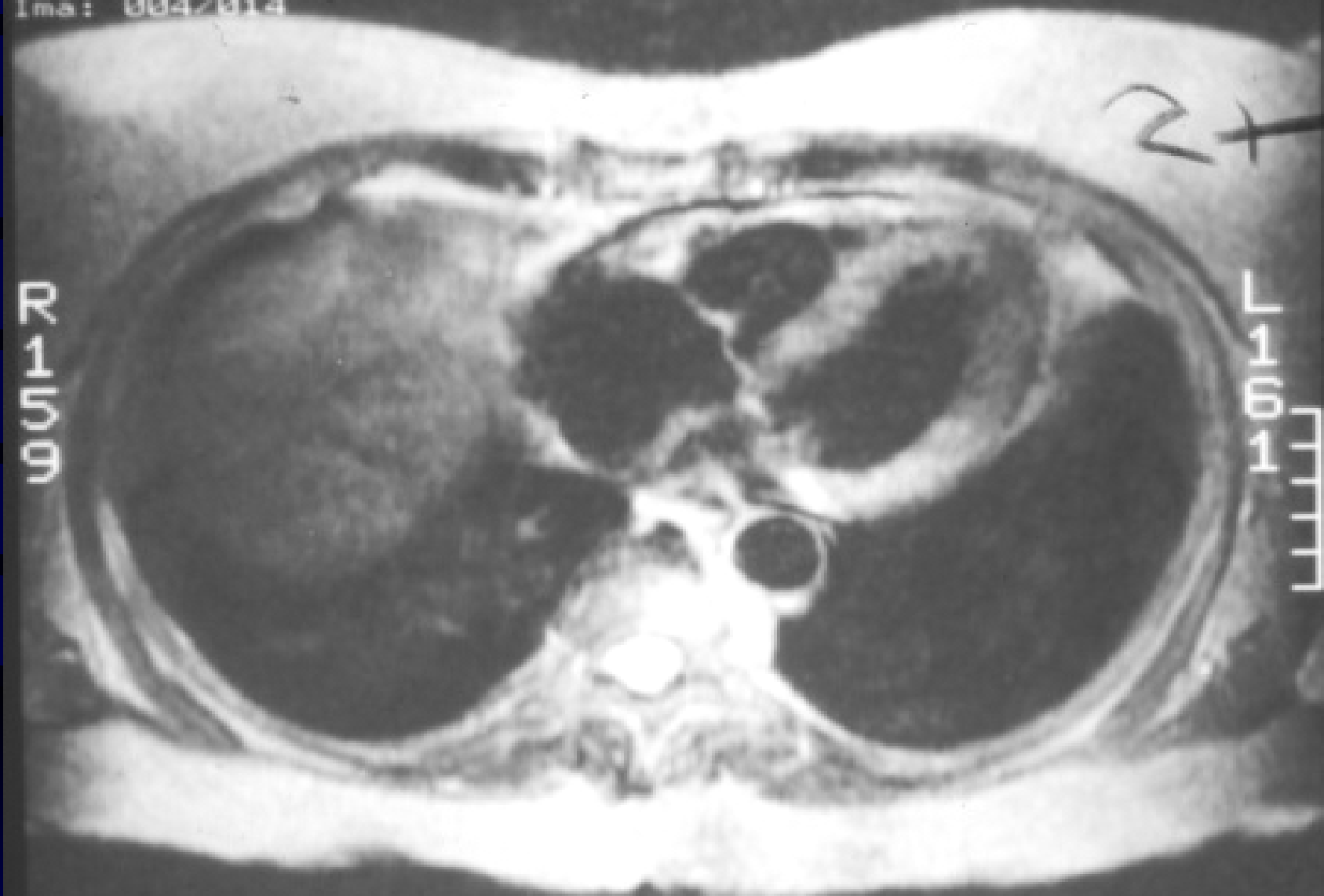

Valves

- Visible on MRI
 - no signal from moving blood
 - motion frozen

Stu: 00362
Ser: 003/08
Ima: 004/014

A138

R
151

L
161

2+



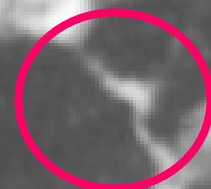

P182

Right Ventricle

- Most anterior chamber
- Not bordered by lung in any direction
- Pulmonary trunk emerges from top and remains anterior

SN 1159.7

Im:21 +C

DFOV 32.0cm

STND

MAY 10, 2000

512

R
1
7
2

L
1
4
8

R

L

kV 120

mA 280



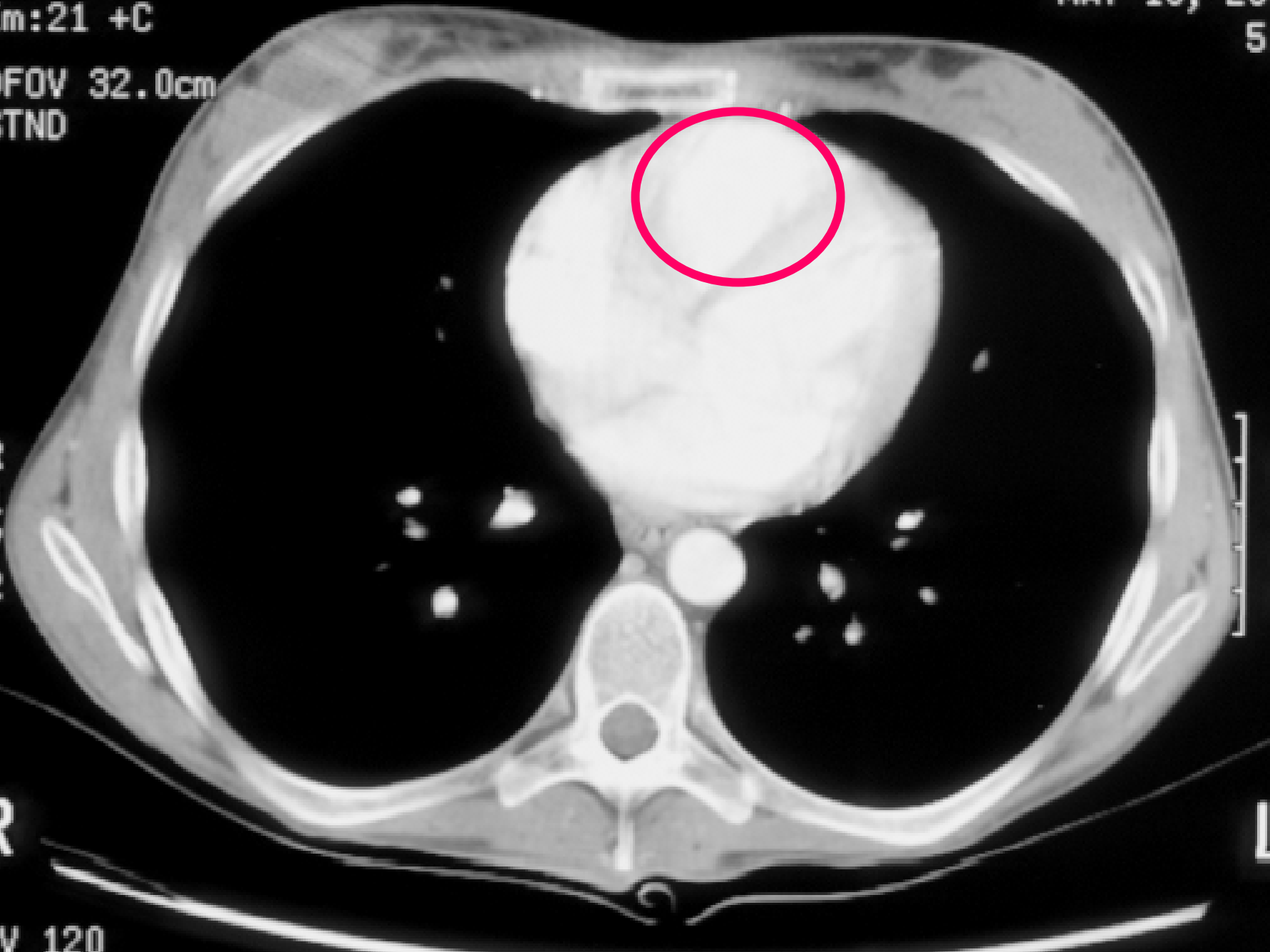

SN I145.7

Im:19 +C

MAY 10, 2000

512

DFOV 32.0cm

STND

R
1
7
2

L
1
4
8

R

L

kV 120

mA 200



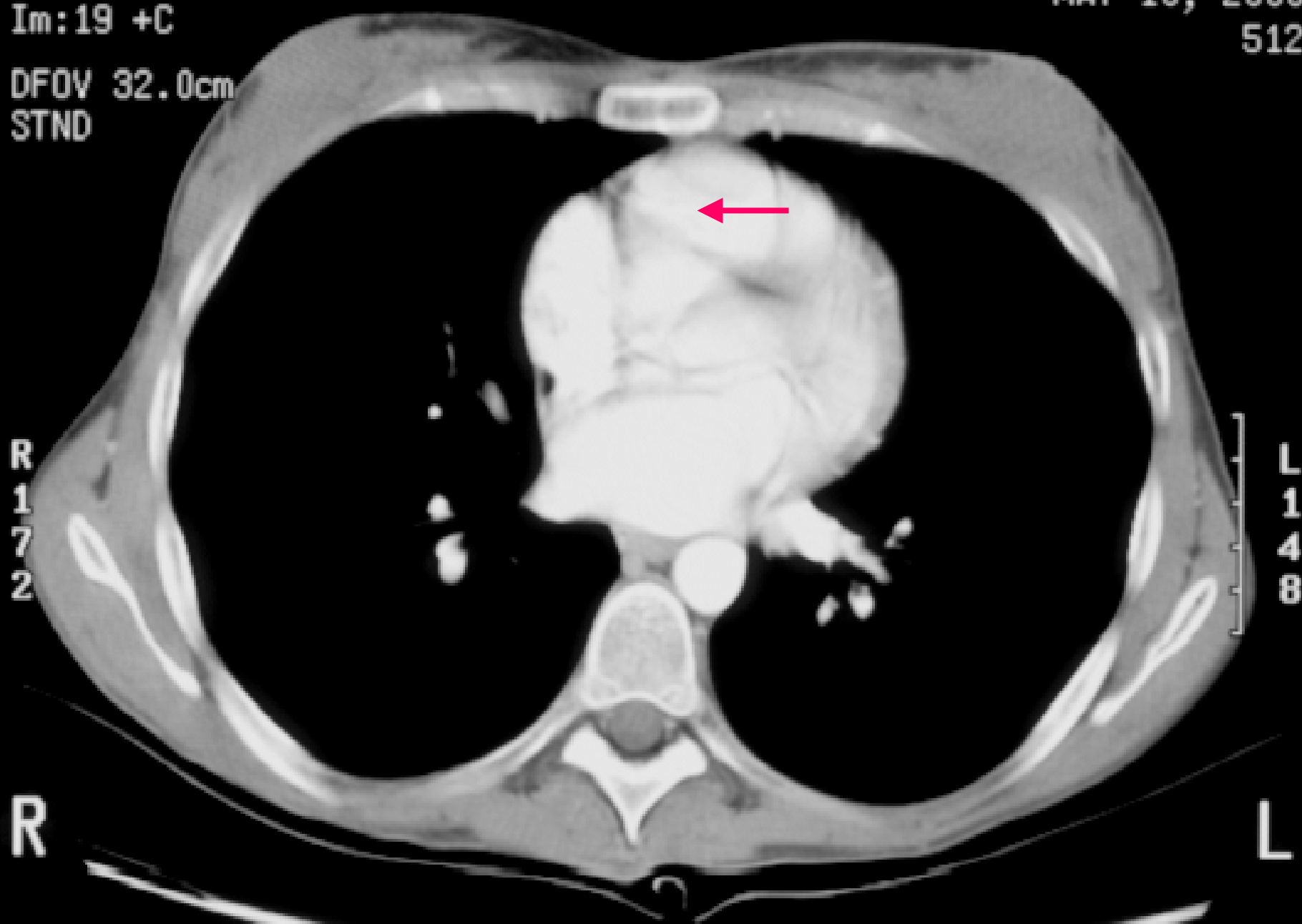

SN 1124.7

Im:16 +C

MAY 10, 2000

512

DFOV 32.0cm

STND



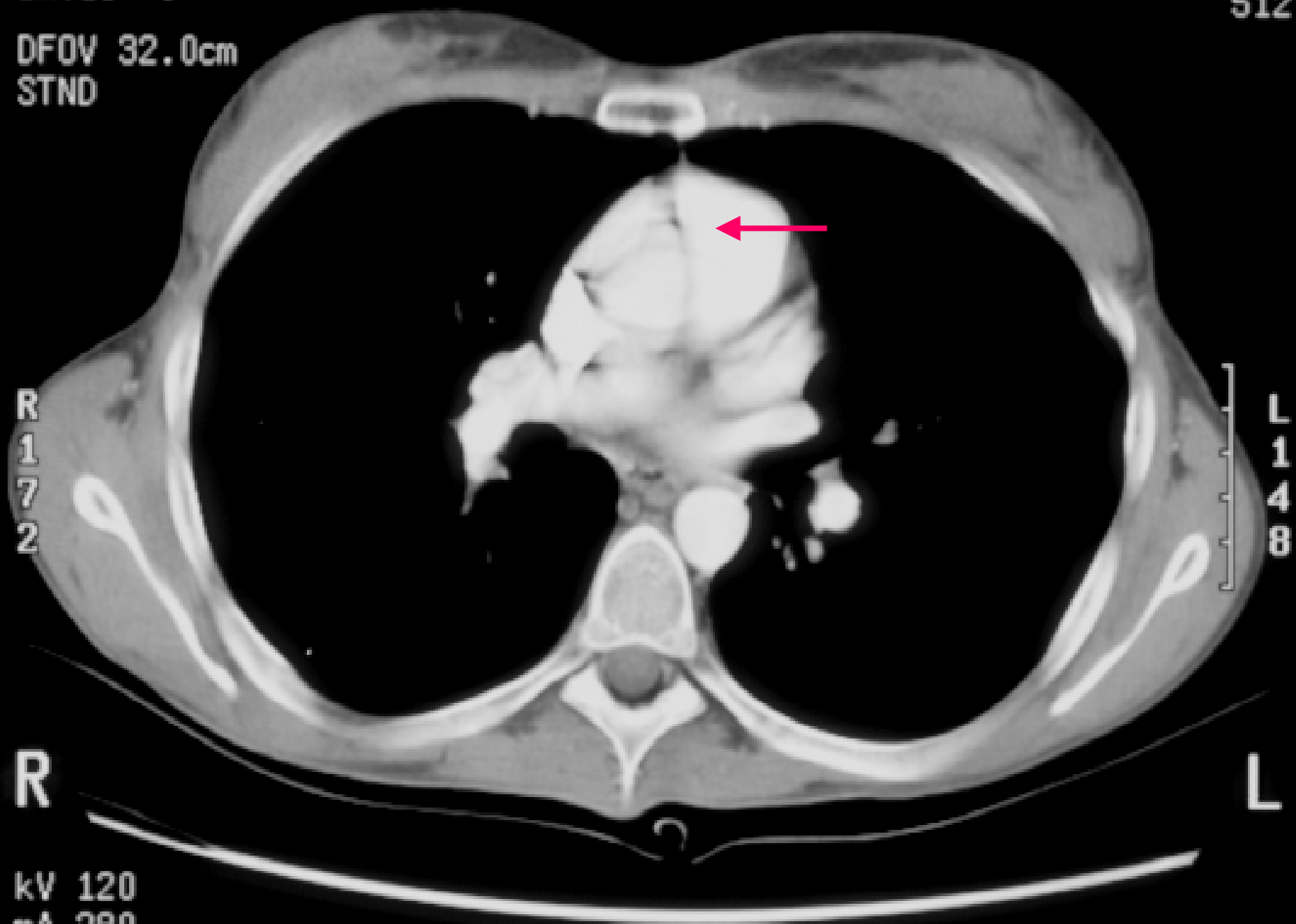

R
1
7
2

L
1
4
8

R

L

kV 120

mA 280

SN I110.7

Im:14 +C

MAY 10, 2000

512

DFOV 32.0cm

STND

R
1
7
2

L
1
4
8

R

L

kV 120

mA 280

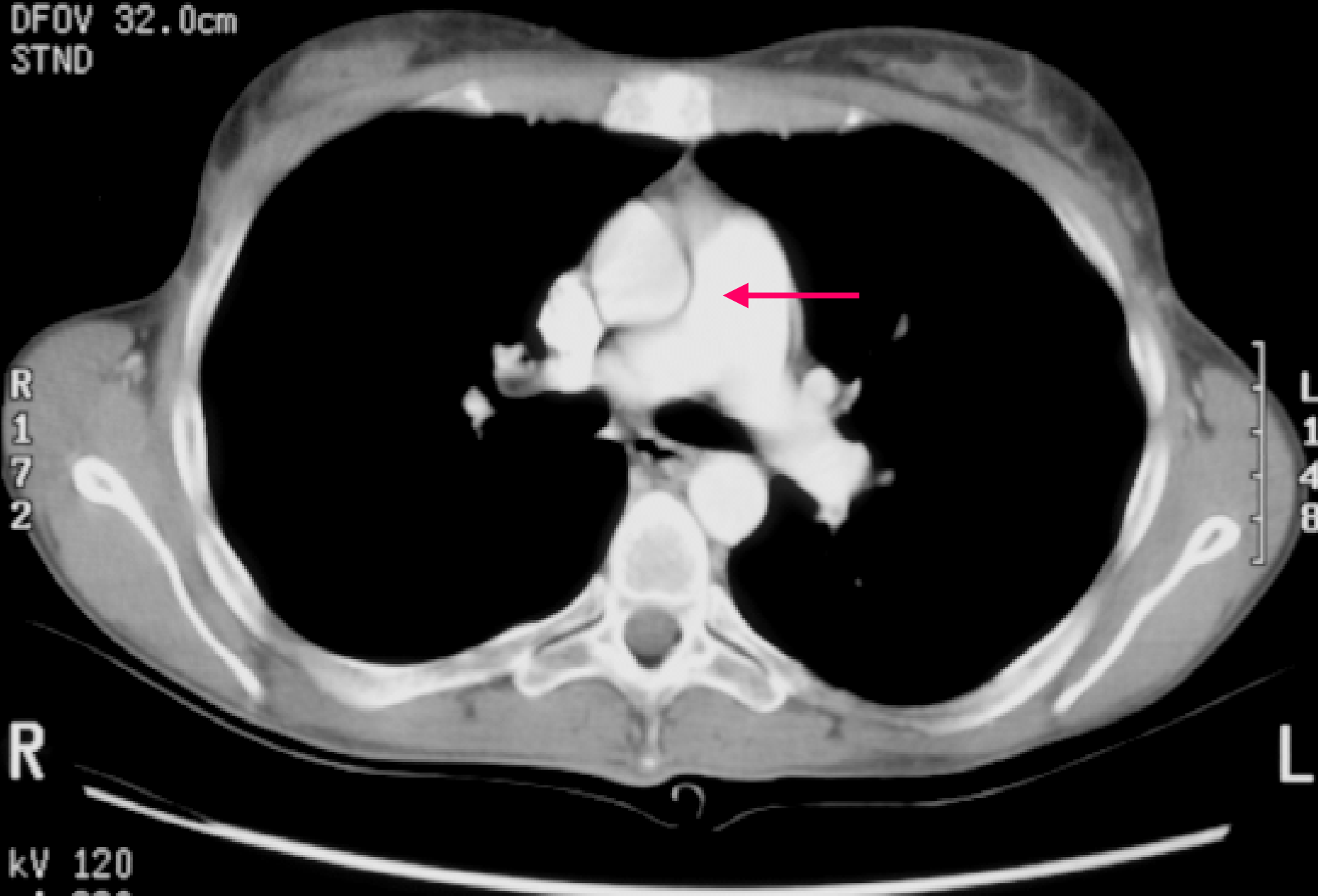

Pulmonary Arteries

- Main
 - origin ANTERIOR from RV
 - passes under aortic arch
- Left
 - passes OVER left main bronchus
 - highest branch of system
- Right
 - straight lateral from origin











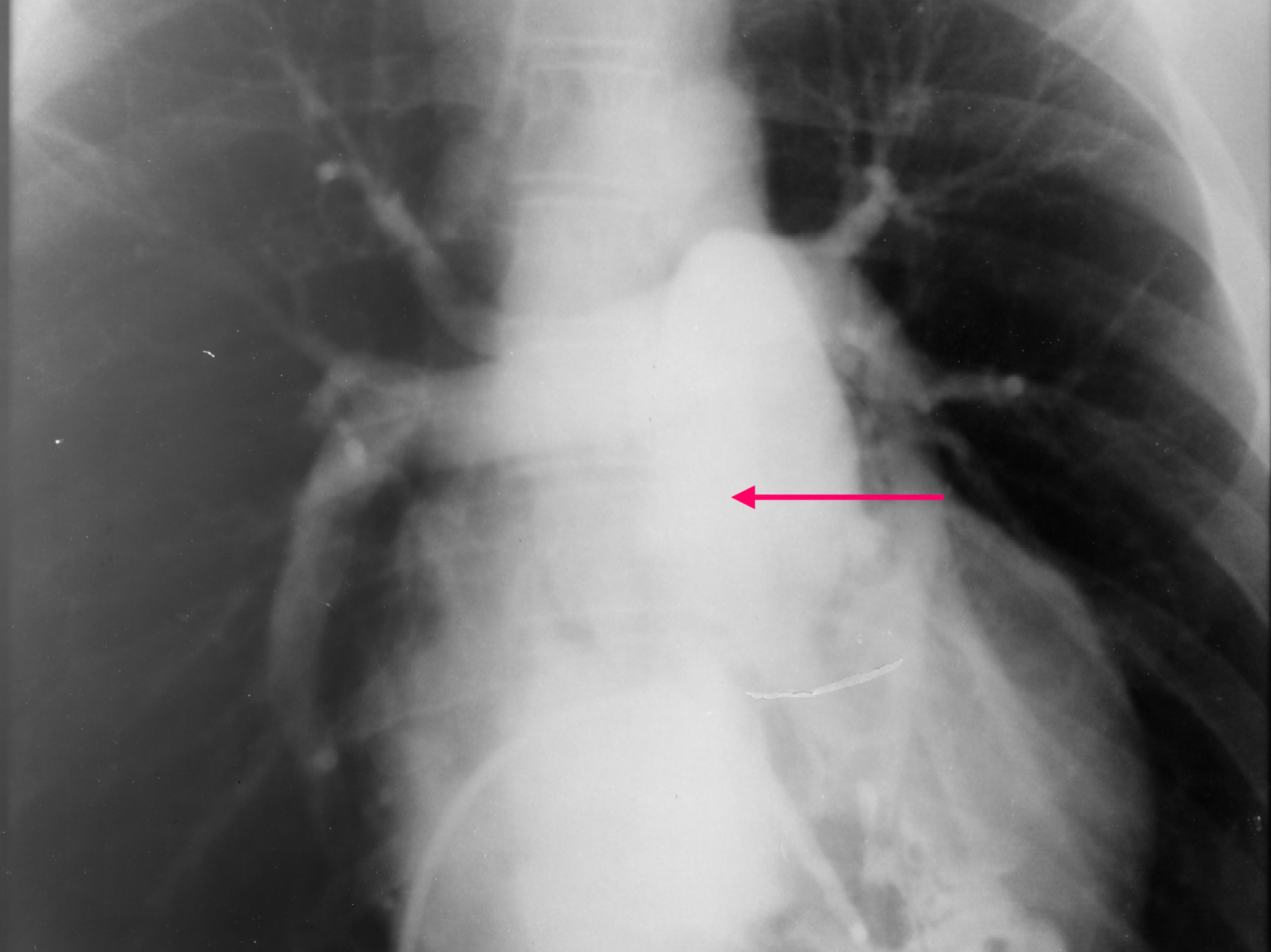

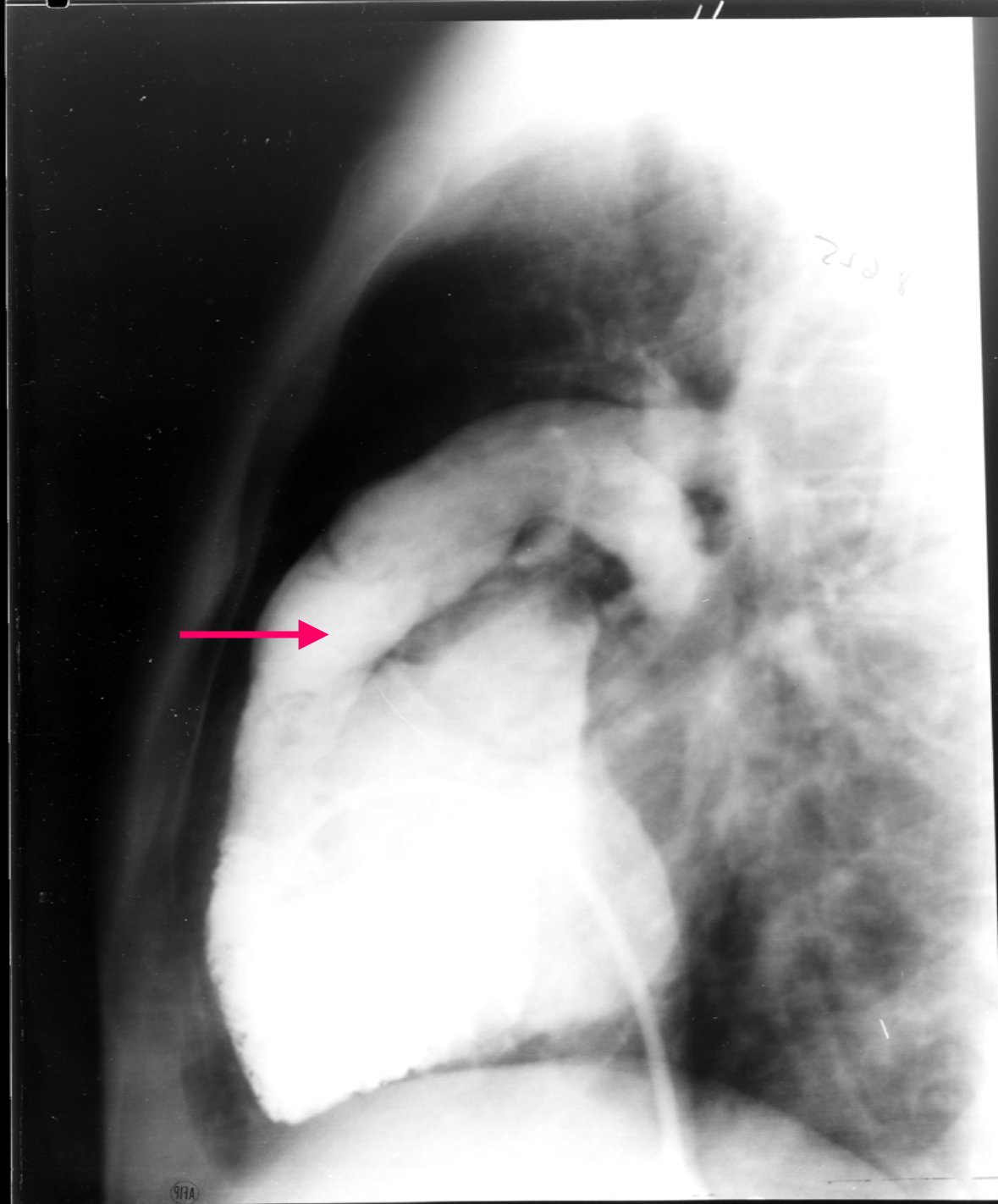

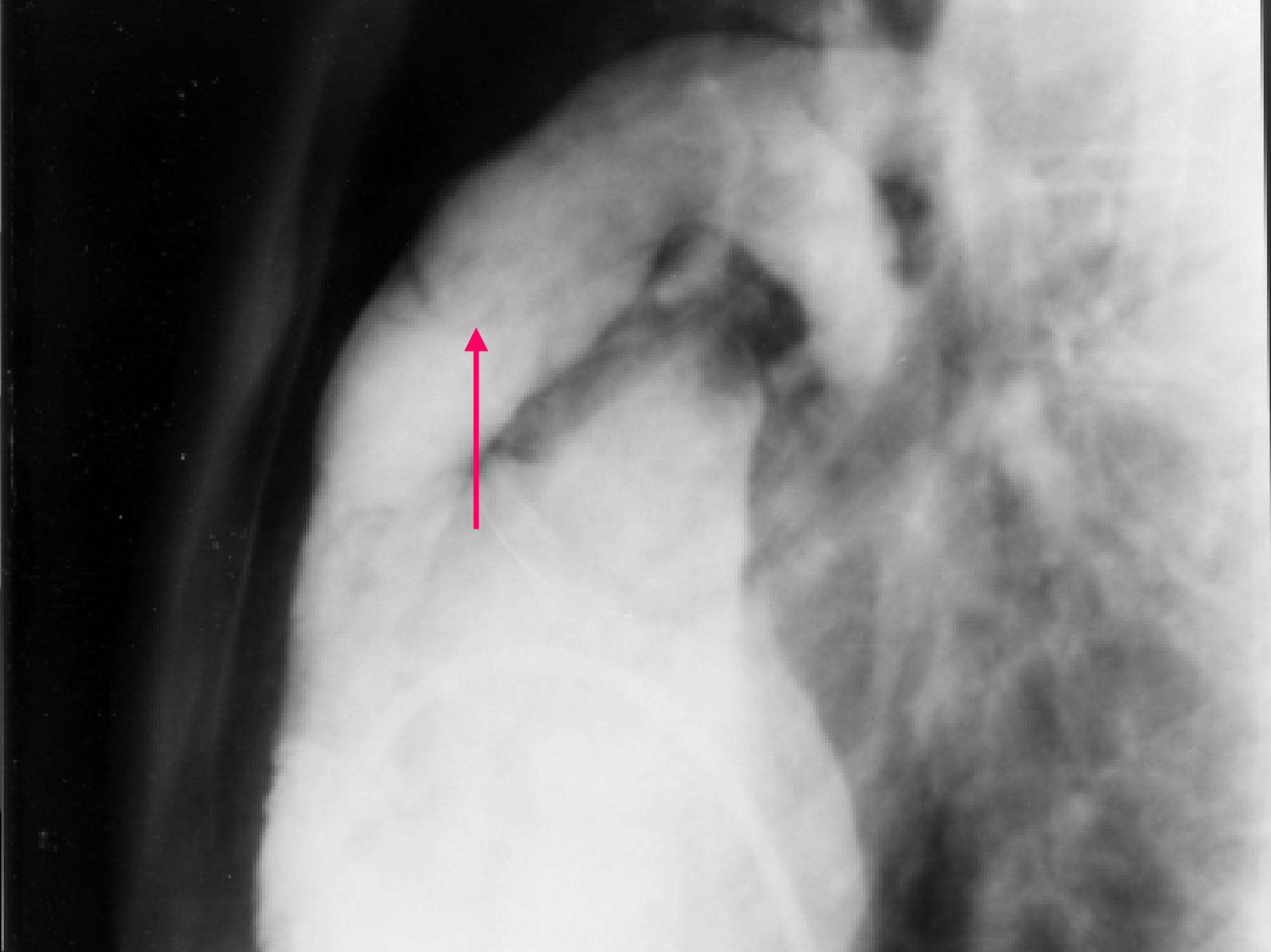

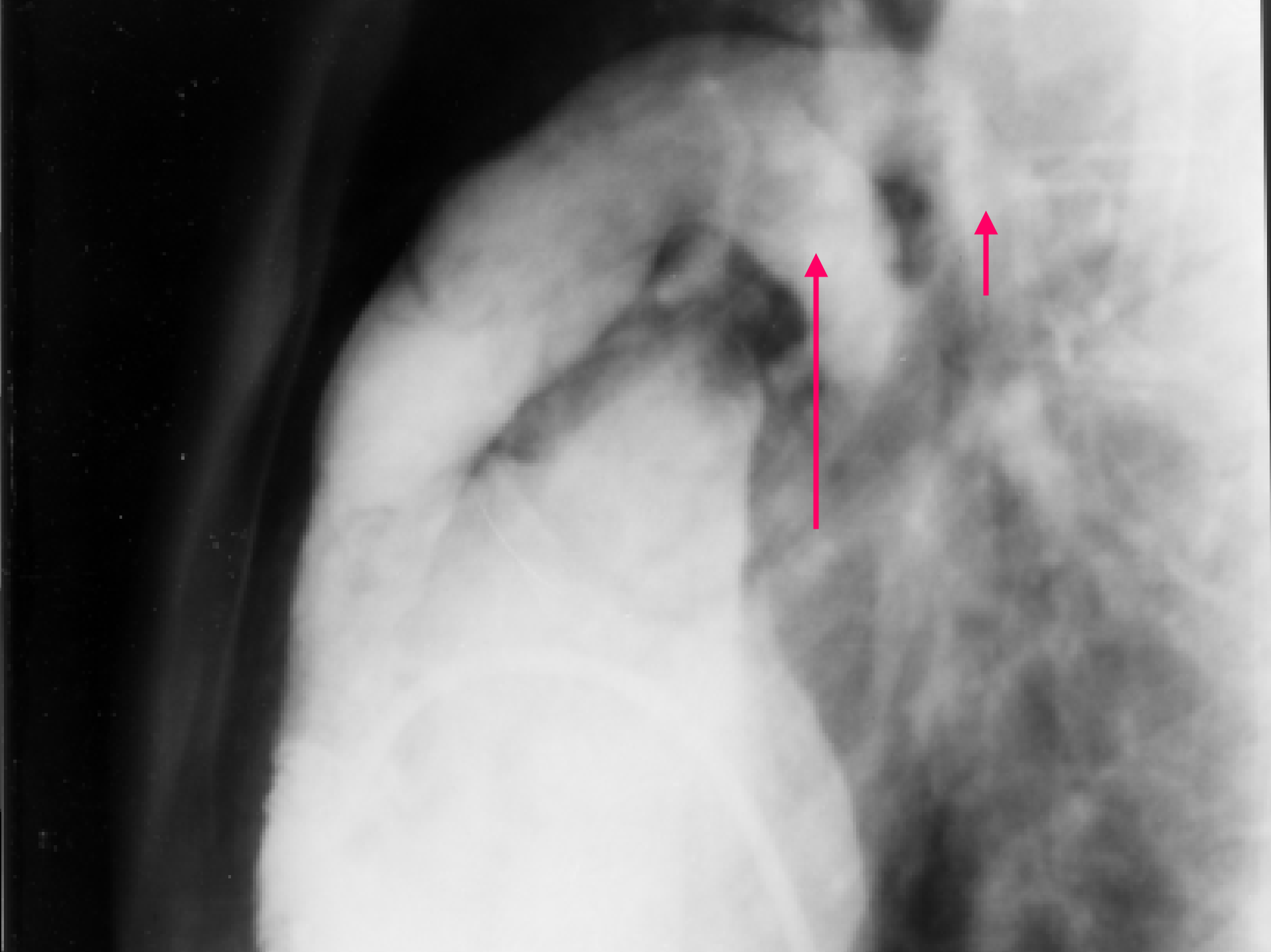

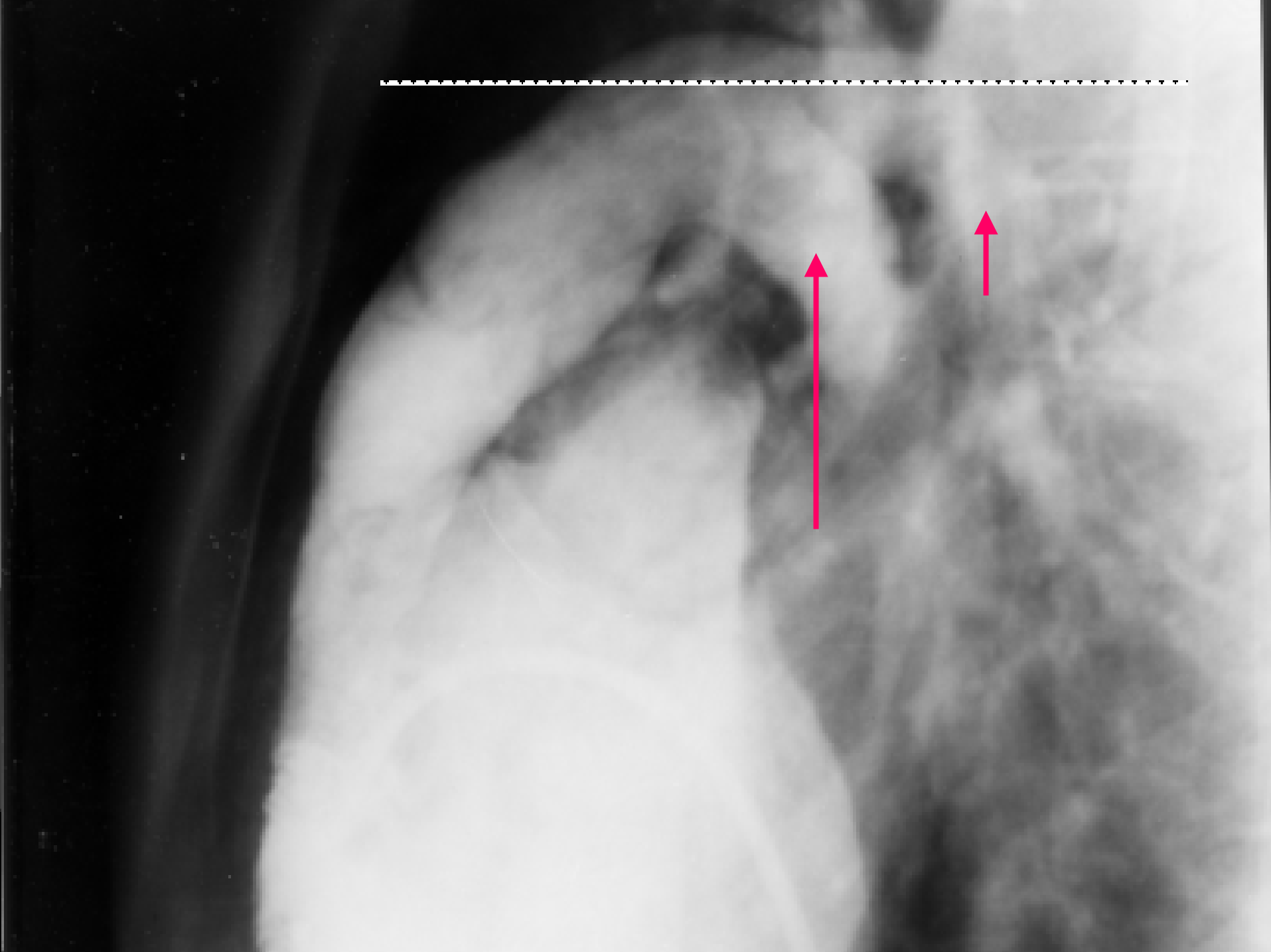

SN 1103.7

Im:13 +C

MAY 10, 2000

512

DFOV 32.0cm

STND





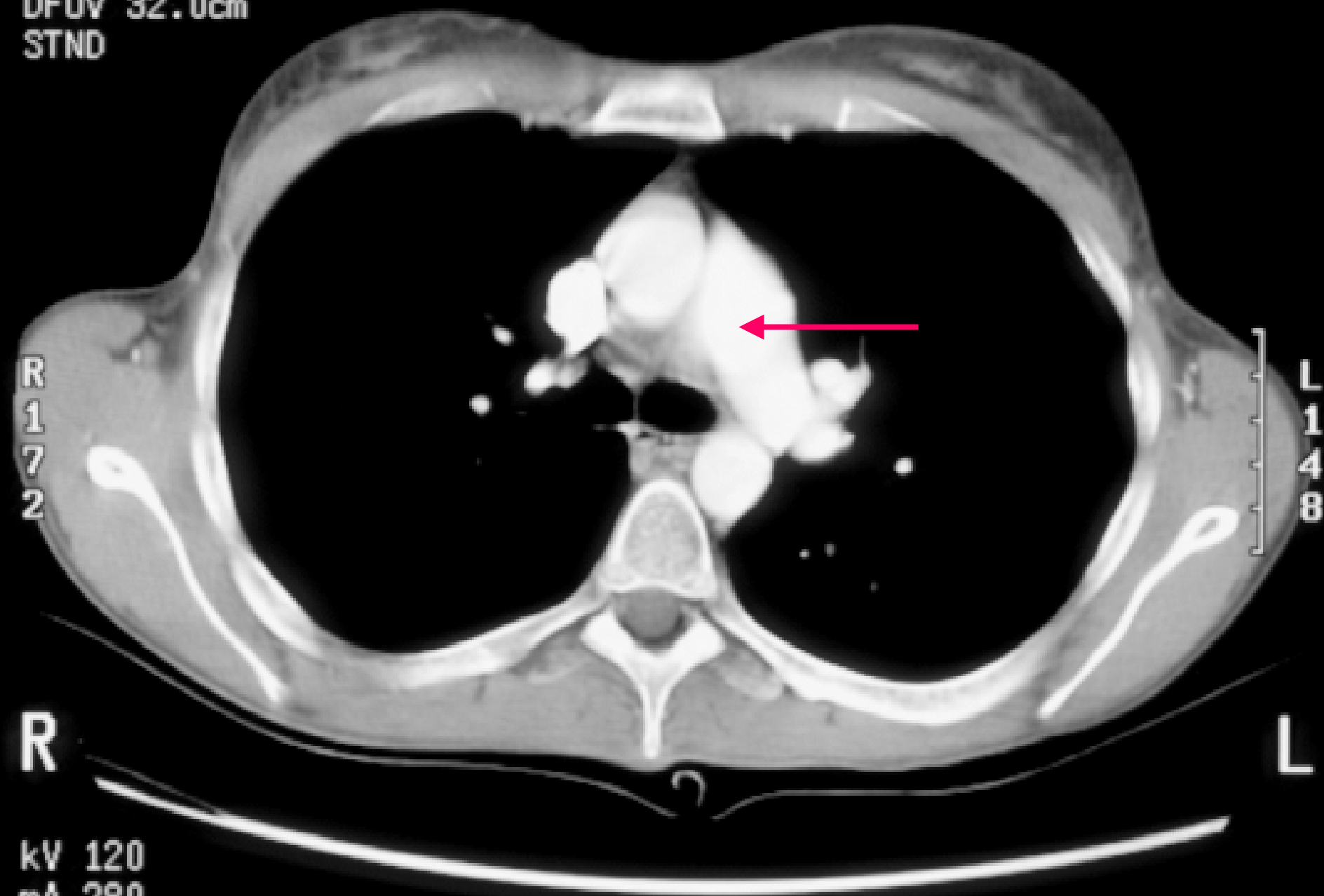

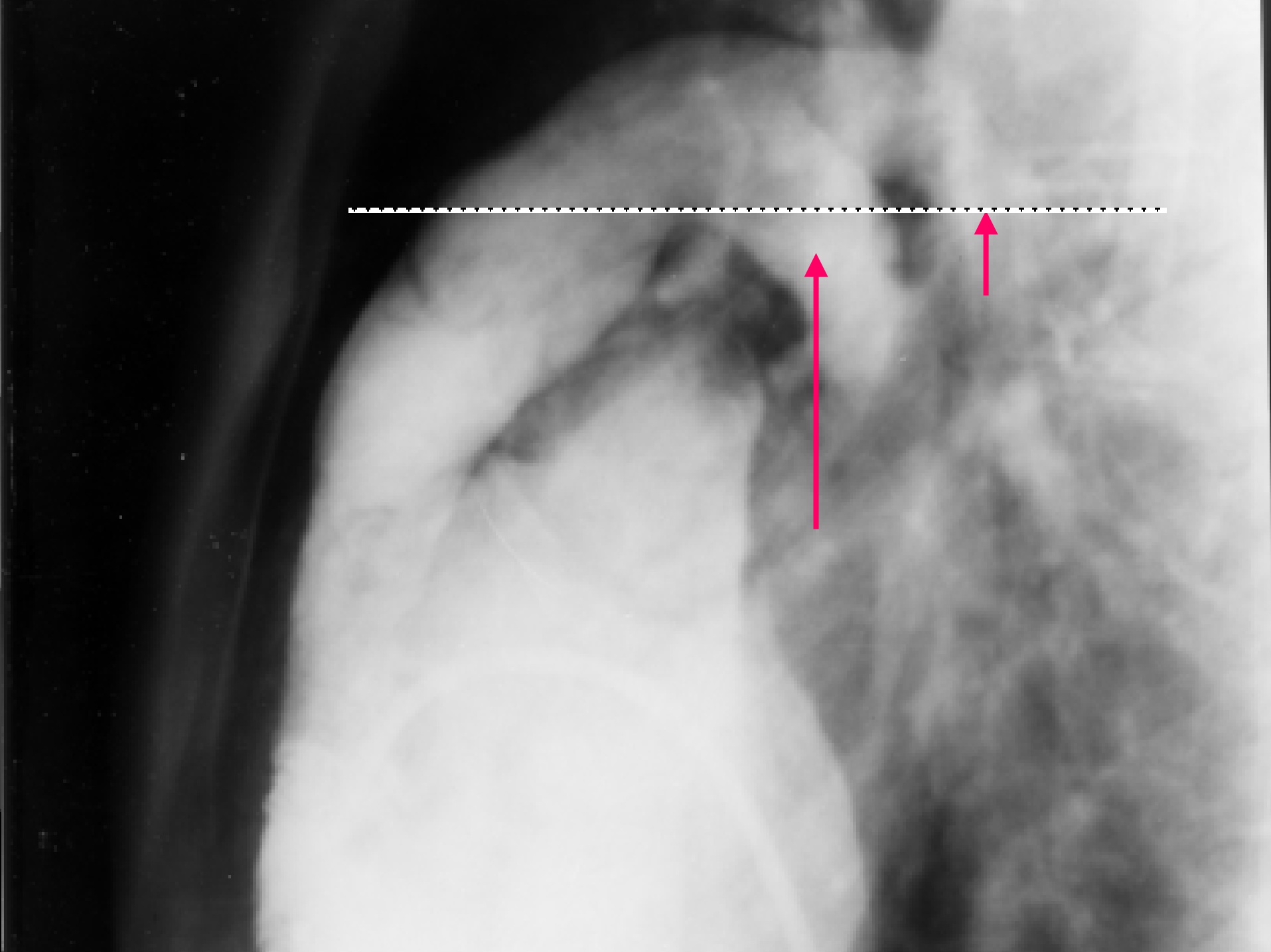

SN I117.7

Im:15 +C

MAY 10, 2000

512

DFOV 32.0cm

STND

R
1
7
2

L
1
4
8

R

L

kV 120

mA 280



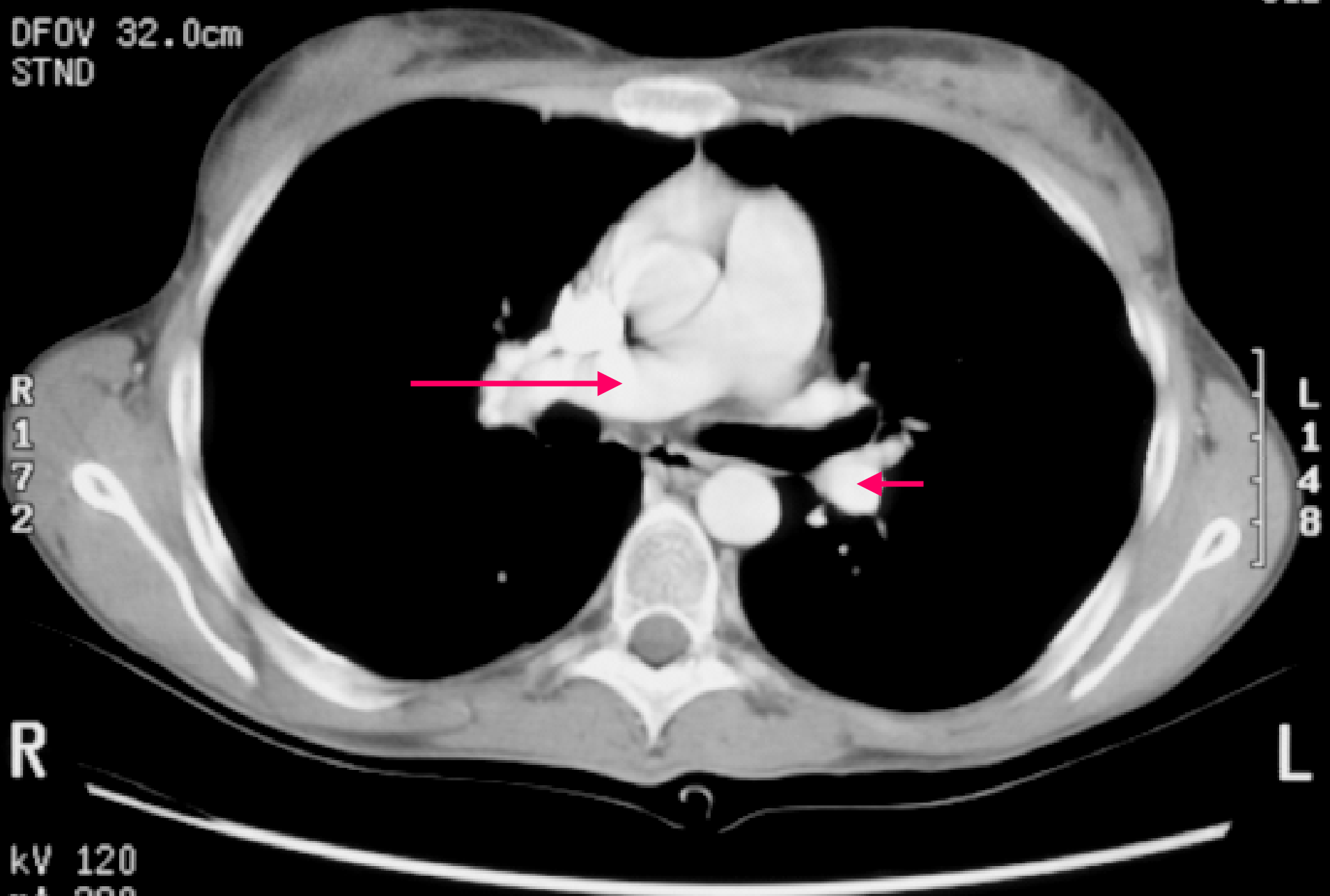

SN 1110.7

Im:14 +C

MAY 10, 2000

512

DFOV 32.0cm

LUNG

R
1
7
2

L
1
4
8

R

L

kV 120

mA 280





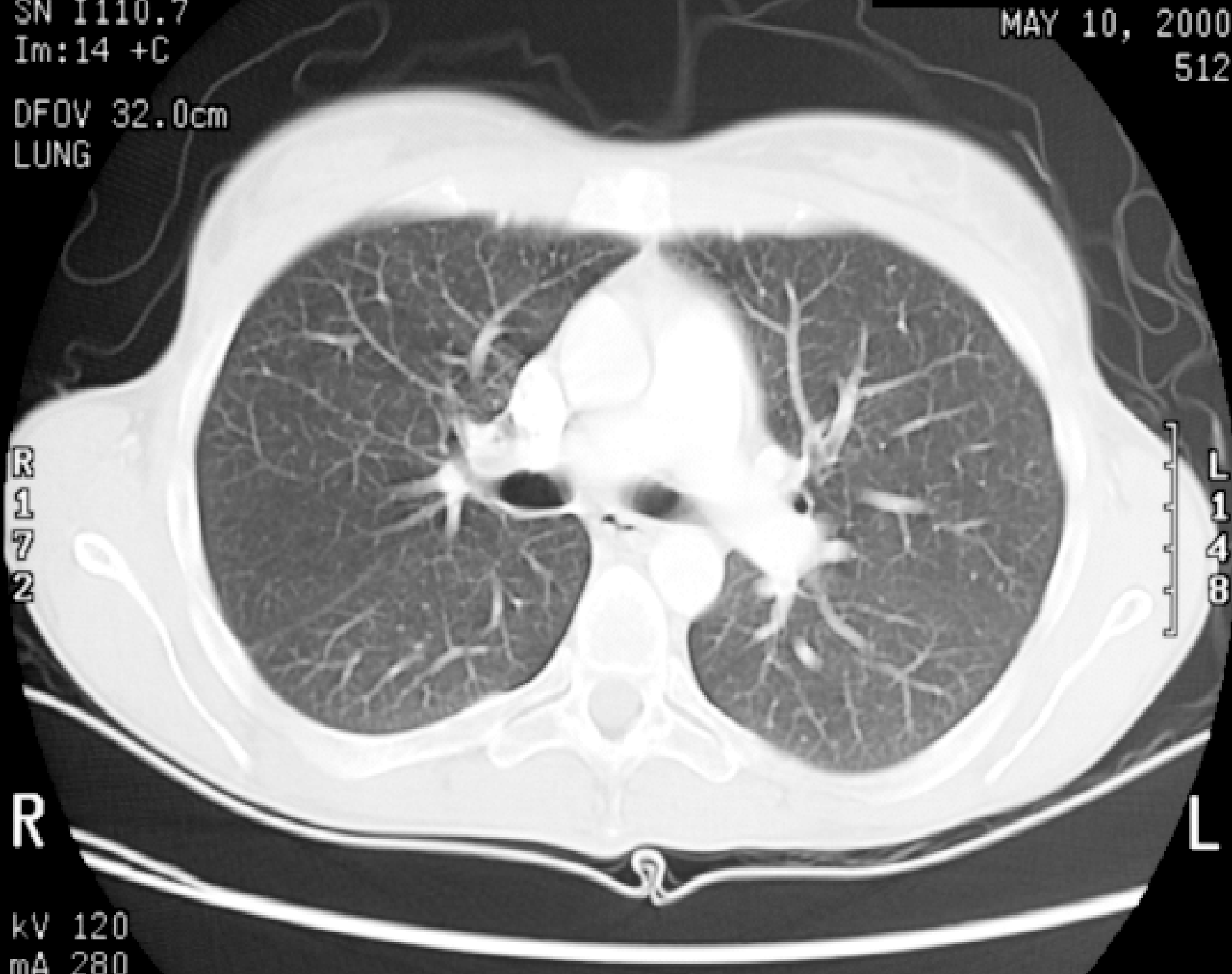

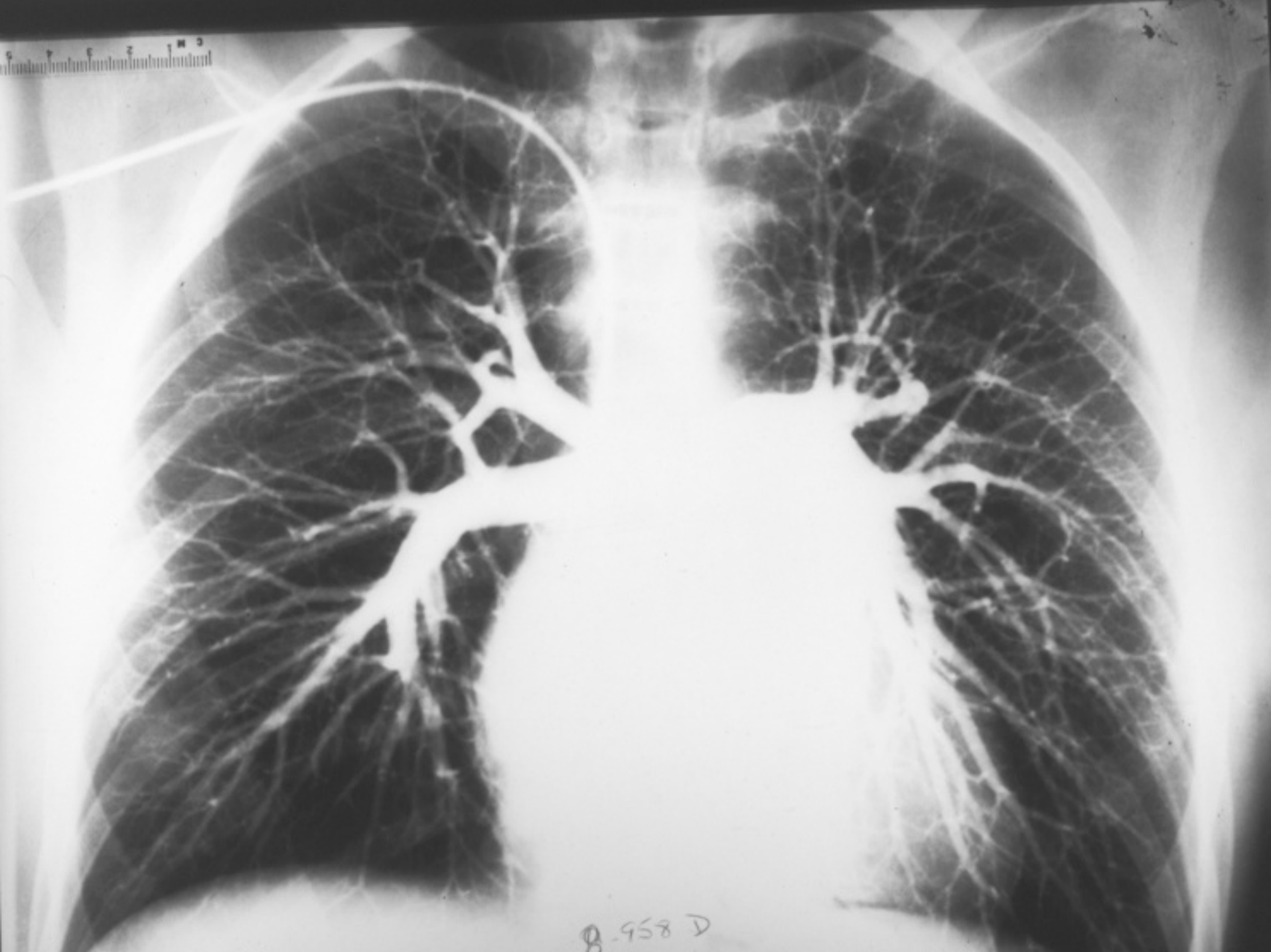

Pulmonary Veins

- Confluence inferior and posterior to origin of arteries
- Empty into left atrium



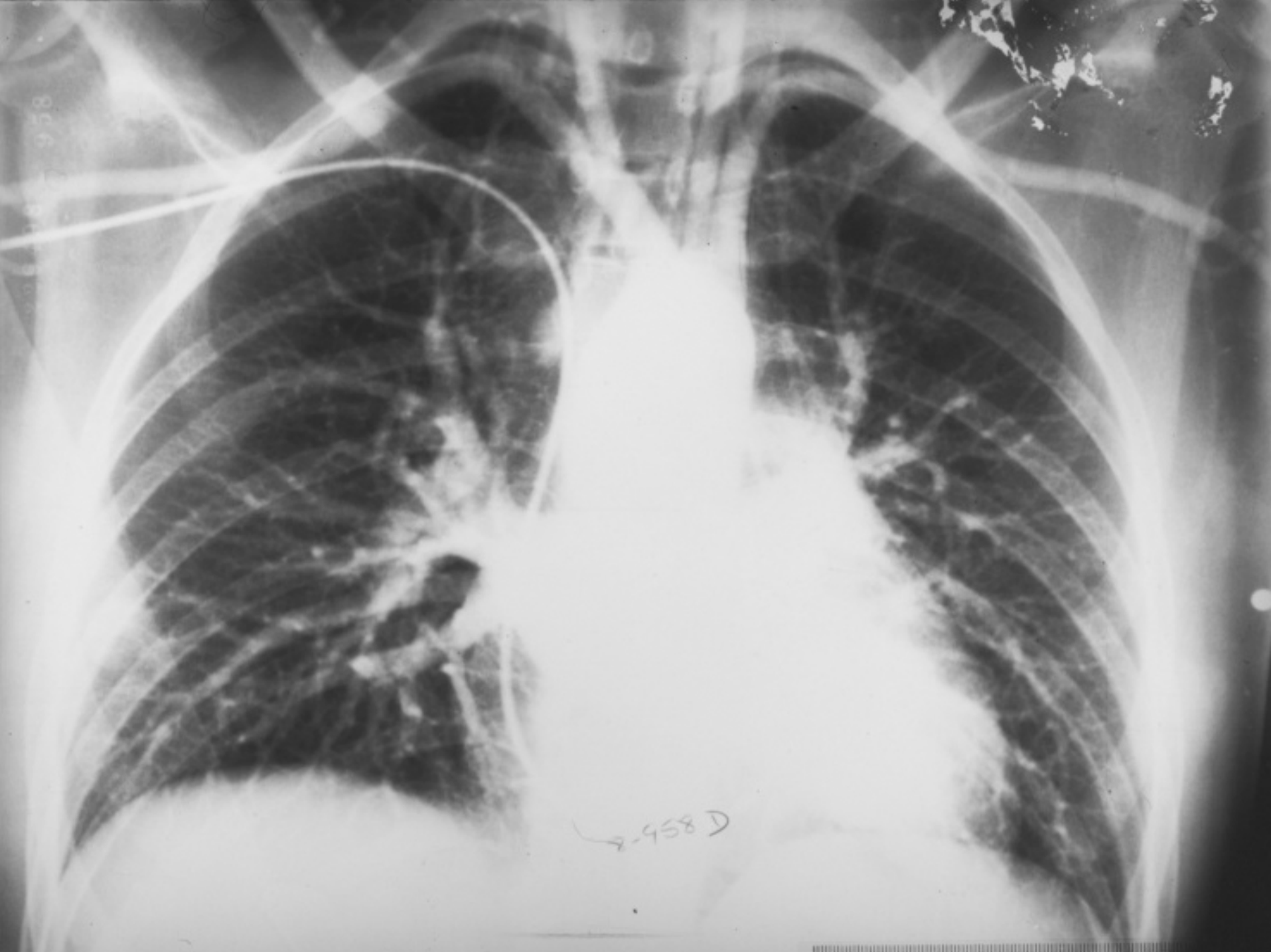

SN 1159.7

Im:21 +C

MAY 10, 2000

512

DFOV 32.0cm

LUNG

R
1
7
2

L
1
4
8

R

L

kV 120

mA 280



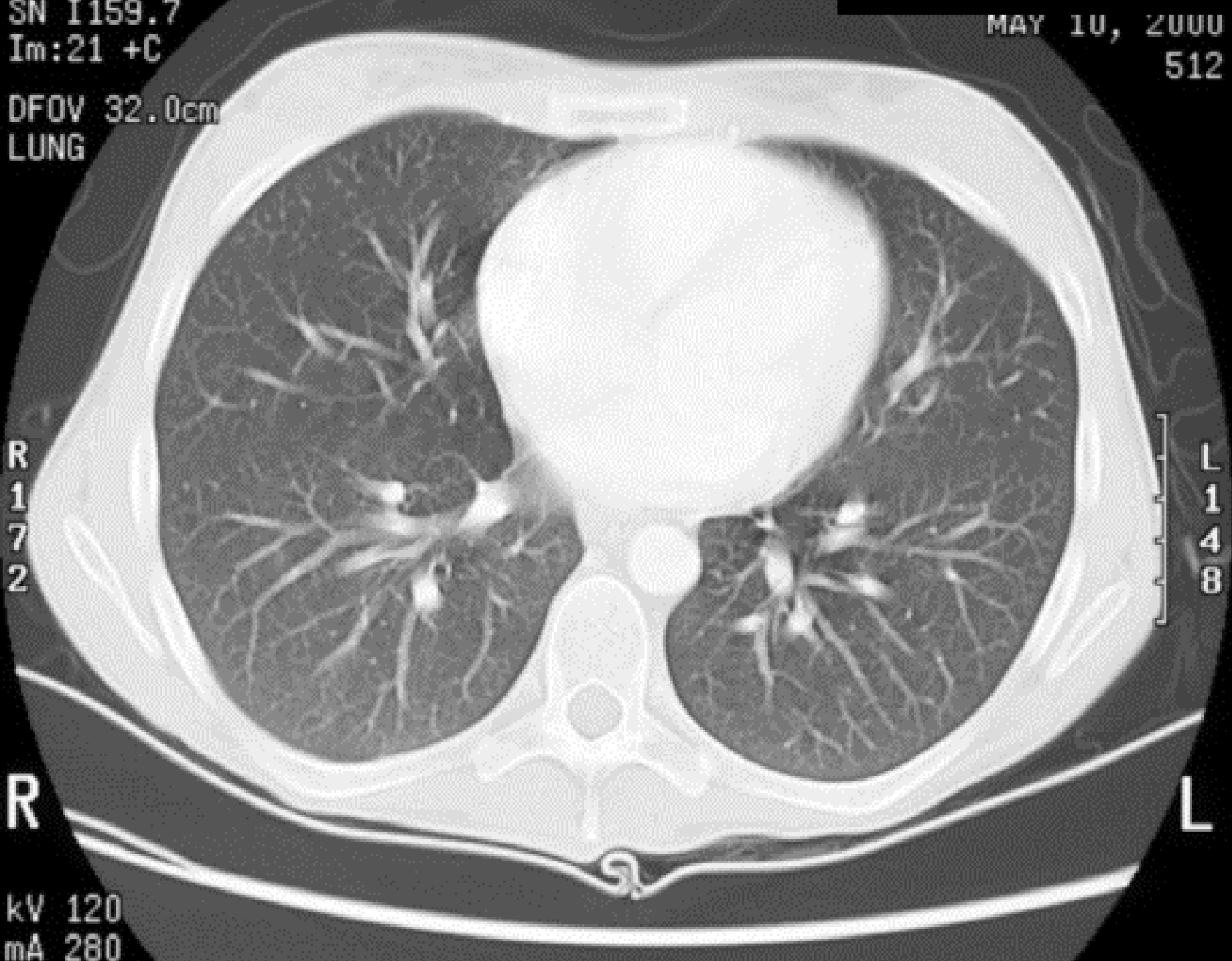

SN 1159.7

Im:21 +C

DFOV 32.0cm

STND

MAY 10, 2000

512

R
1
7
2

L
1
4
8

R

L

kV 120

mA 280



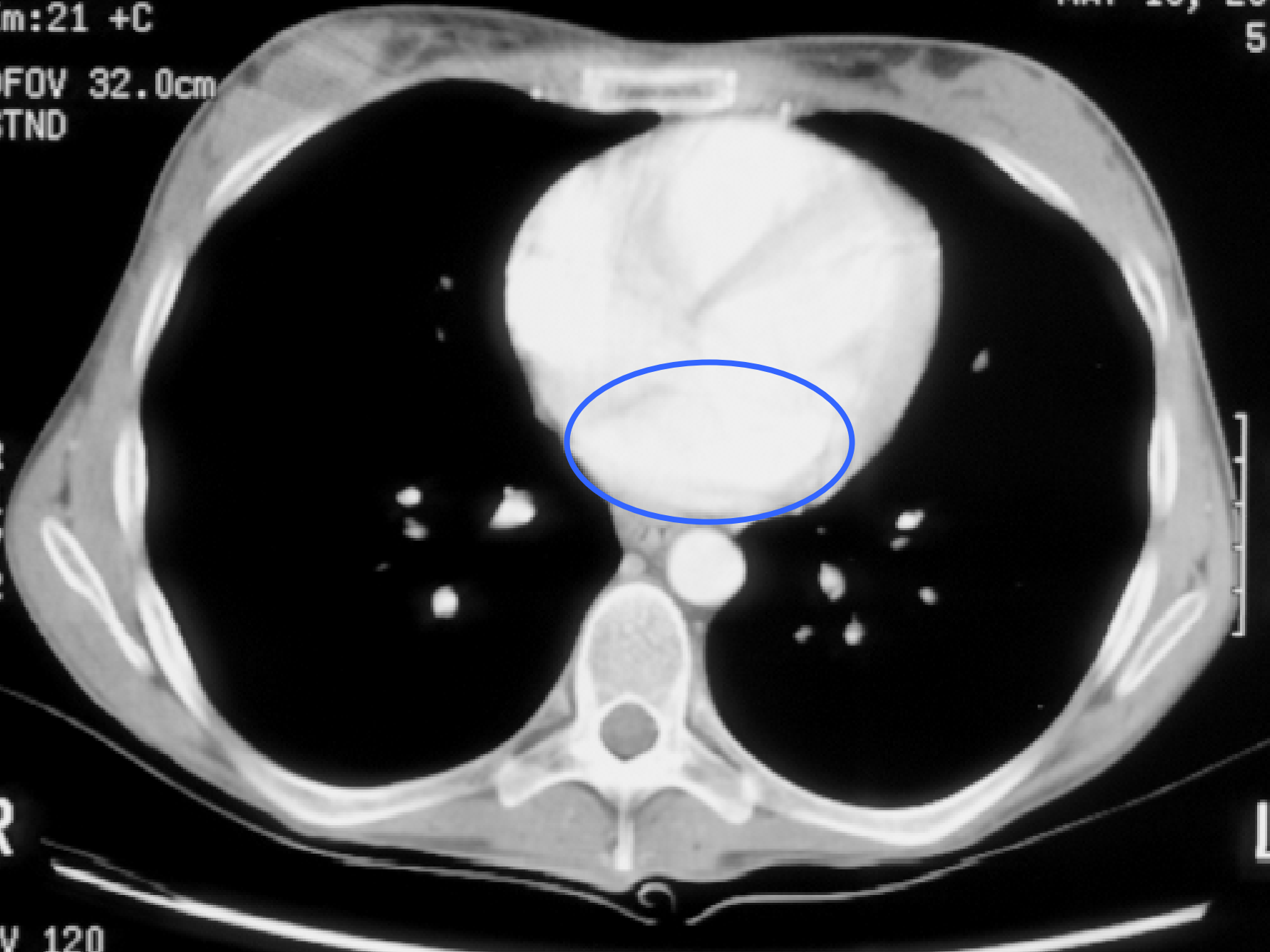

Left Atrium

- Most posterior chamber
- Pulmonary veins enter both sides and top
- Minimal contact with lungs, so not clearly bordered on plain films

SN I159.7

Im:21 +C

DFOV 32.0cm

STND

MAY 10, 2000

512

R
1
7
2

L
1
4
8

R

L

LV 120



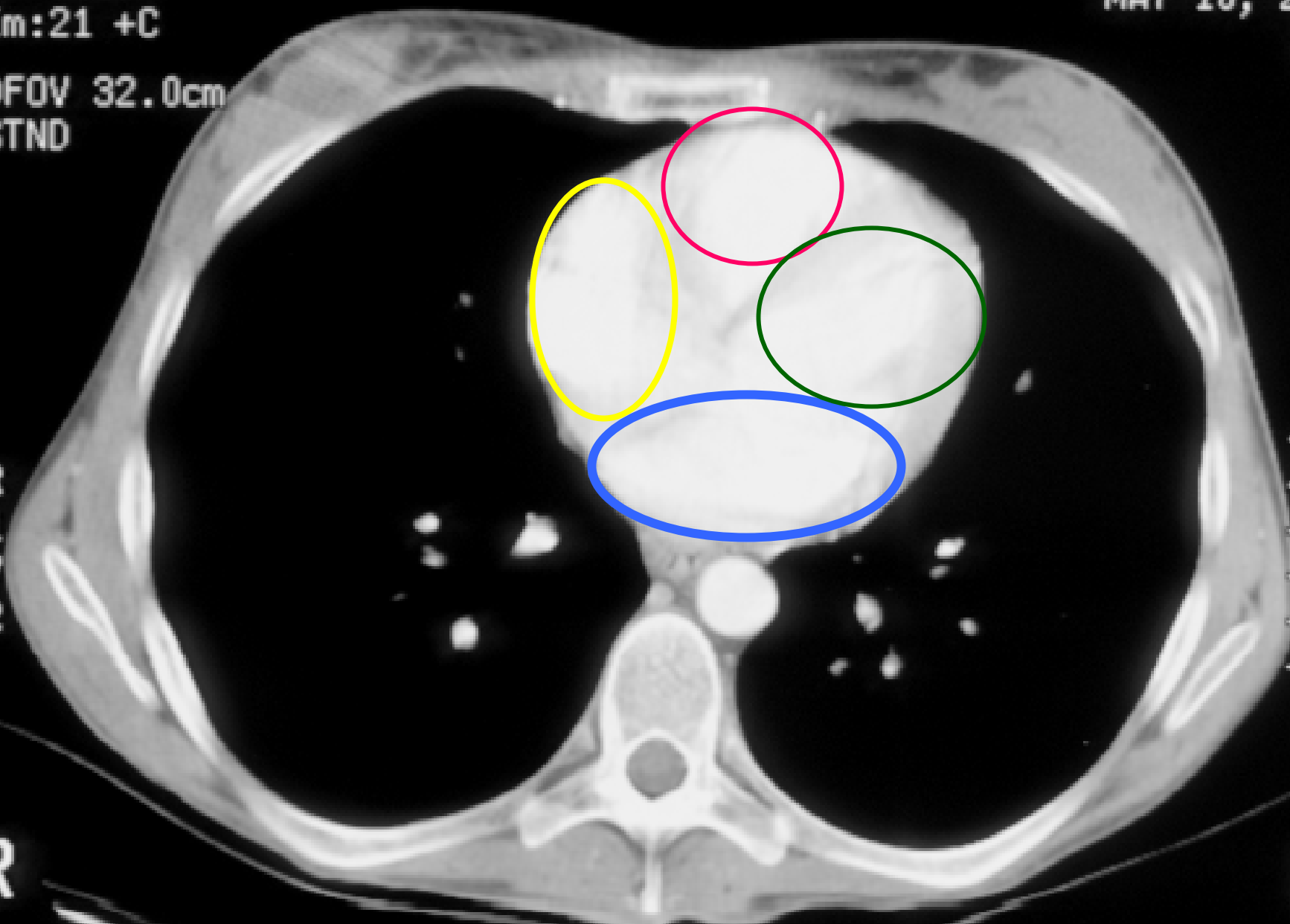

Stu: 00362
Ser: 003/08
Ima: 004/014

A138

R
151

L
161

2+



P182

SN 1159.7

Im:21 +C

DFOV 32.0cm

STND

MAY 10, 2000

512

R
1
7
2

L
1
4
8

R

L

kV 120

mA 280



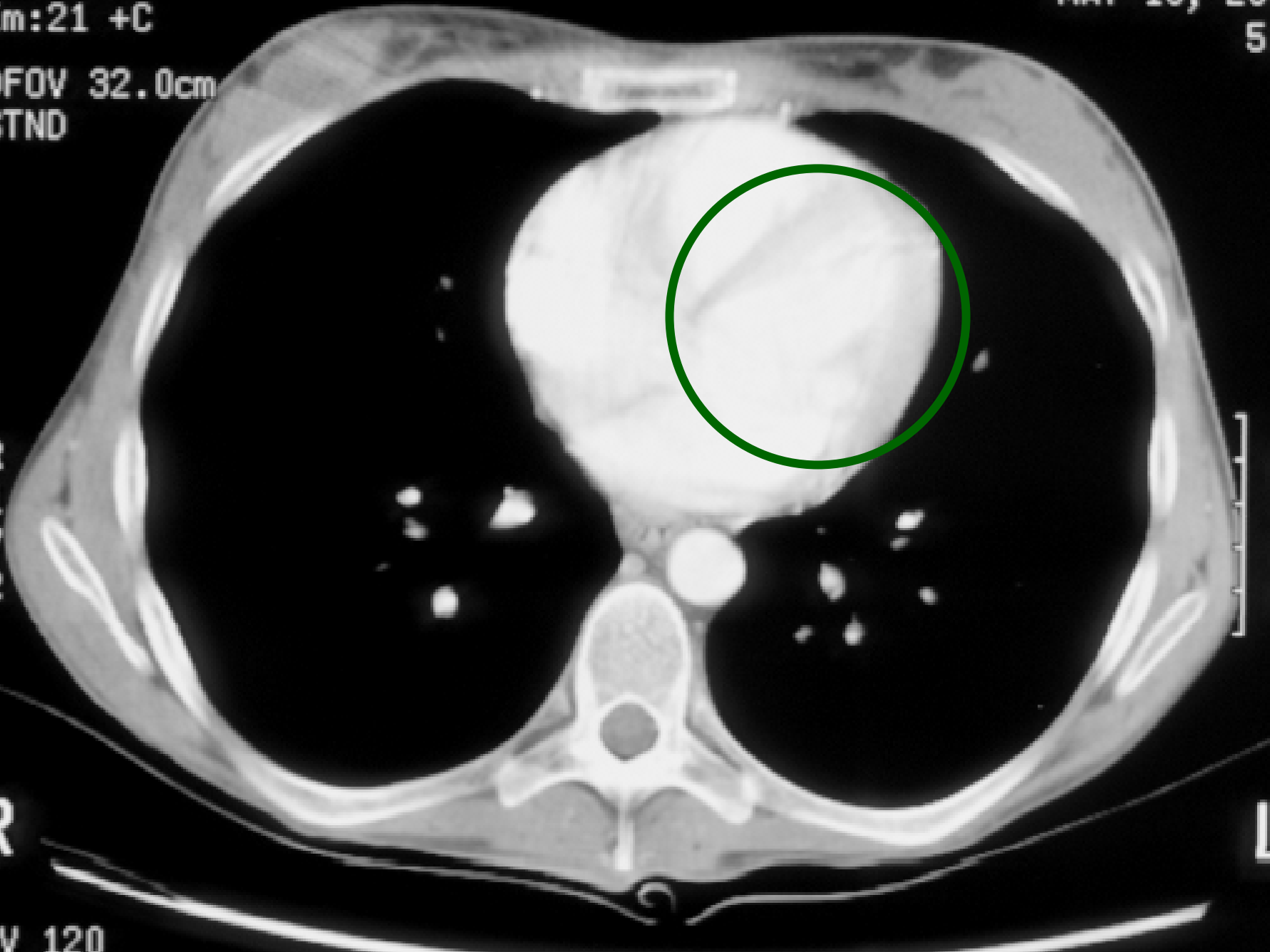

Left Ventricle

- Entire left heart border
- Aorta emerges from right upper border

SN 1159.7

Im:21 +C

DFOV 32.0cm

STND

MAY 10, 2000

512

R
1
7
2

L
1
4
8

R

L

kV 120

mA 280



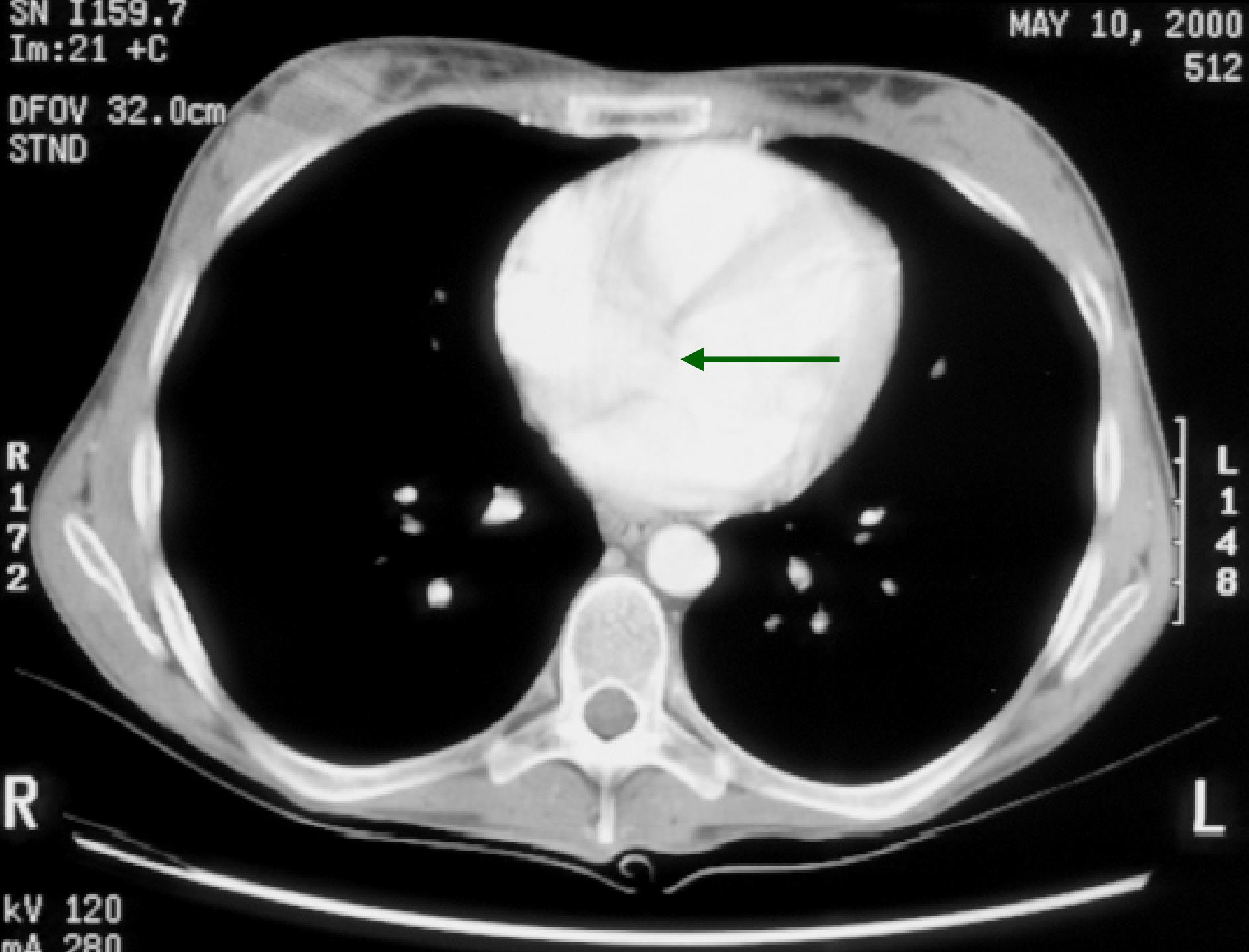

SN 1152.7

Im:20 +C

MAY 10, 2000

512

DFOV 32.0cm

STND

R
1
7
2

L
1
4
8

R

L

kV 120

mA 280



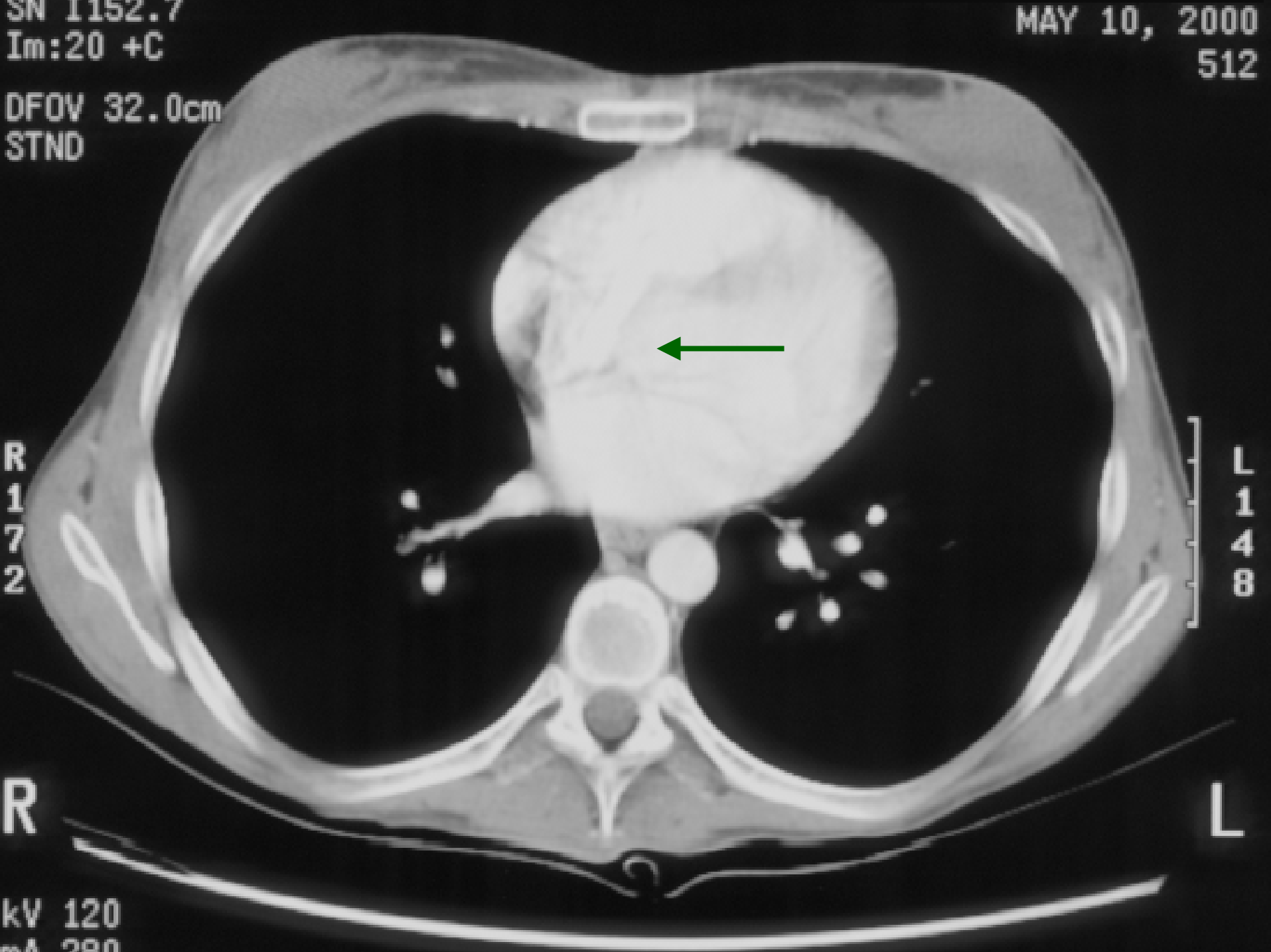

SN I138.7

Im:18 +C

MAY 10, 2000

512

DFOV 32.0cm

STND

R
1
7
2

L
1
4
8

R

L

kV 120

mA 280



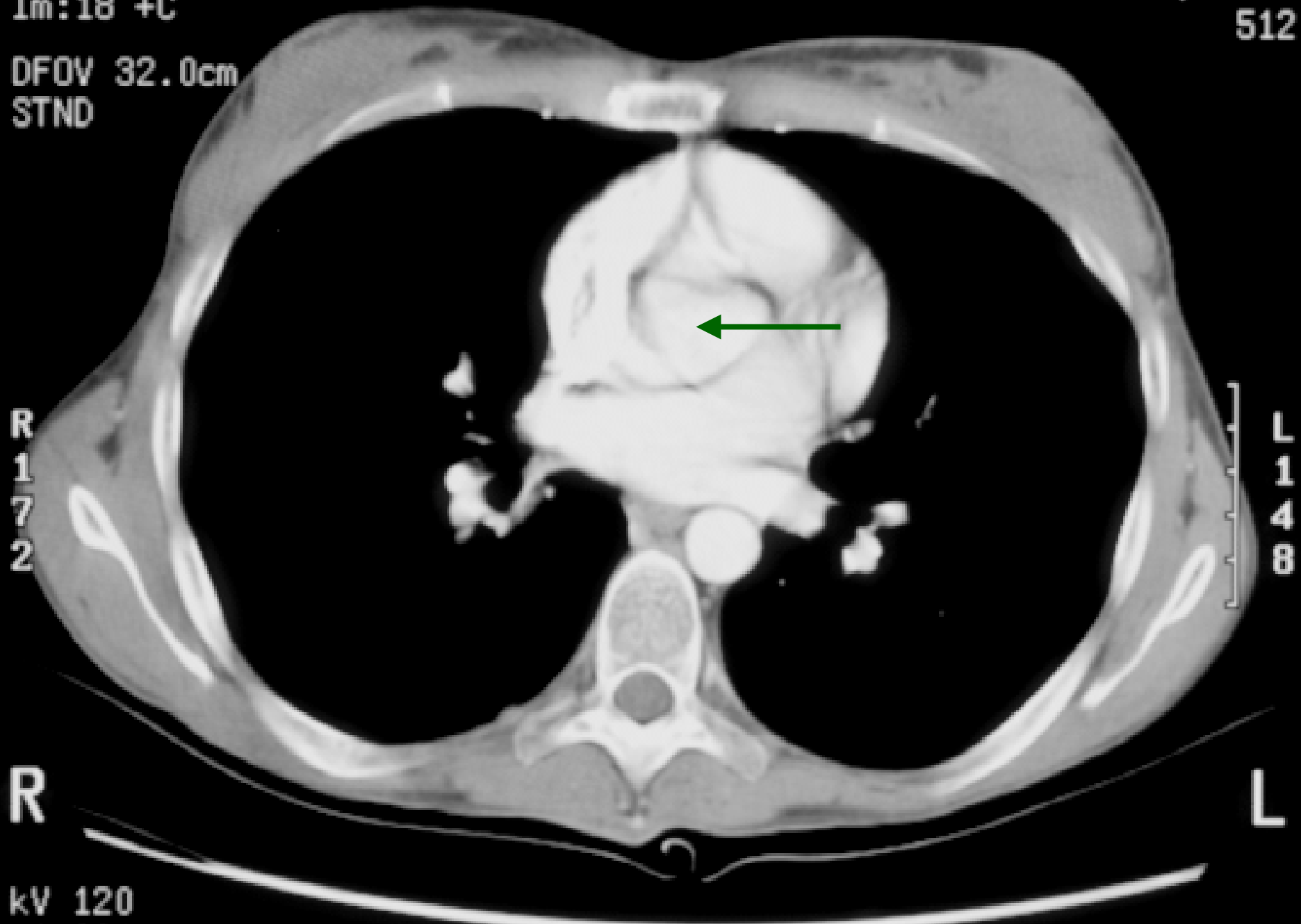

SN I131.7

Im:17 +C

MAY 10, 2000

512

DFOV 32.0cm

STND

R
1
7
2

L
1
4
8

R

L

kV 120

mA 200







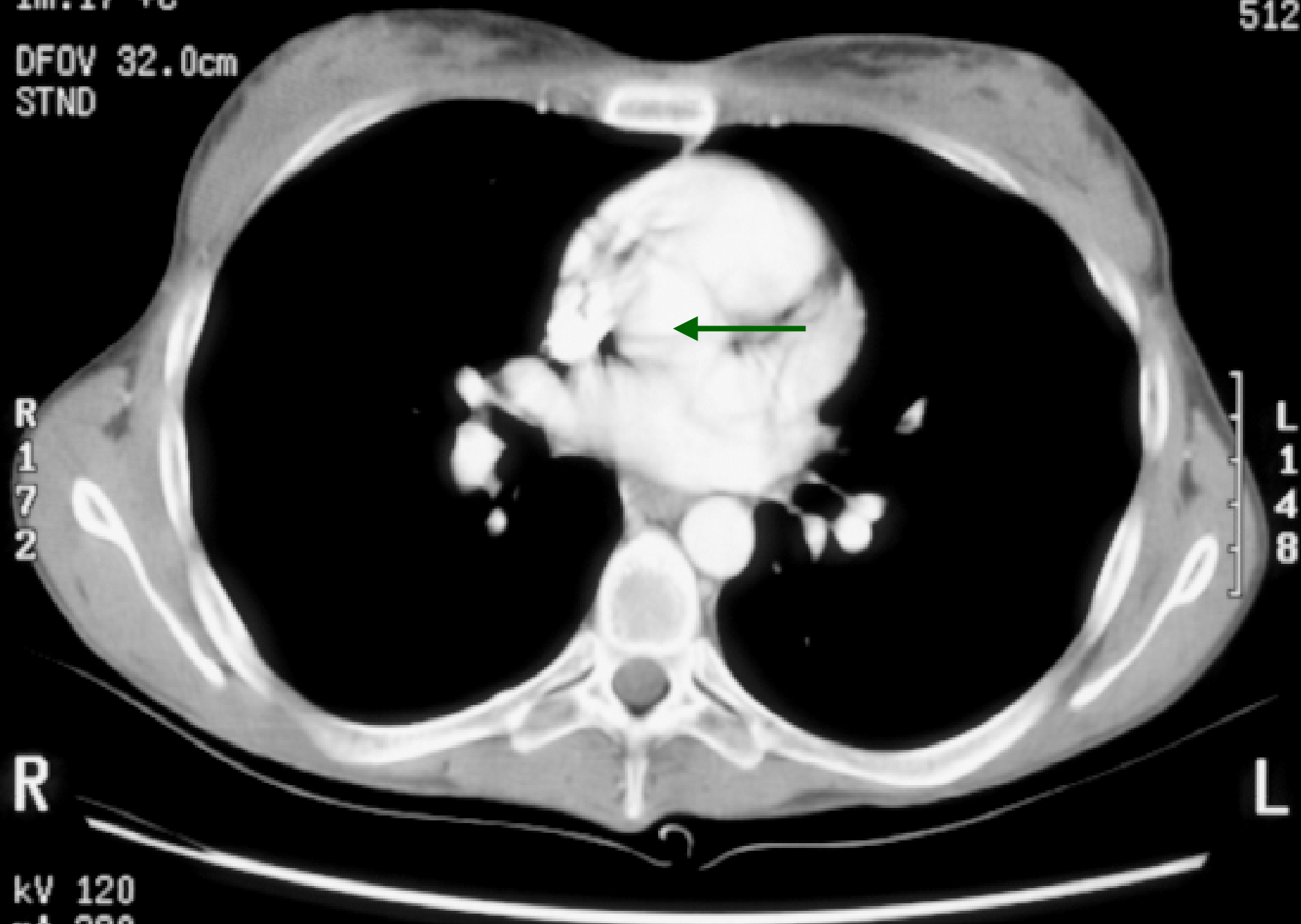

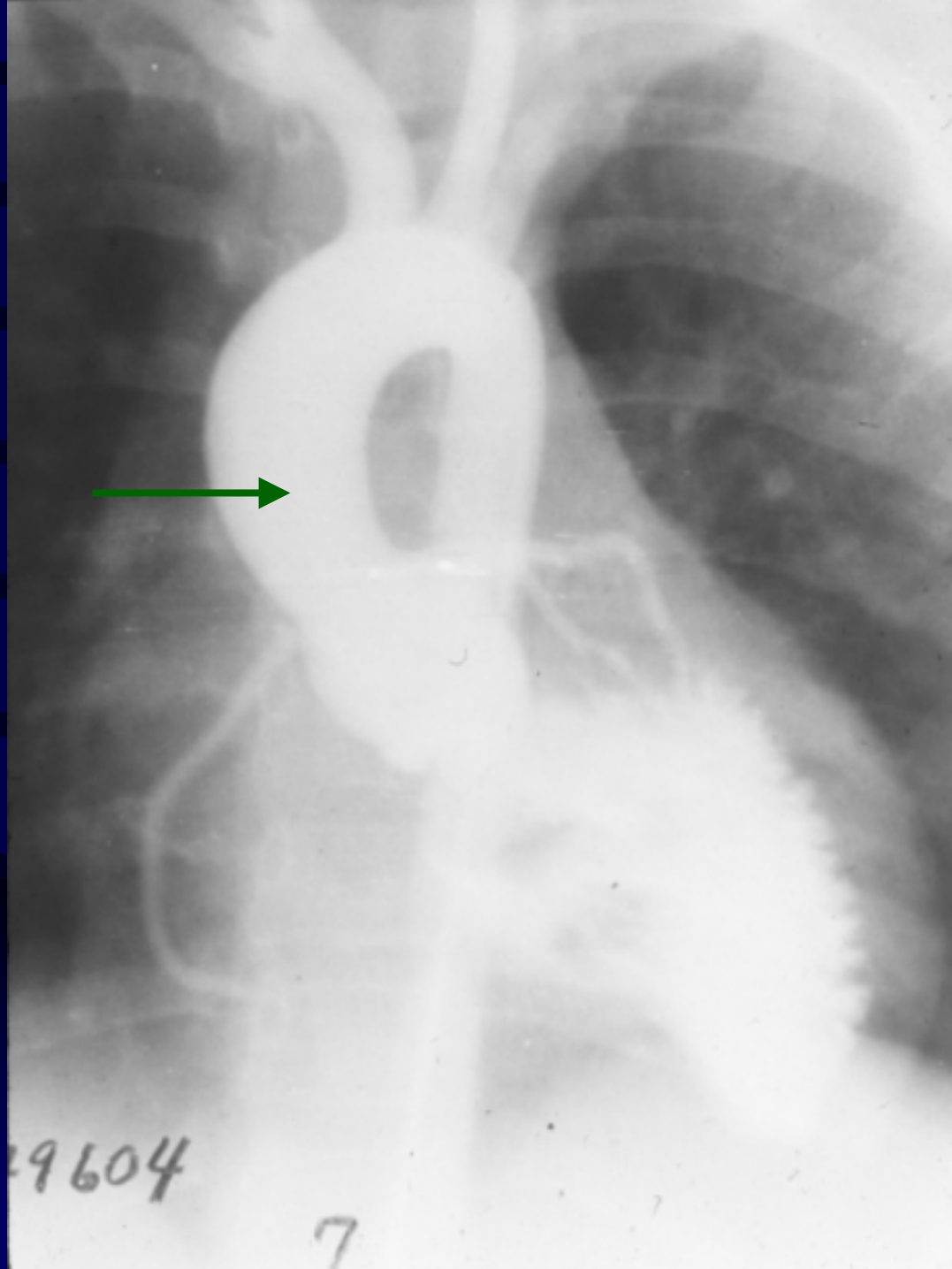

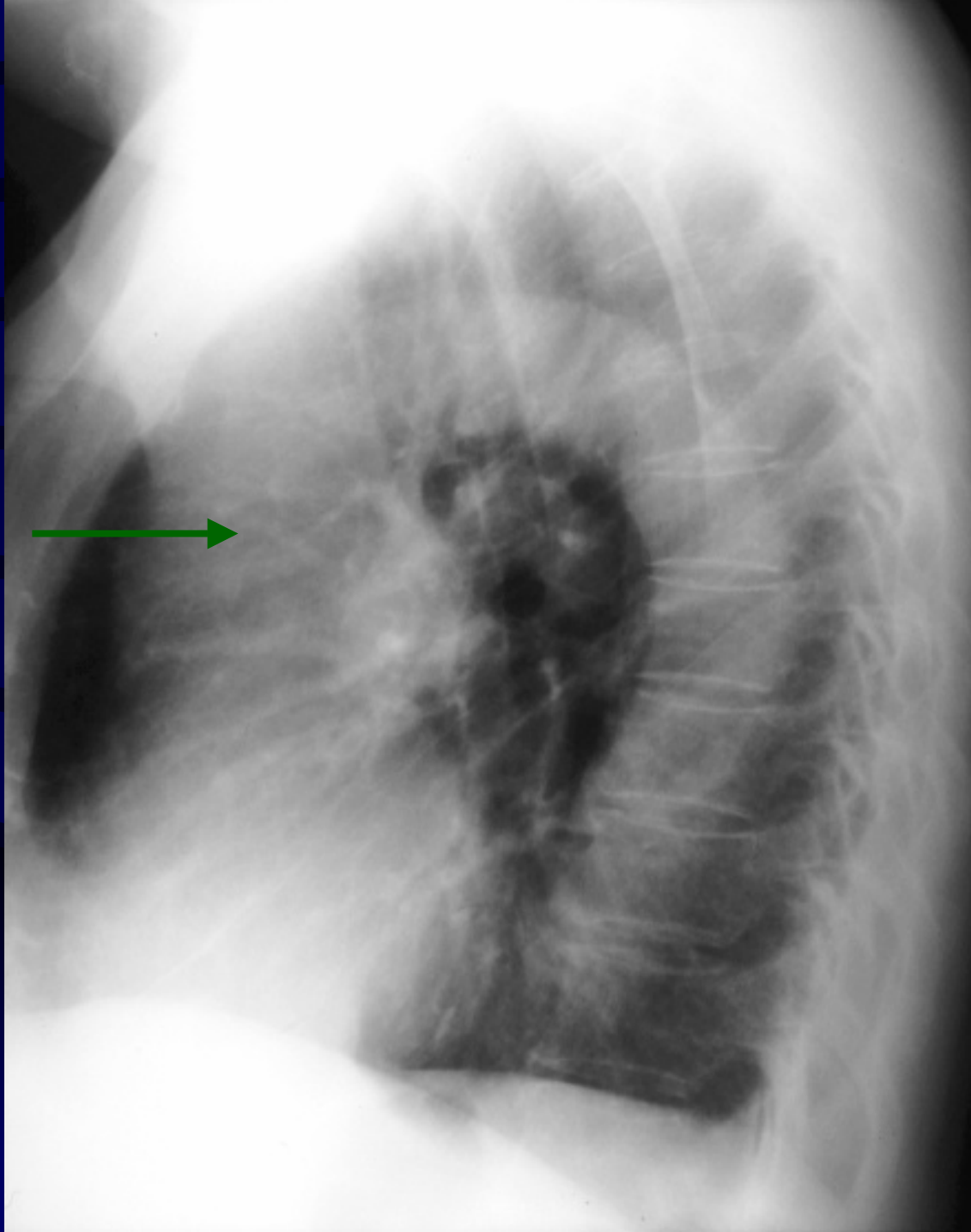

SN I110.7

Im:14 +C

MAY 10, 2000

512

DFOV 32.0cm

STND



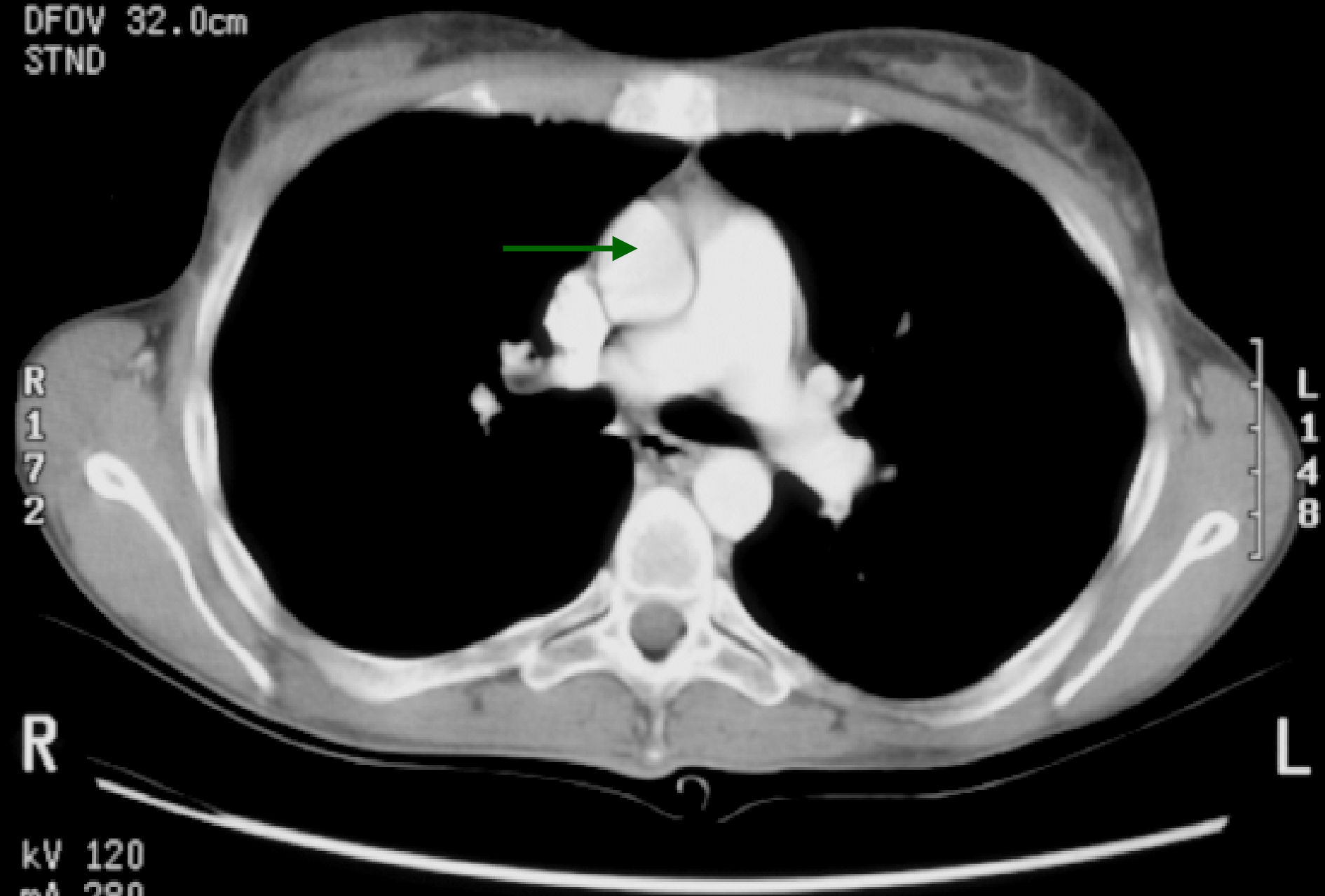

SN 1103.7

Im:13 +C

MAY 10, 2000

512

DFOV 32.0cm

STND



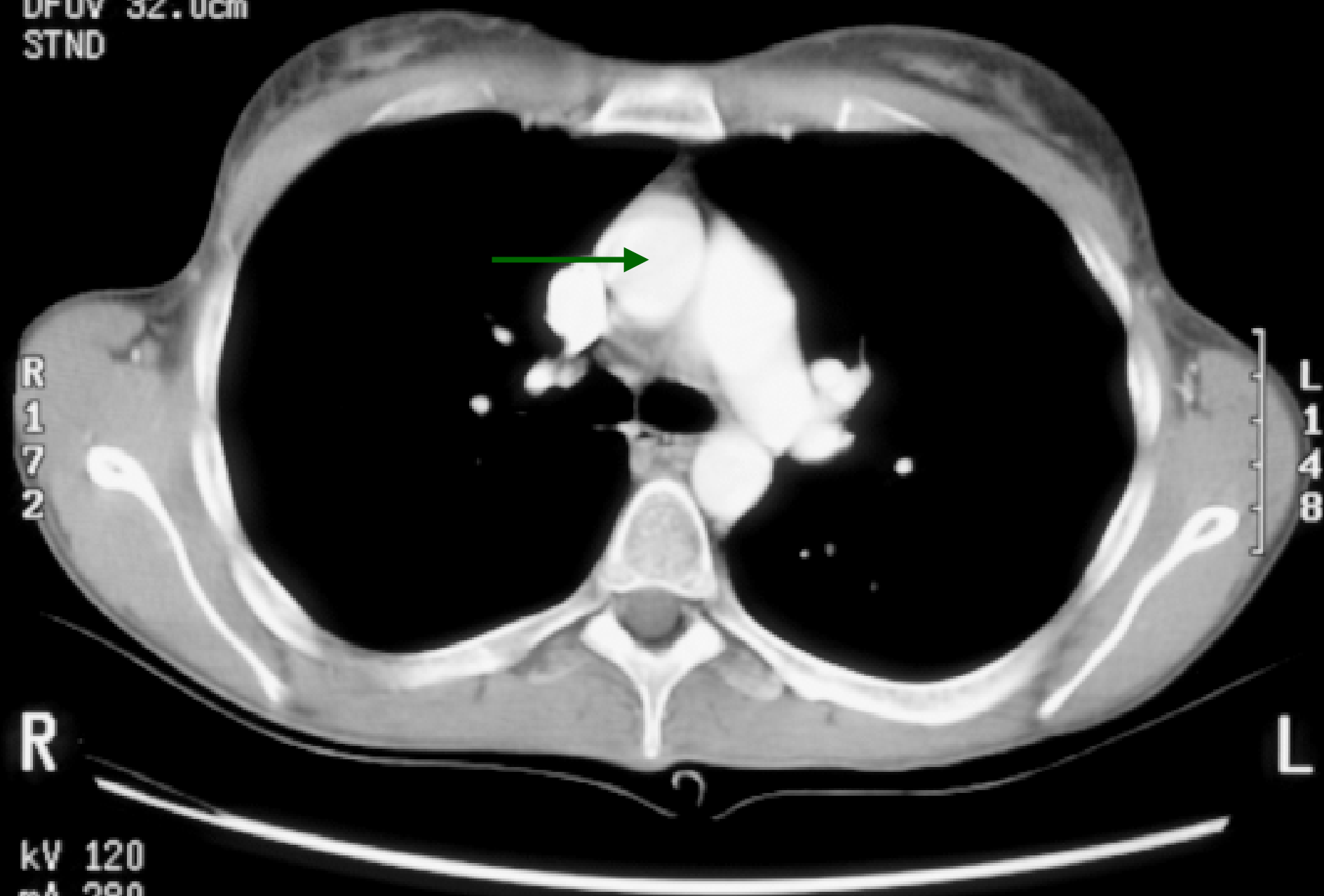

RIGHT



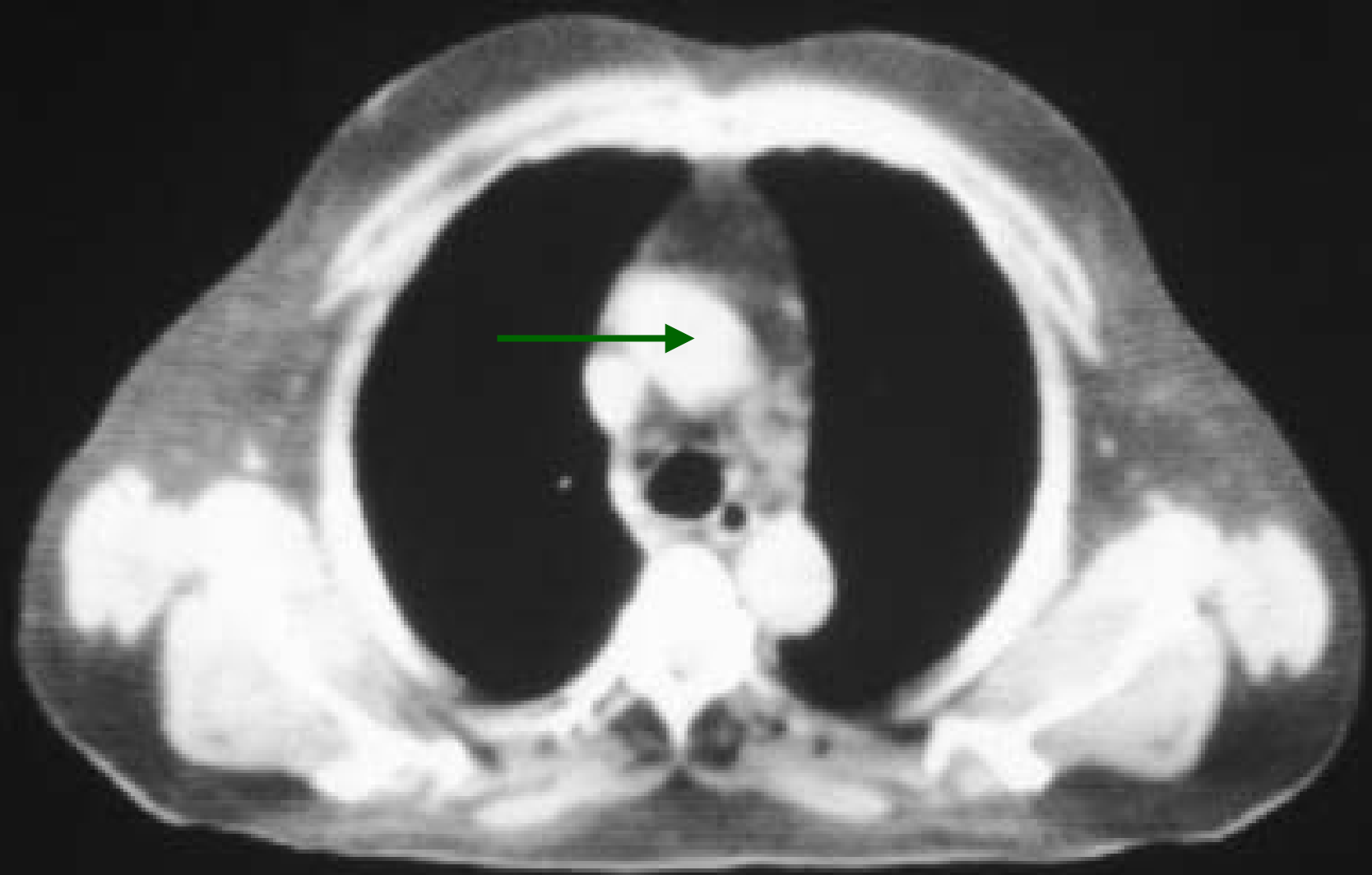

Im:11 +C

MAY 10, 2000
512

DFOV 32.0cm
STND



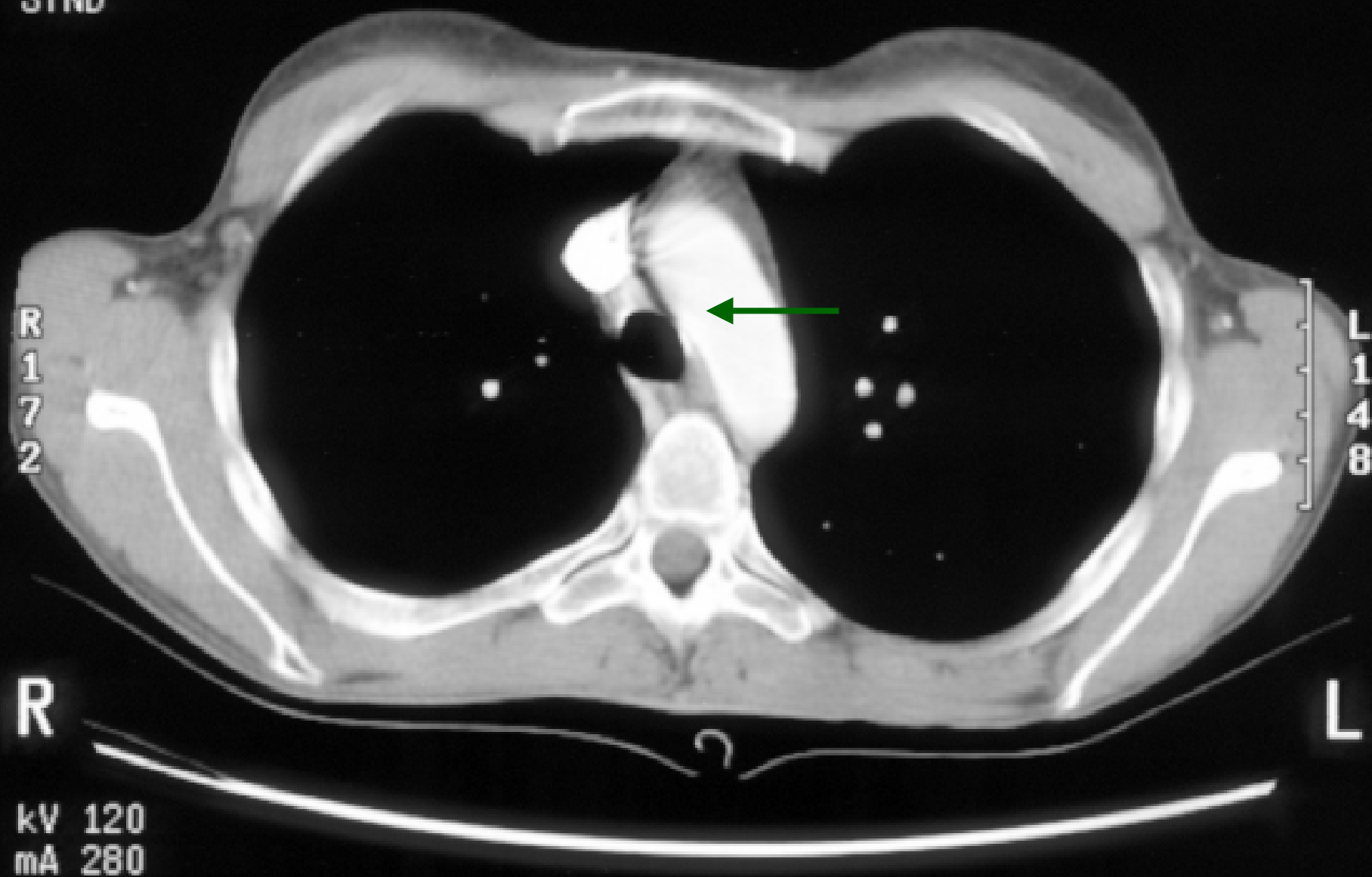

SN 168.7

Im:8 +C

MAY 10, 2000

512

DFOV 32.0cm

STND

R
1
7
2

L
1
4
8

R

L

kV 120

mA 280



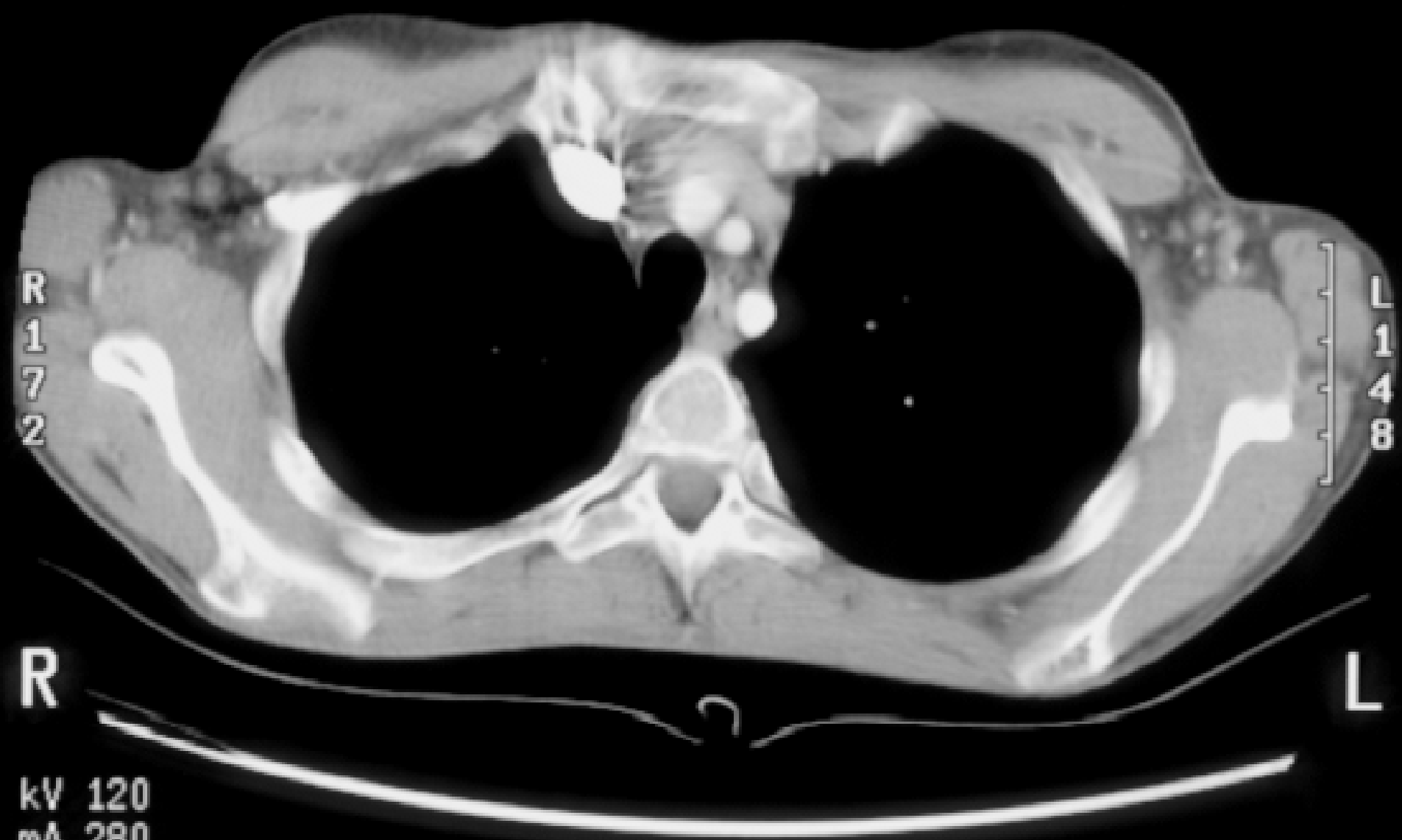

Great Systemic Arteries

Superior branches of aortic arch

- Brachiocephalic
- Left common carotid
- Left subclavian

SN 168.7

Im:8 +C

MAY 10, 2000

512

DFOV 32.0cm

STND



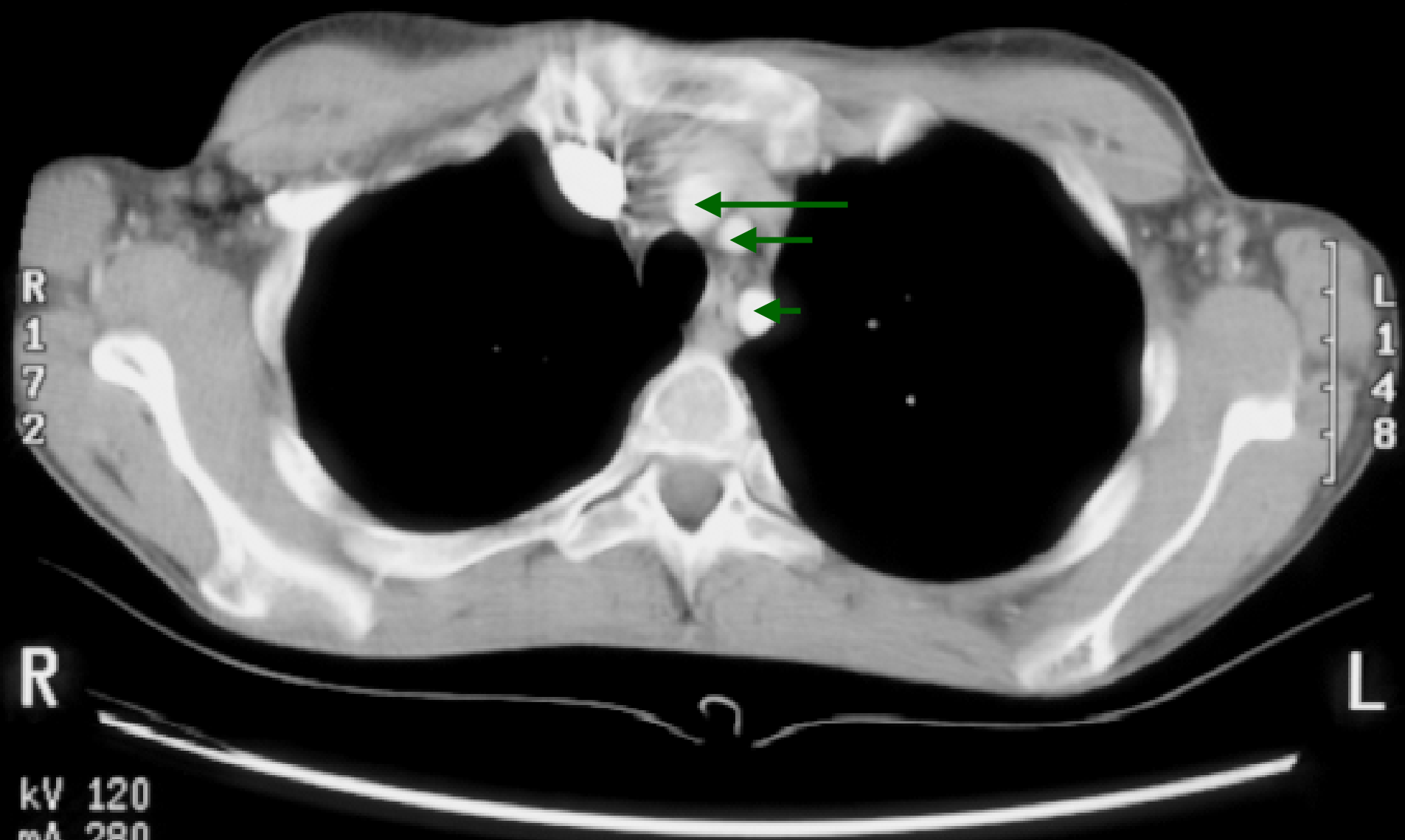

Im:11 +C

MAY 10, 2000
512

DFOV 32.0cm
STND



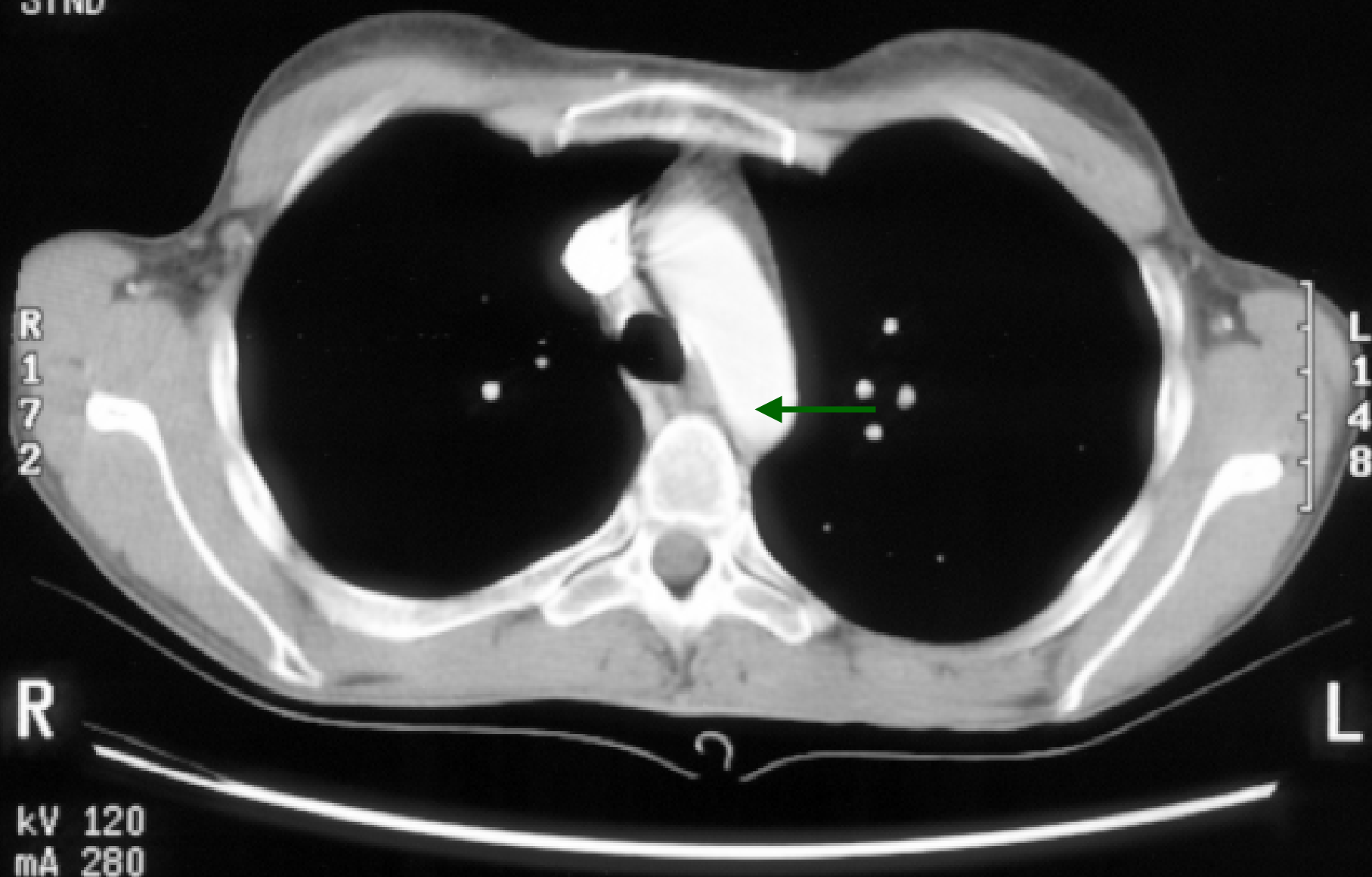

RIGHT



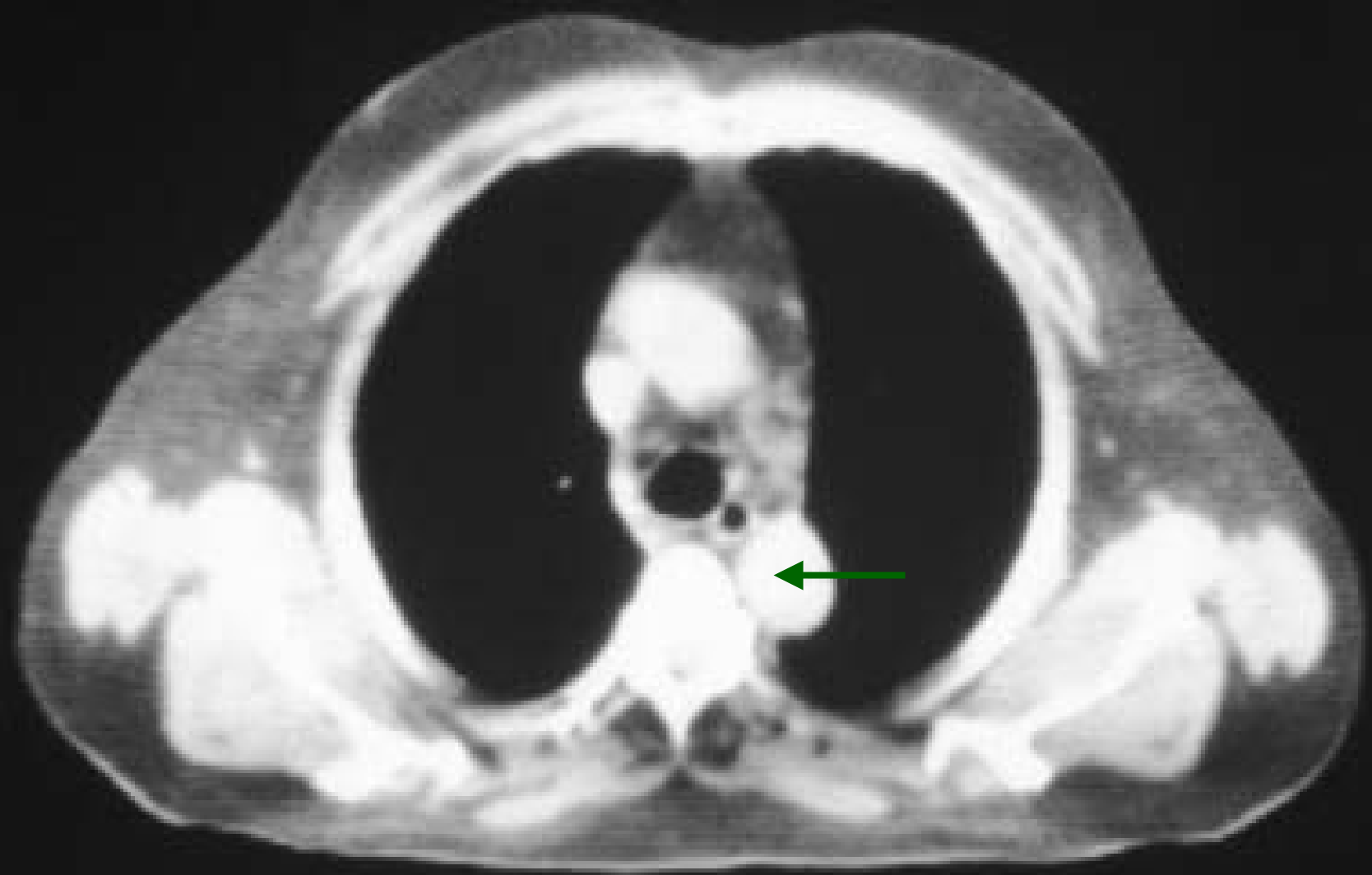

SN 1103.7

Im:13 +C

MAY 10, 2000

512

DFOV 32.0cm

STND



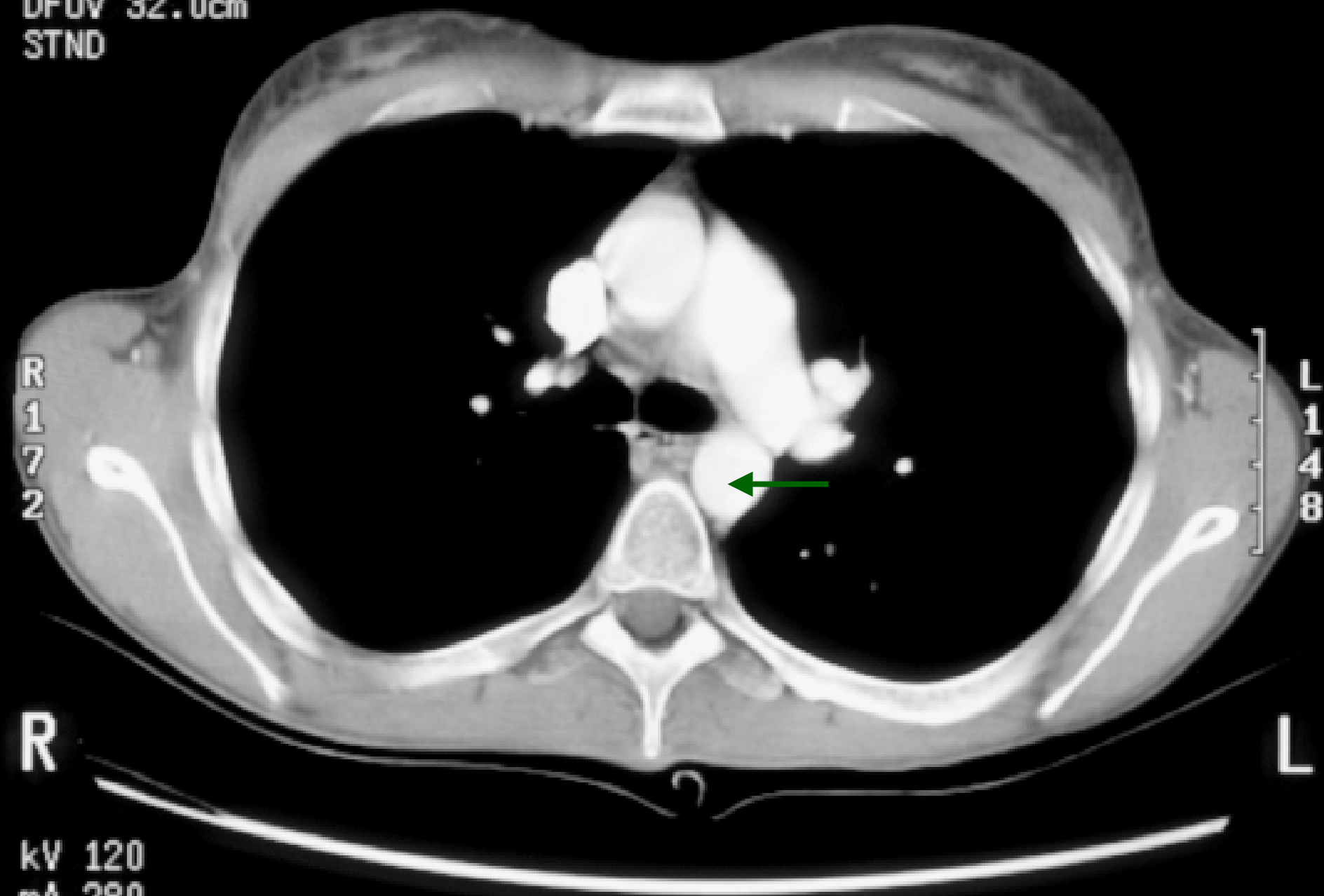

SN I110.7

Im:14 +C

MAY 10, 2000

512

DFOV 32.0cm

STND

R
1
7
2

L
1
4
8

R

L

kV 120

mA 280



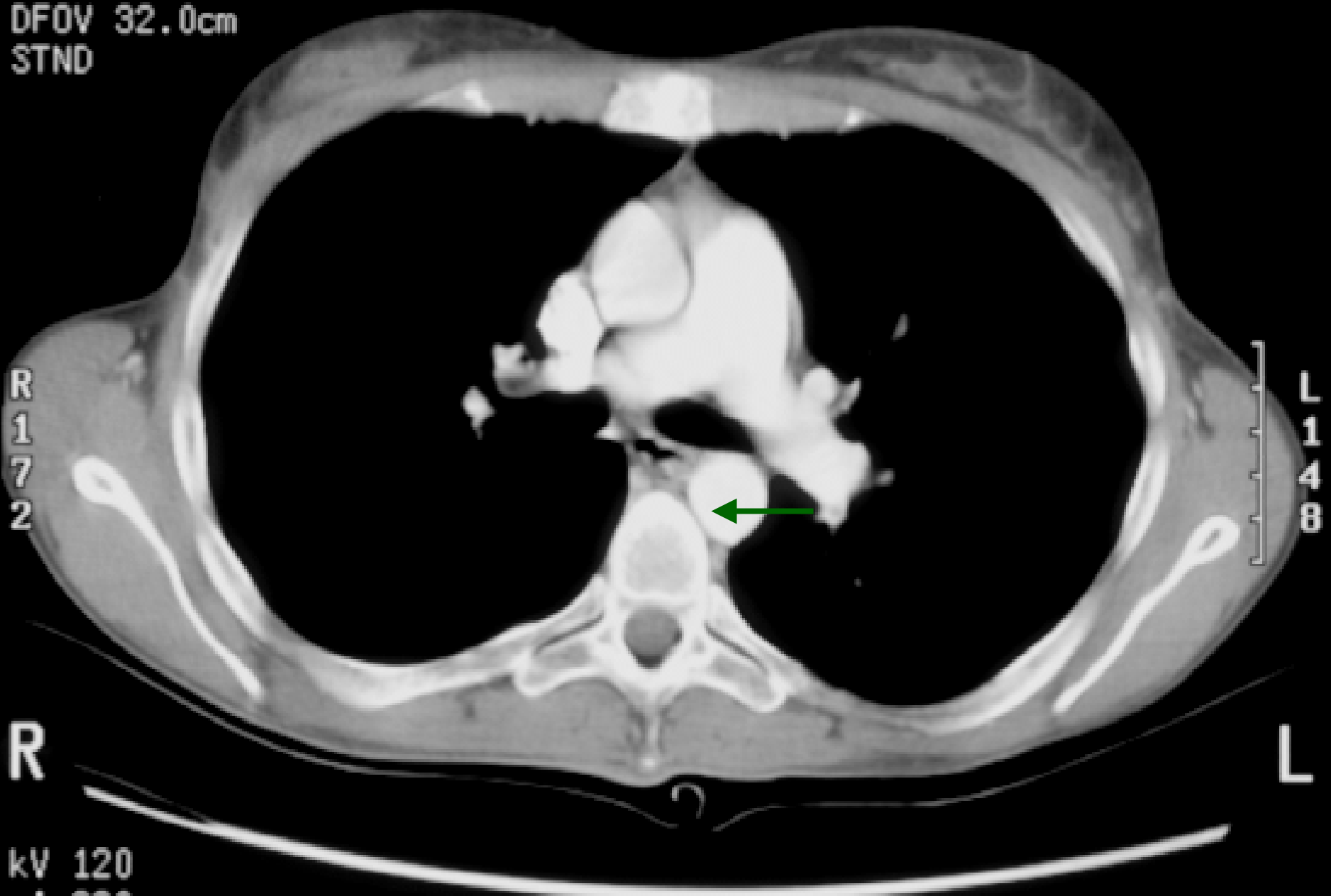

SN I131.7

Im:17 +C

MAY 10, 2000

512

DFOV 32.0cm

STND

R
1
7
2

L
1
4
8

R

L

kV 120

mA 200



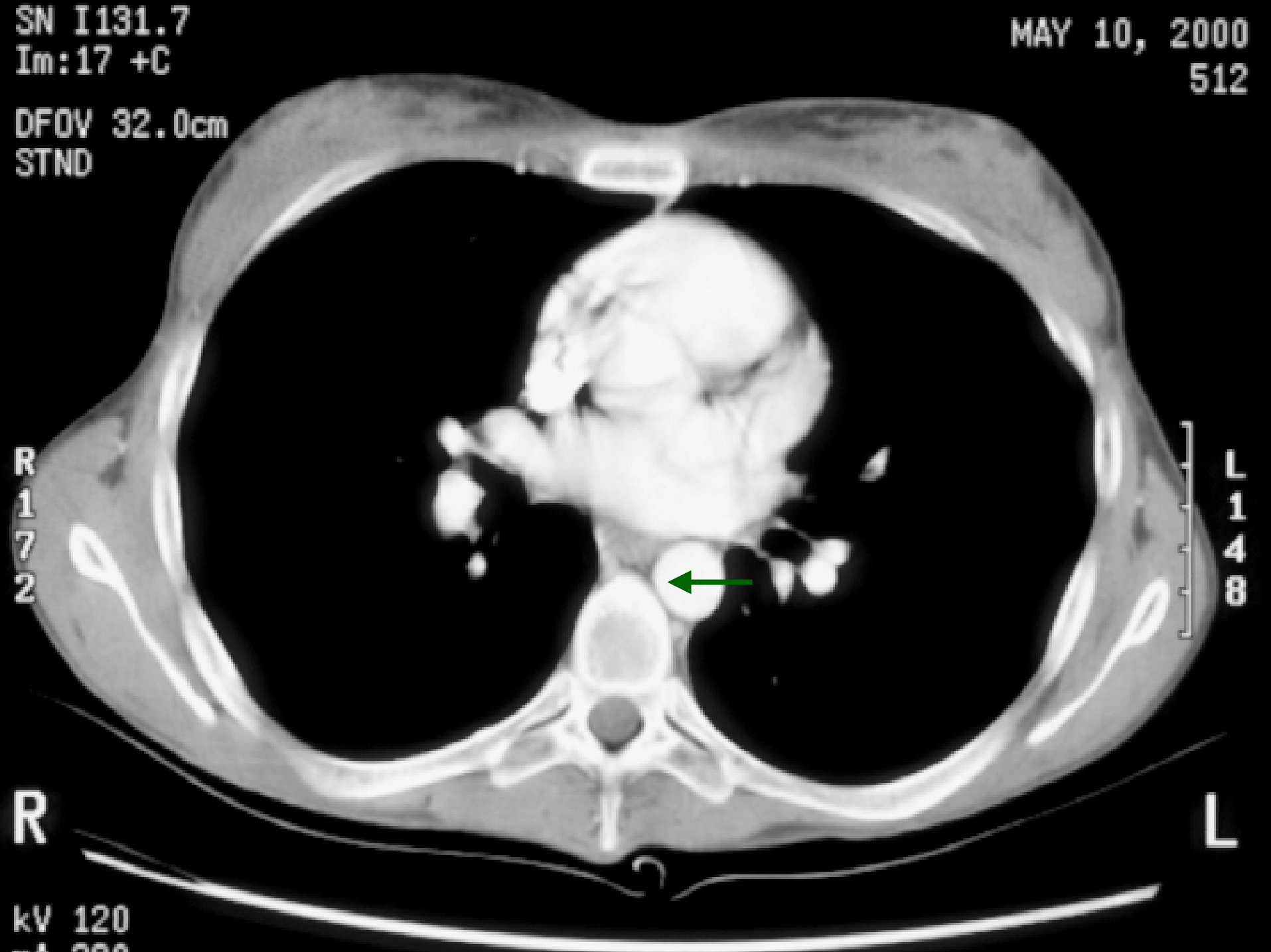

SN 1159.7

Im:21 +C

DFOV 32.0cm

STND

MAY 10, 2000

512

R
1
7
2

L
1
4
8

R

L

kV 120

mA 280





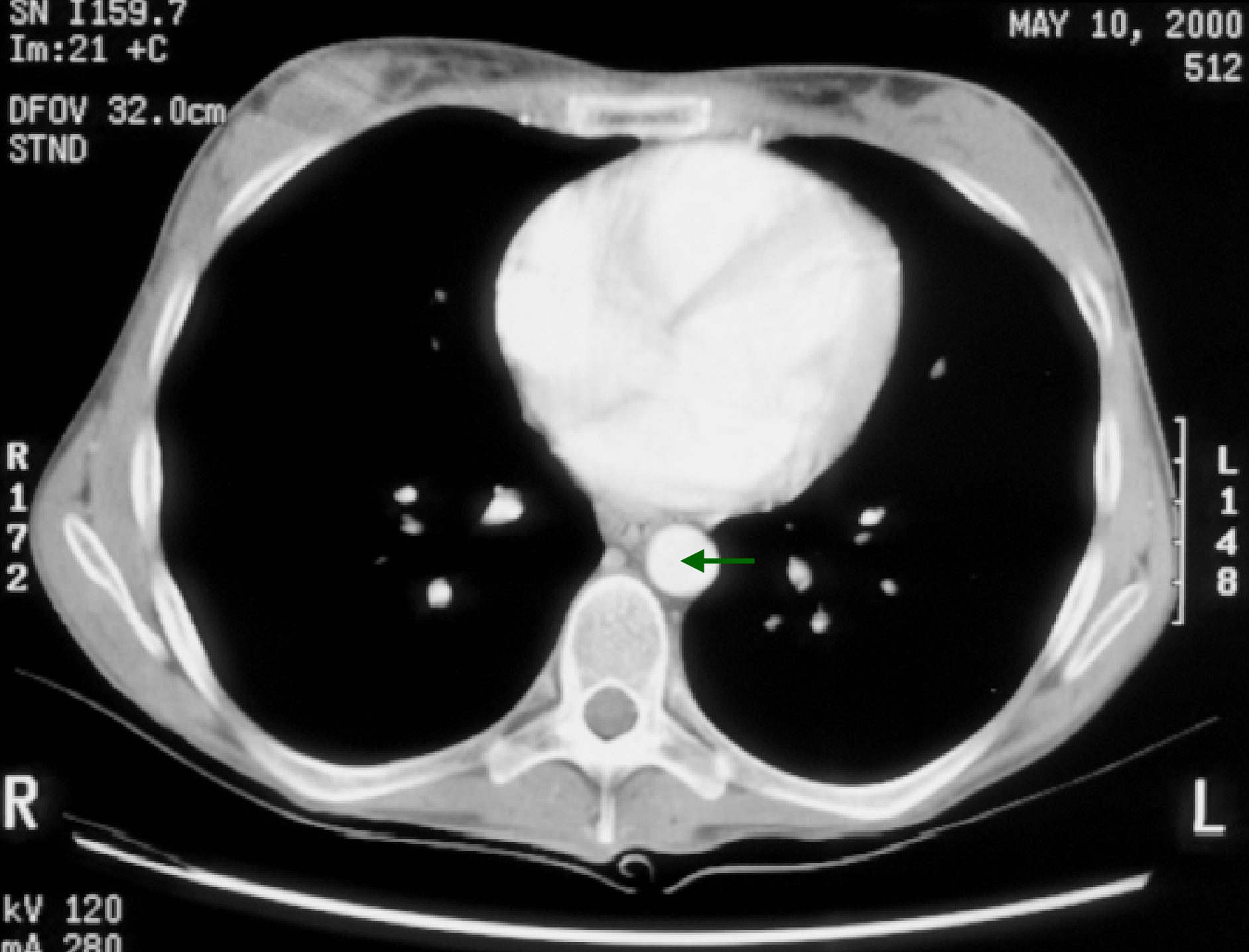

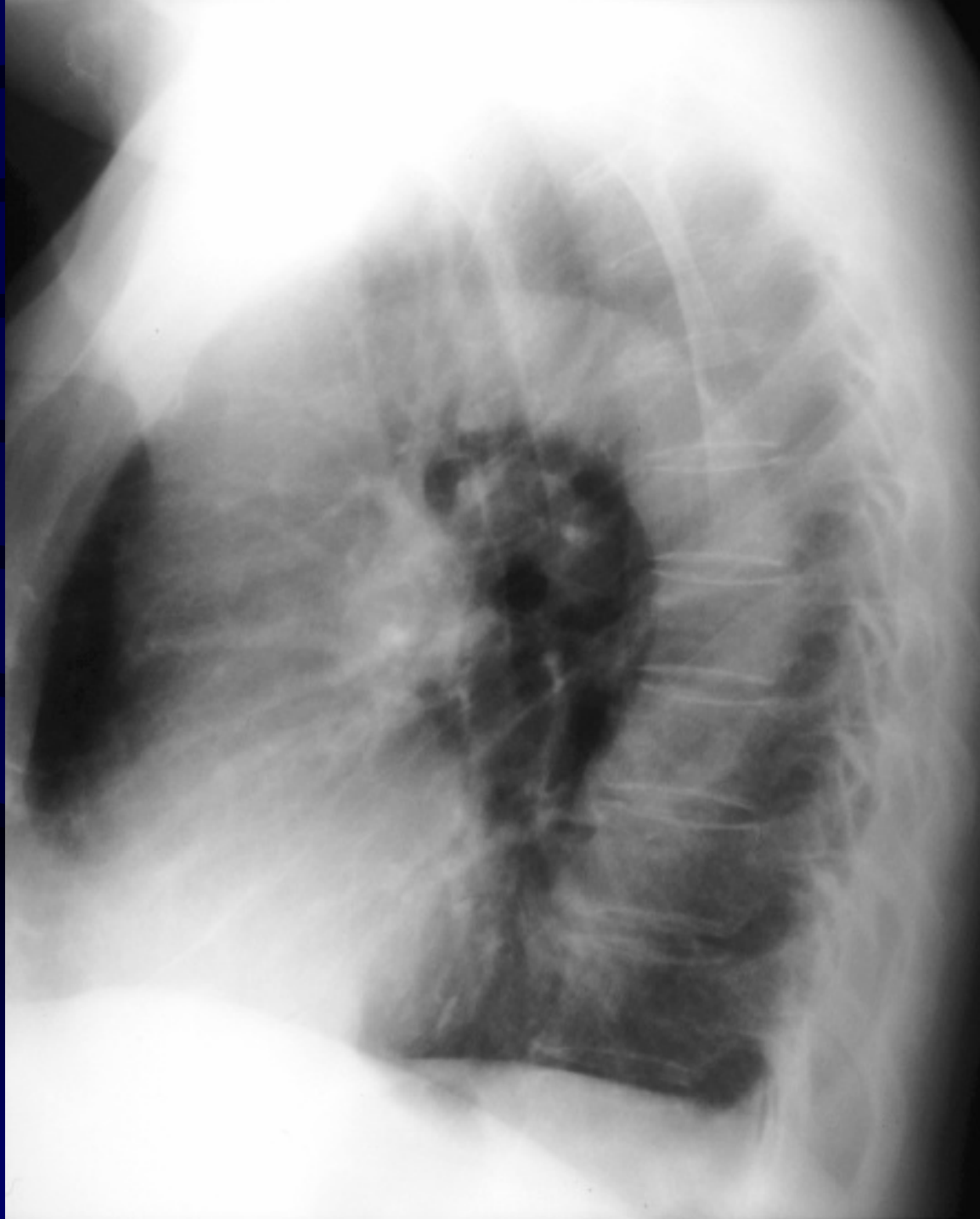

SN I159.7

Im:21 +C

DFOV 32.0cm

STND

MAY 10, 2000

512

R
1
7
2

L
1
4
8

R

L

LV 120



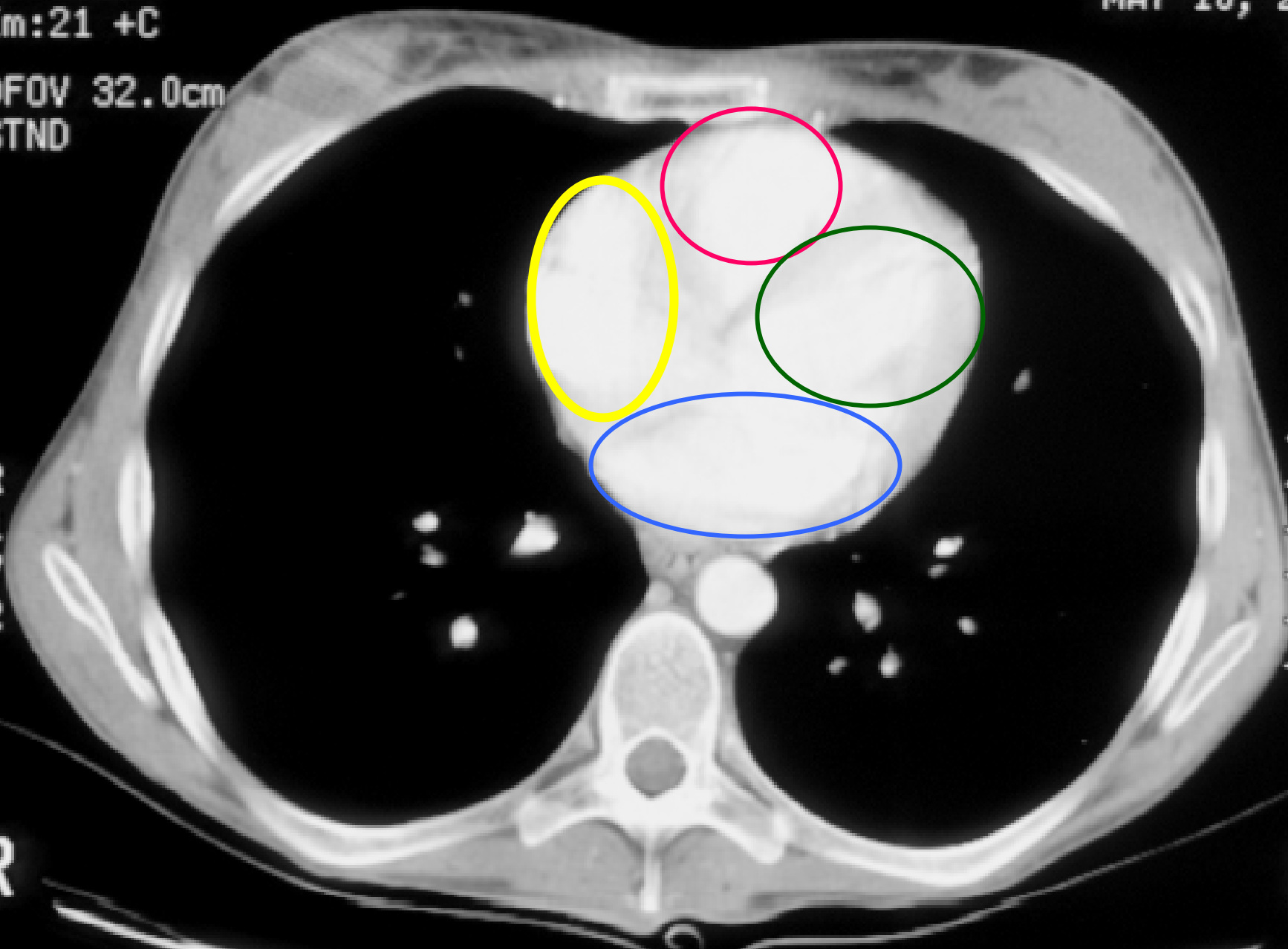

Cardiac Chambers



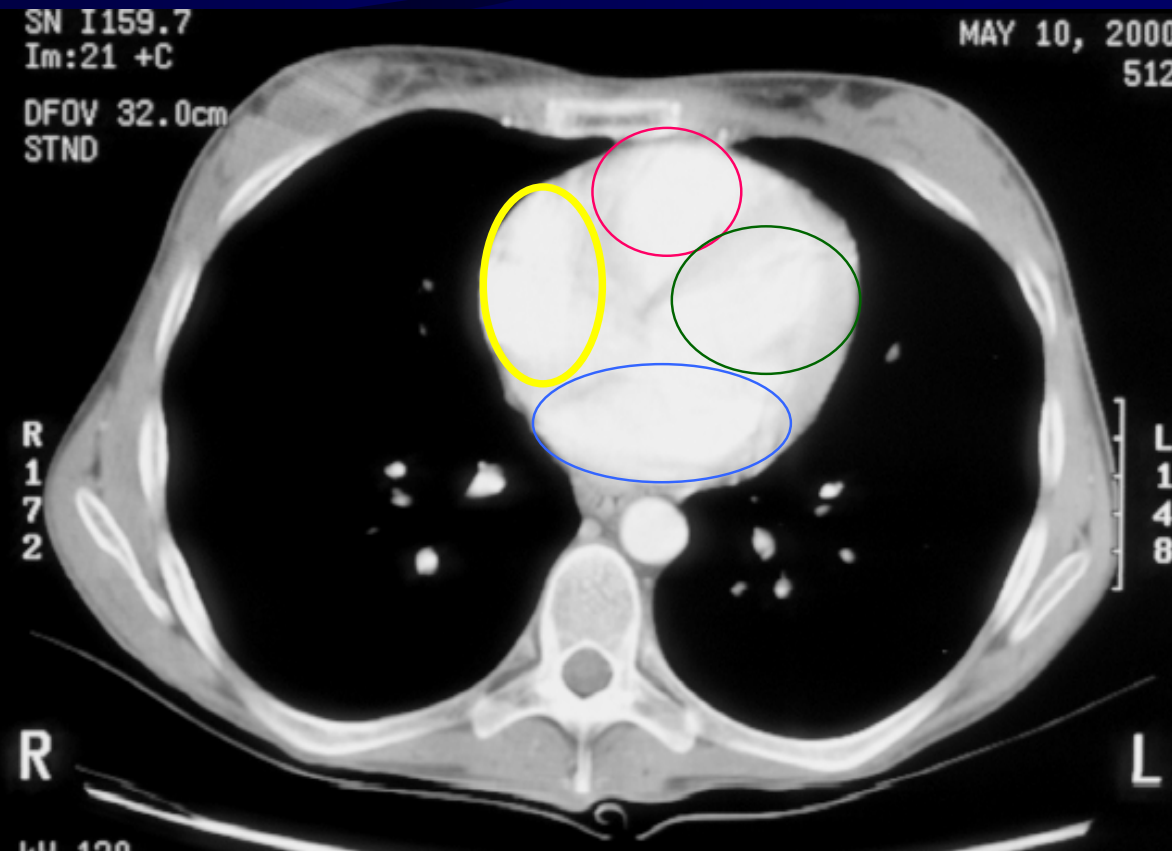

Blood flow
always
left
and
anterior