## Unknown Cases: Musculoskeletal Imaging Radiologic-Pathologic Correlation



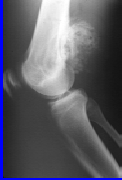

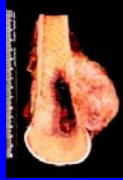

Timothy G. Sanders, Col, USAF, MC  
Vice Chair, Military Radiology  
Uniform Services University

## “Unknown Cases”

- Please review the following cases prior to the Radiology Pathology Correlation lecture on 23 January and develop a differential diagnosis for each case.

### Case1

- 15 y/o female with 2 month c/o knee pain



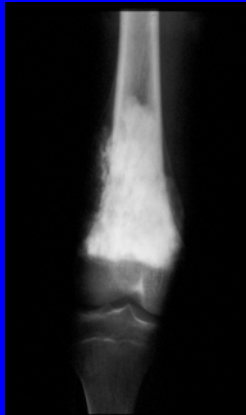

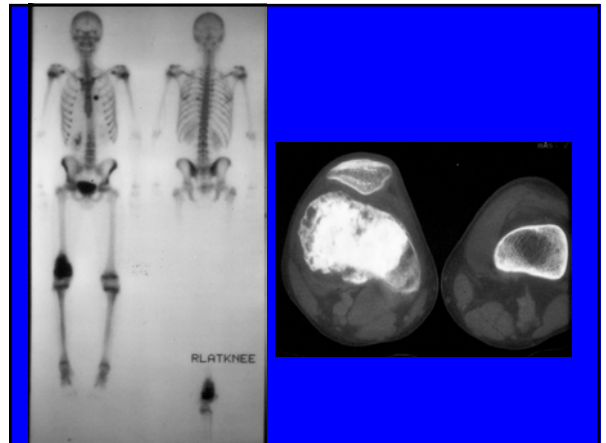

### Case 2

- 75 y/o male with history of prostate cancer and pain in lower extremity



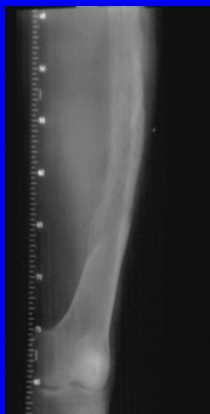

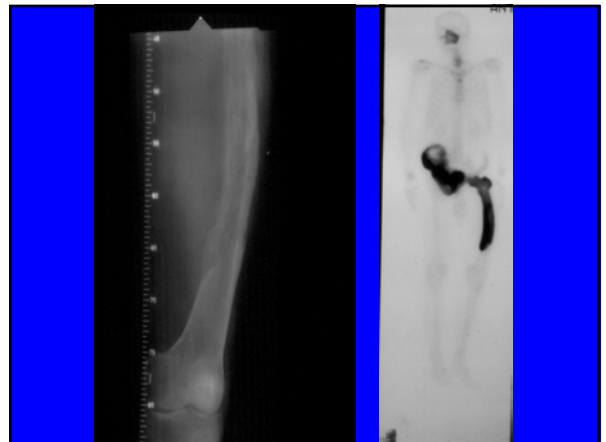

### Case 3

19 y/o airman basic  
with hip pain while  
running



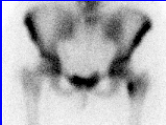

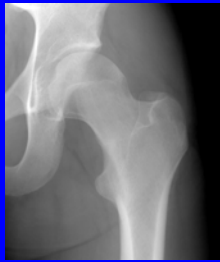

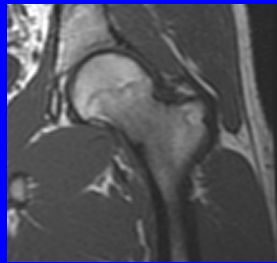

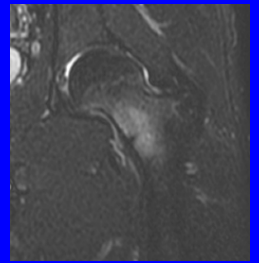

### Case 4

21 y/o Academy  
basketball player  
with pain in mid-  
thigh two weeks  
after blow to leg  
in practice



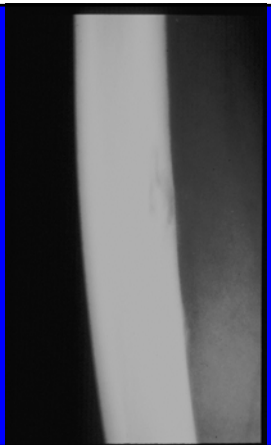

### Case 5

75 y/o male with great  
toe pain

