

CNS Emergencies: Trauma

James G. Smirniotopoulos, M.D.

Professor of Radiology, Neurology, and
Biomedical Informatics

Chair, Department of Radiology
Uniformed Services University
Bethesda, MD

<http://rad.usuhs.mil>

CNS TRAUMA

- Impact or Direct Injury
 - CONTACT Injury
 - Scalp/skull Abnormal
- Inertial or Indirect Injury
 - NON-CONTACT Injury
 - Acceleration/deceleration
 - Scalp/skull Normal

Types of Injury

- Primary Brain Lesions
 - Contusions
 - Shearing Injury
 - Immediate neurologic problem
- Secondary Brain Lesions
 - Mass Effect
 - Increased ICP
 - Herniation
 - Infarction
 - Variable Delay in Sx

Trauma Pathophysiology Matrix

	Non-Contact	Impact
Primary Injury to Brain	DAI/DWI (Axonal injury)	Contusion: • Coup • Contre-Coup Axonal injury
Secondary Injury to Brain	Subdural Hematoma	Epidural Hematoma Subdural Hematoma

Causes of Head Trauma

- Motor Vehicle Accidents
 - 50%
- Falls from a height
 - 10 - 20%
- Accidental
- Non-accidental (e.g. Child Abuse)
- Workplace
- Recreational

Roller Coaster Headache

- Roller Coasters can create 2.5 - 3.5 G's
- Grandpa rides with Granddaughter
 - She's screaming with excitement
 - He's subdued by a Subdural Hematoma

Reference:

Fukutake T, Mine S, Yamakami I, Yamaura A, Hattori T.
Roller coaster headache and subdural hematoma.
Neurology. 2000 Jan 11;54(1):264.
PMID: 10636168; UI: 20100123

Prague to Vienna - 19 June 2004



Hydroplaning Accident

- 9 passenger van
- All belted in
- 180 direction turn
- 2-1/2 turn barrel rollover
- No one blacked out
- Everyone walked away
- **Should we have been scanned?**

Indications for Imaging

- Acute Neurologic Deficit
- Observed L. O. C.
- Persistent HA
- Severe Trauma
- Obvious Injury

Normal GCS w/Minor Head Trauma

"CT can be safely limited to those who have ..."

- Headache
- Vomiting
- Age > 60 yrs
- Drug or EtOH intoxication
- Physical signs of trauma above clavicles
- Seizures

NEJM 2000;34: 100-1005

Patient Preparation

- Stable vital signs ?
- Intact Cx spine ?
 - Screening plain films
 - Immobilize neck
- Type of Exam
 - CT w/o Contrast
 - MR standard
 - MR special
 - Nuclear Medicine

Acute CNS Imaging: Results

- NCT
 - Mass Effect, Herniation, Shift
 - Blood, Edema, Ca ++
- ECT
 - Contusions, Infarcts
 - Infection, Inflammation
 - Tumors, AVM's
- MR
 - Mass Effect, Herniation, Shift
 - **MSI** or GRE (Gradient Refocused) for **Blood**
 - FLAIR & Diffusion Imaging for Shearing and Contusion injury

Relative Sensitivity

- MR Spectroscopy (decreased NAA)
- Magnetization Transfer Ratio
- Magnetic Susceptibility (MSI or GRE)
- Apparent Diffusion Coefficient
- Diffusion Weighted Imaging
- FLAIR
- Convention SE MR (T2W > T1W)
- **CT (ECT > NCT)**
- Skull Radiogram

Higher



Lower

3 Reasons for Getting an MR

- CT fails to explain Pt's Condition
- CT fails to explain Pt's Condition
- CT fails to explain Pt's Condition

Hospitalized patients need further evaluation with MR

MRI - Blood Sequence Imaging



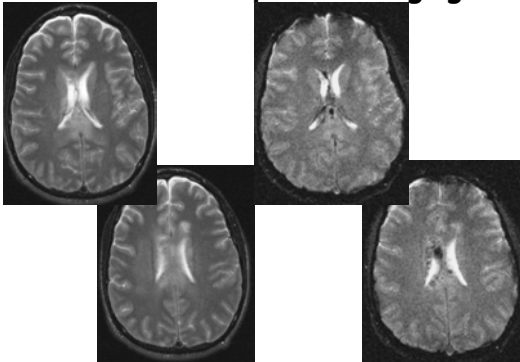

Animal Head Trauma

- Head Bangers
 - Wapiti
 - Elephants
- Woodpeckers
 - A fibrocartilage "cushion" on beak

CENTRIPETAL APPROACH

(outside to inside)

- SCALP
- CALVARIUM
- EPIDURAL
- SUBDURAL
- SUBARACHNOID
- INTRA-PARENCHYMAL
- INTRA-VENTRICULAR

CNS TRAUMA -- SUBGALEAL

- Between periosteum of OUTER table and the GALEA (under scalp fat)
- In CHILD, significant blood loss
- Spontaneous decompression of intracranial (Epidural) hematoma

- Linear
- Stellate
- Depressed
- Basilar
- Eggshell

A lateral skull radiograph showing a large, well-defined, lytic lesion in the parietal bone. Three black arrows point to the lesion, which is located in the upper parietal region. The lesion is roughly oval-shaped with a thin rim of sclerosis. The surrounding bone is relatively normal in density.



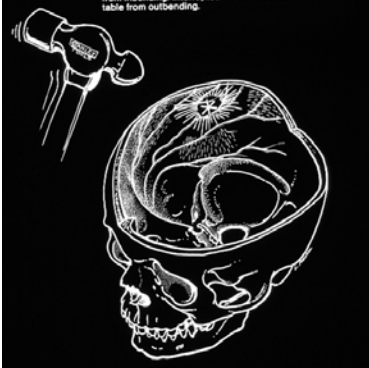

- RHINORRHEA (CSF)
- OTORRHEA (CSF / Hemotympanum)
- PNEUMOCEPHALUS
 - air in sulci
 - air and fluid/levels in sinuses
- RACCOON EYES
 - periorbital ecchymoses
- BATTLE'S SIGN
 - Retroauricular ecchymoses

BASILAR SKULL Fx:

- CSF LEAK
 - Infection
 - Pneumocephalus
- CNN. INJURY
 - Deficit Acute or Delayed
- VASCULAR TRAUMA
 - Laceration or dissection
 - Occlusion & infarction
 - FISTULAE (C-C)

TEMPORAL BONE Fx

- Longitudinal
 - most common (70-90%)
 - parallel to petrous ridge
 - CSF oto-/rhino-rrhea (conductive hearing loss)
 - facial (VII n.) (10-20%)
- Transverse, less common (10-30%)
 - perpendicular to petrous ridge
 - labyrinth/cochlear destruction
 - sensorineural (VIII - both parts)
 - facial (VII n.) (40-50%)

Blow-Out Fx

- Blunt force trauma (e.g. Ball or fist)
- Hydraulic (pressure) forces increased intra-orbital pressure
- Fractures thin bones
 - Floor (orbital process of maxilla)
 - Medial (20-50%) (lacrimal and ethmoid)
- Herniation and entrapment
 - orbital fat & EOM (inf. Oblique)

Healing Skull Fracture

- INFANTS:
 - 3-6 mo.. (without a trace!)
- CHILDREN (5-12 yrs):
 - 12 mo.
- ADULTS:
 - 2-3 yrs. (persistent lucency, mimics vascular groove)
 - "Growing" fracture
 - Leptomeningeal cyst
 - Herniation of SAS (w/CSF) through Fx
 - Pulsation erodes bone

MEMBRANE HEMATOMAS:

- Subgaleal
- Subperiosteal Outer Table
 - Cephalohematoma
- Subperiosteal Inner Table
 - Epi (Extra) Dural
- Subdural
 - 'Epi-arachnoid'
- Subarachnoid ***
- Parenchymal Hematoma
- Intra-ventricular

EPIDURAL HEMATOMA

CNS TRAUMA EPIDURAL HEMATOMA

- **Young Men (20-40's)**
 - Head Trauma frequent
 - Also, dura (periosteum) more adherent in older people
- Acute presentation
- Skull fracture (90%)
- Bi-convex, hyperdense- limited by sutures

EPIDURAL HEMATOMA

Source of Bleeding

- **MENINGEAL VESSELS**
 - **Arterial (high pressure)**
 - Venous (low pressure)
- **DURAL SINUS**
 - High flow, low pressure
- **OTHER**
 - Diploic veins (Fx)
 - Marrow sinusoids

EPIDURAL HEMATOMA

- Significant trauma
- Fracture & concussion (l.o.c.)
- **Lucid Interval**
 - Pt Wakes Up
 - 40% pts.
- Delayed neurologic Sx (hrs. Later)
- Herniation, coma and death

EPIDURAL HEMATOMA



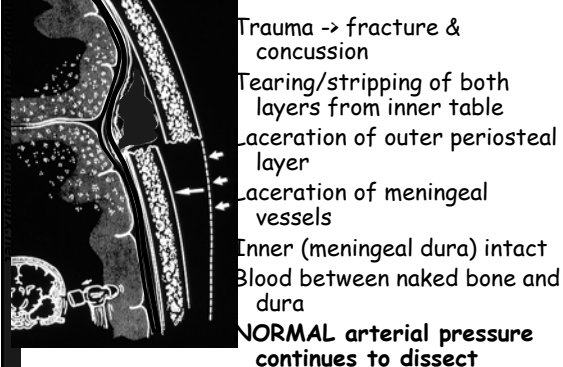

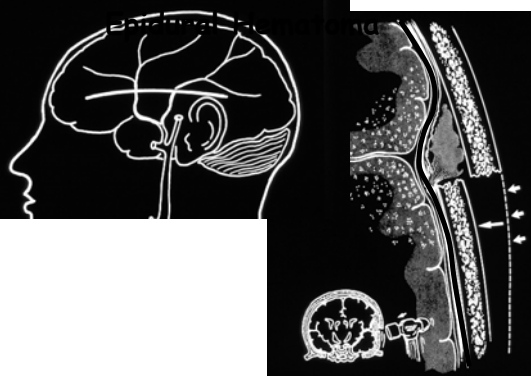

Epidural Hematoma

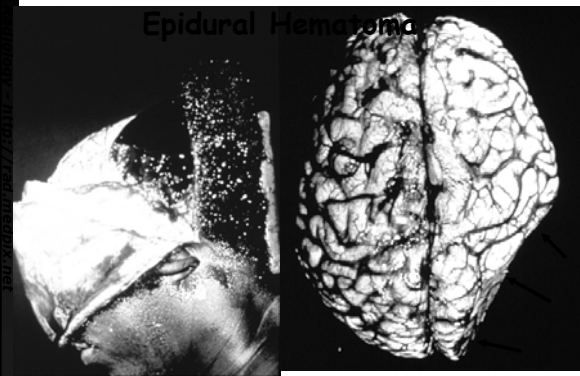

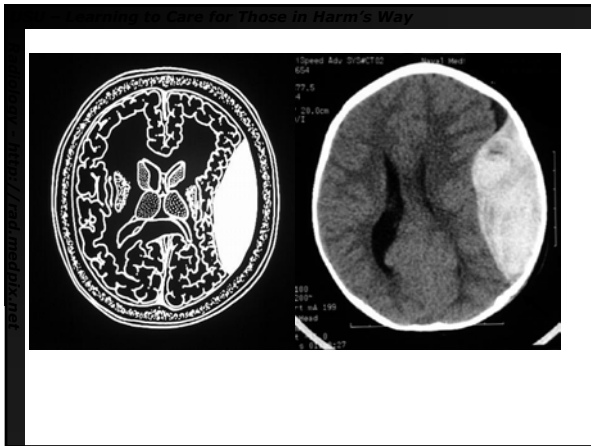

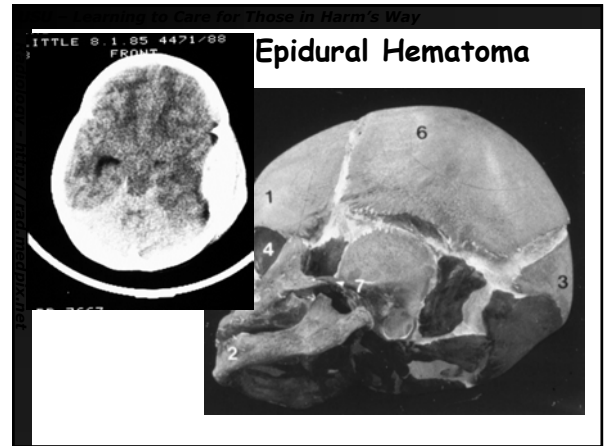

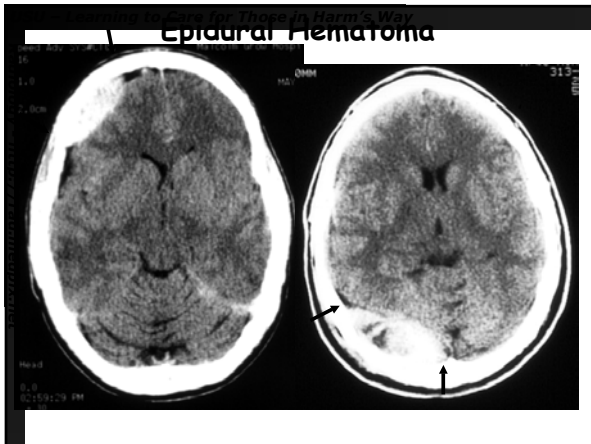

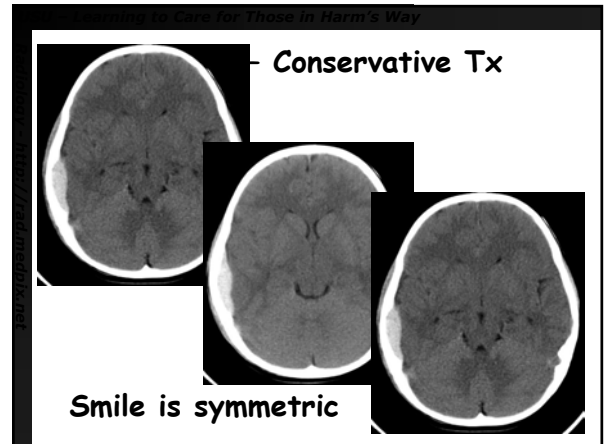

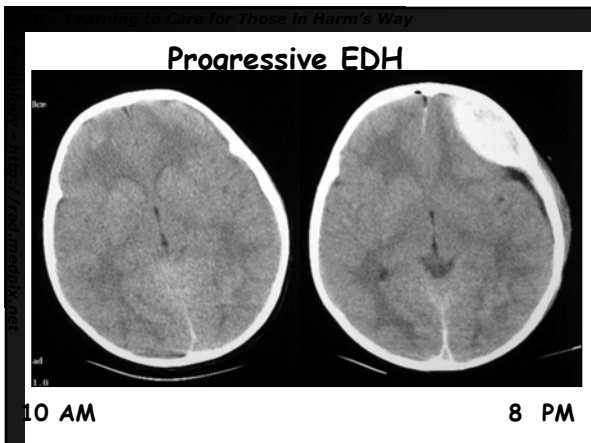

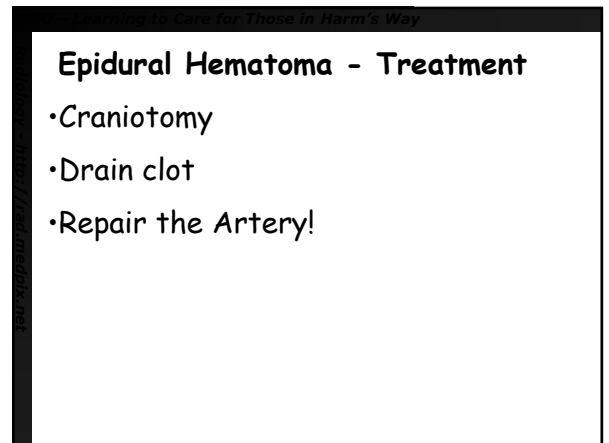

SUBPERIOSTEAL HEMATOMA

- CEPHALOHEMATOMA
 - (Birth trauma)
 - (outer table, sub-periosteal)
- EPIDURAL HEMATOMA
 - (Inner table, "sub-periosteal")

Cephalohematoma Birth Trauma



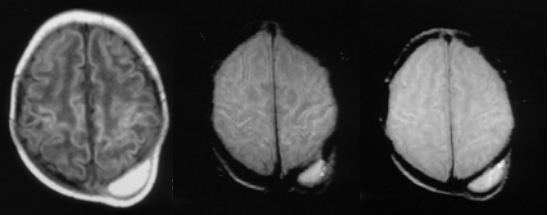

SUBDURAL HEMATOMA

- Extremes of age
 - Infants/elderly
- Subacute presentation
 - Days or weeks after trauma
- Fracture not needed
- Crescentic
 - Not hyperdense
 - Crosses sutures commonly
 - Interhemispheric fissure (kids)
- Epi - Arachnoid

SUBDURAL HEMATOMA - Source of Blood

- Laceration Of Cortical Aa. and Vv.
 - Direct: Penetrating Injury
- Large Contusions
 - Direct/indirect: "Pulped Brain"
- Torn Bridging (Cortical) Veins
 - Indirect
 - Acceleration-deceleration

Subdural Hematoma



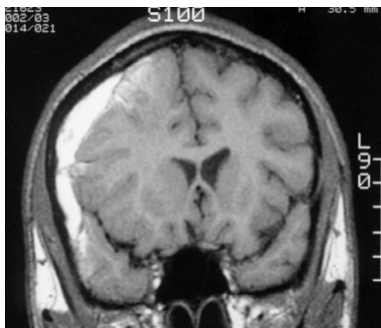

SUBDURAL HEMATOMA

- Acceleration-deceleration
- Sagittal Plane
 - Causes Oscillation Of Brain
 - Brain LAGS Behind Skull
- Bridging Veins Stretch & Tear
 - Venous Bleeding (Slow)
 - Multiple and Bilateral Veins
- Dissection Of Subdural Space
 - Under Dura - Over Arachnoid
 - Spreads around convexity
 - Into the interhemispheric fissure (child)

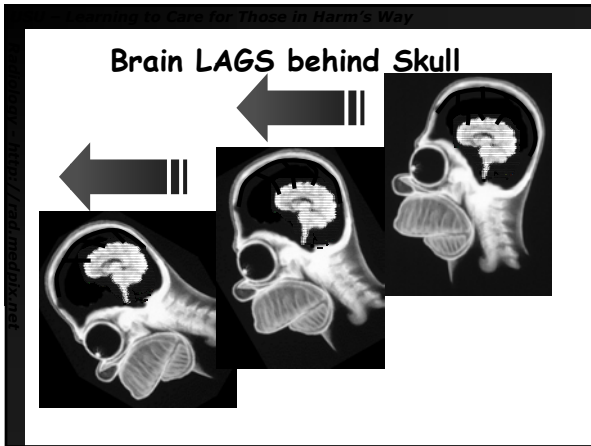

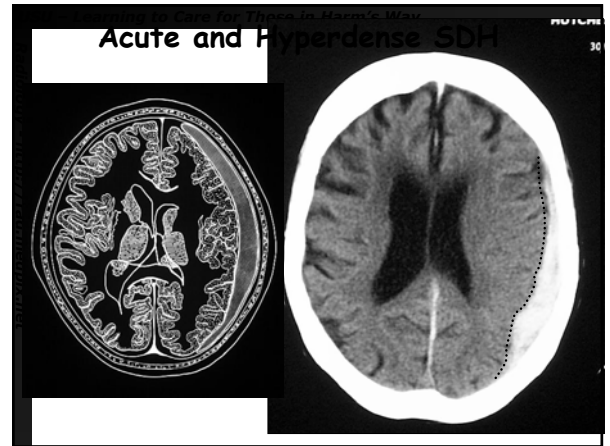

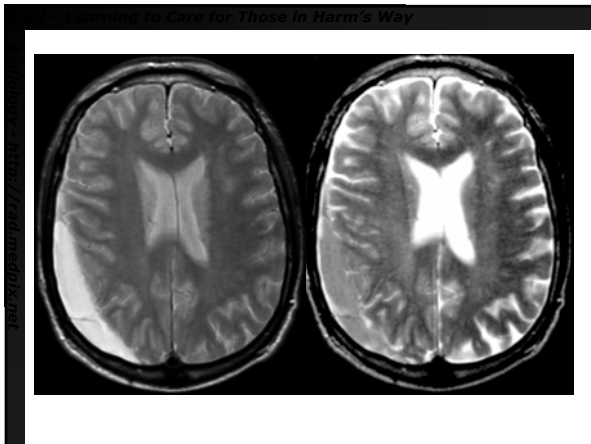

Learning to Care for Those in Harm's Way

SUBDURAL HEMATOMA

- ACUTE (0-7 days)
 - HYPERDENSE (65-90 Hu)
- SUBACUTE (7-22 days)
 - ISODENSE (20-40 Hu)
- CHRONIC (>22 days)
 - HYPODENSE (0-20 Hu)

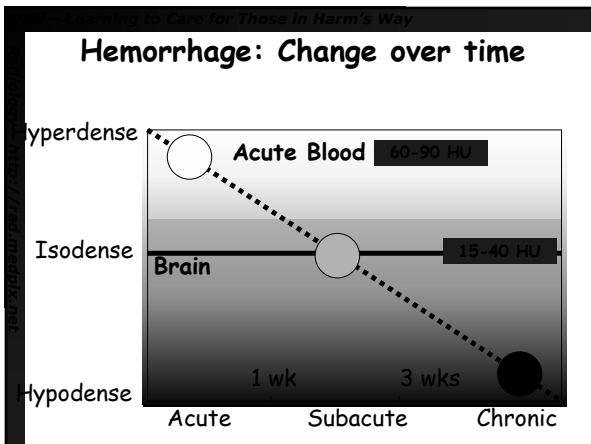

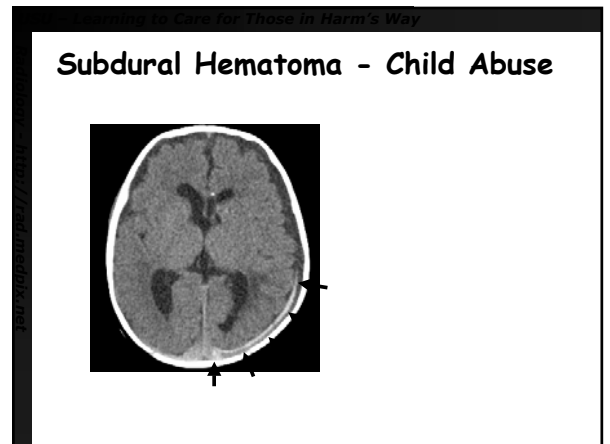

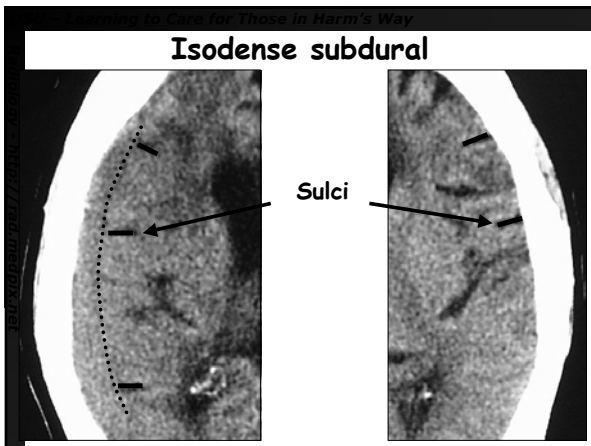

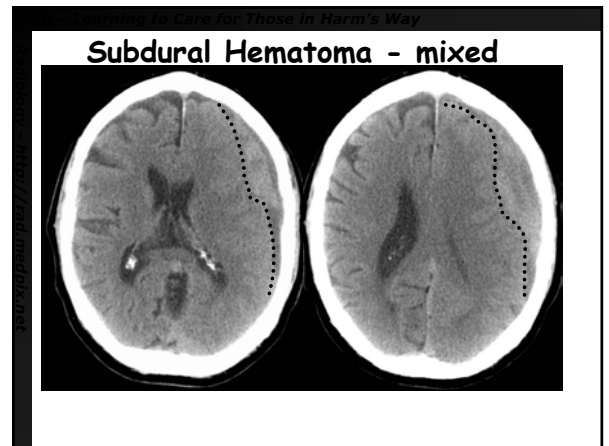

Learning to Care for Those in Harm's Way

SUBDURAL COLLECTIONS

- Acute SDH - hyperdense
- Subacute SDH - isodense
- Chronic SDH - hypodense
- Hygromas
 - Hypodense, isointense to CSF
 - CSF leak from arachnoid tears
- Effusions
 - Hypodense (meningo-encephalitis, esp. H.flu)



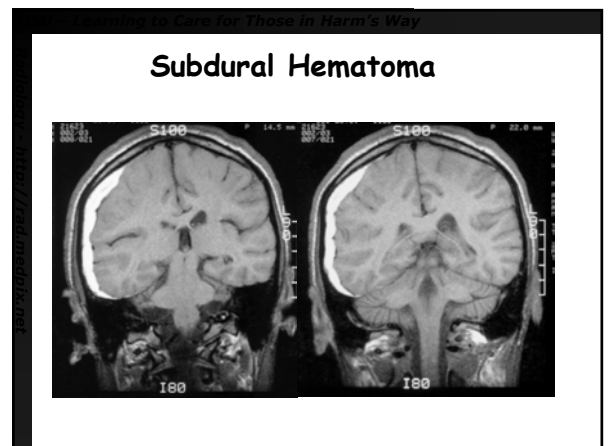

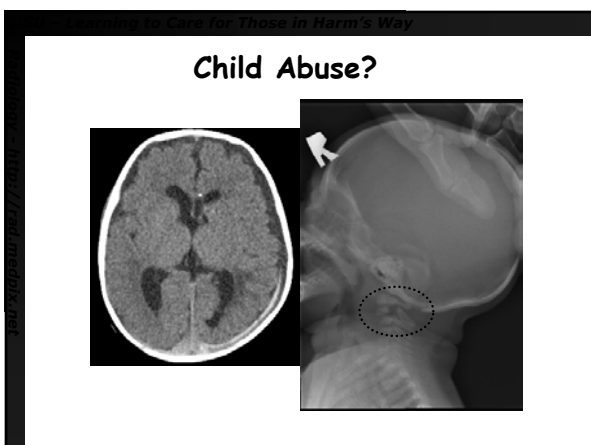

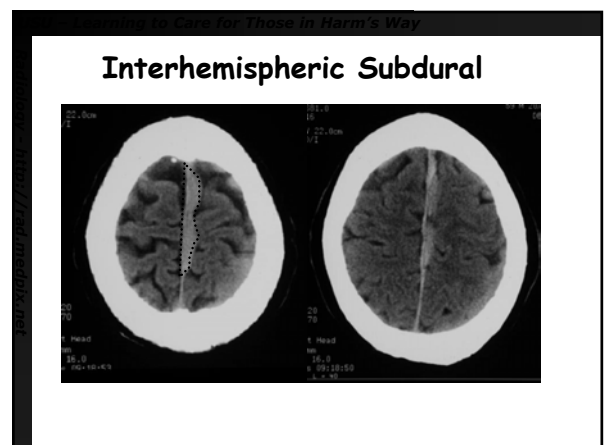

INTERHEMISPHERIC FISSURE and the FALX SIGN

- Normal Falx:
 - thin white line, may see CSF parallel
- Subarachnoid Blood:
 - anterior, zig-zag, reaches the corpus
- Subdural Hematoma:
 - posterior, straight, doesn't touch the corpus callosum

Subdural Hematoma



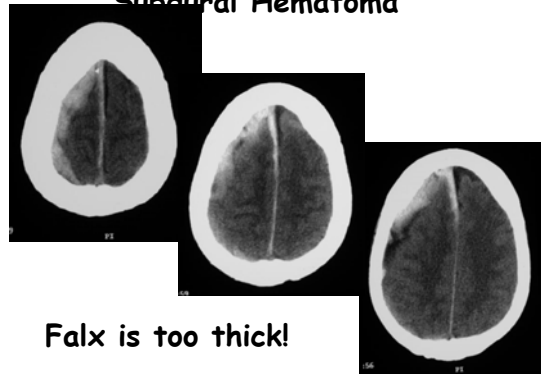

Falx is too thick!

Subarachnoid Hemorrhage

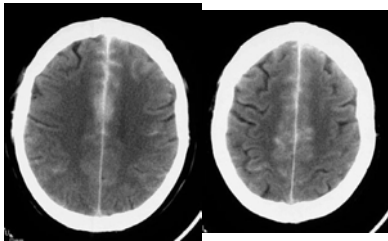

Zig-Zag into Sulci

Child Abuse

- The "Multiple Sclerosis" of trauma:
 - Lesions separated in space
 - Lesions separated in time
- Ophthalmoscope Exam Required
 - Retinal hemorrhage highly correlated with non-accidental trauma
- Skeletal survey?

Subdural = Epi - Arachnoid



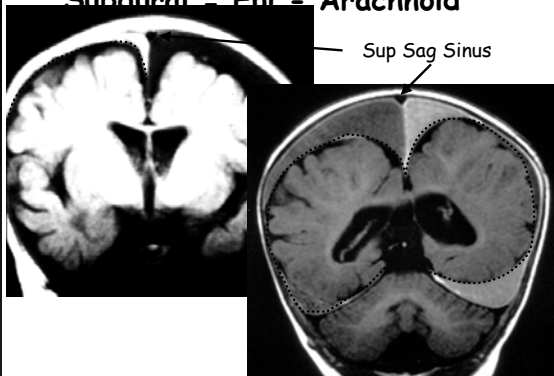

Subdural = Epi - Arachnoid



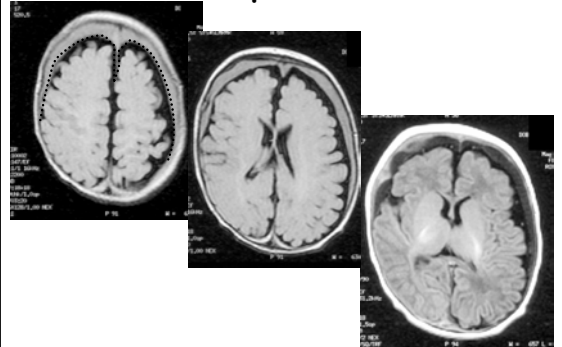

Subdural = Epi - Arachnoid



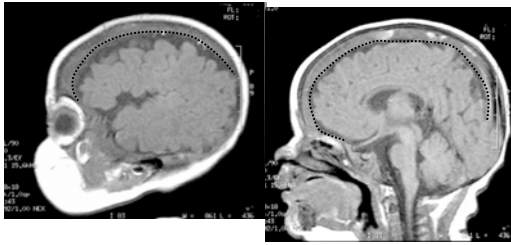

MAGNETIC RESONANCE

Imaging of Hemorrhage

Blood Product	T1W	T2W
Oxyhemoglobin	Iso	Iso
De-oxy Hgb	Iso (1-3hrs)	Low (2hrs)
Met-Hgb (in cells)	Hi (3-14hr)	Low
Met-Hgb (in soln.)	Hi	Hi (hrs-wks)
Hemichromes	Low	Low
Hemosiderin	Low	Lower

Subdural Hematoma

- ISOLATED SDH:
 - Infants/Elderly
 - Subacute/Chronic
 - Presentation w/Mild Deficit
- COMPLICATED SDH:
 - Middle Age
 - Acute Presentation
 - Complex Injuries (Incl. DAI, etc.)

Cerebral Contusion

CEREBRAL CONTUSION

- Traumatic/mechanical disruption of small (capillary) vessels
- Extravasation of whole blood, plasma (edema) and RBC's
- Admixture of blood mixed with native tissue (petechial hemorrhage)
- Mottled / speckled density ("salt and pepper" on CT)

CEREBRAL CONTUSION

naming conventions

- COUP (SAME SIDE AS IMPACT)
 - (w/fractures, small area of impact)
- INTERMEDIATE (CENTRAL)
 - (DAI/Shearing Injury)
- CONTRE - COUP (OPPOSITE IMPACT)
 - (w/falls, broad surface of impact)

Coup: Moving object strikes head



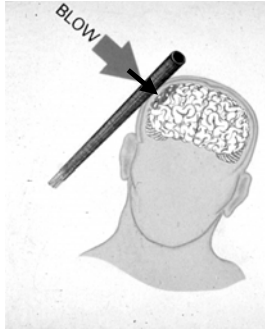

Forces transmitted directly through skull to underlying brain cortex

Contrecoup: Moving head strikes object

Moving head strikes the ground - a broad flat surface, forces indirectly transmitted to brain.



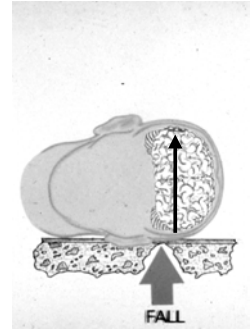

Coup vs. Contrecoup



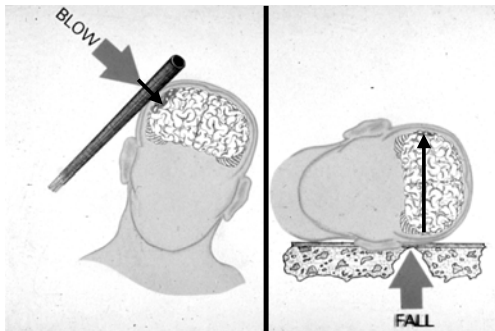

Tides of CSF



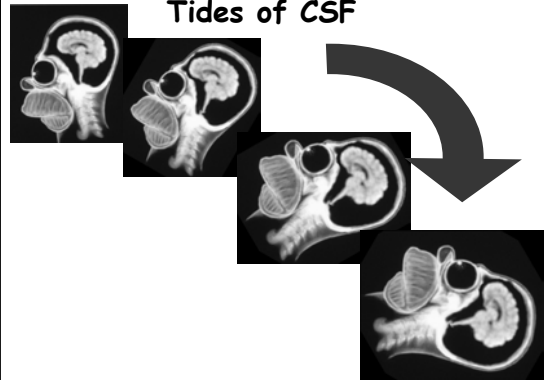

Pressure Waves

Negative
Pressure
Wave



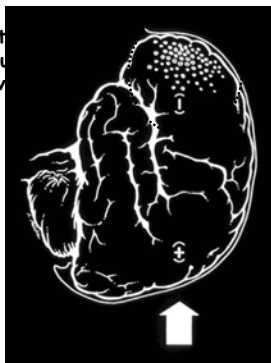

Cavitation

Positive
Pressure
Wave



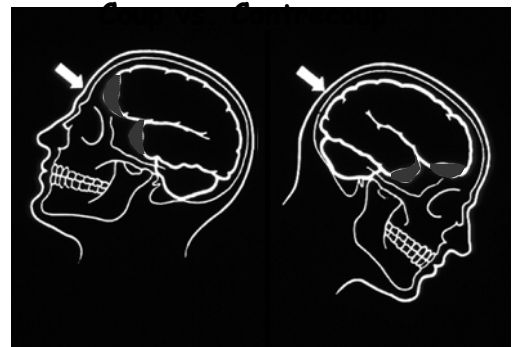

CEREBRAL CONTUSION

- MECHANICAL INJURY TO VESSELS
 - Extravasation of whole blood
- PETECHIAL / PERIVASCULAR HEMORRHAGE
 - Admixture of tissue and blood
 - average density may NOT be high
- SWELLING/MASS EFFECT
- MAY PROGRESS TO HEMATOMA
 - If larger vessels are damaged
 - large confluent mass of blood



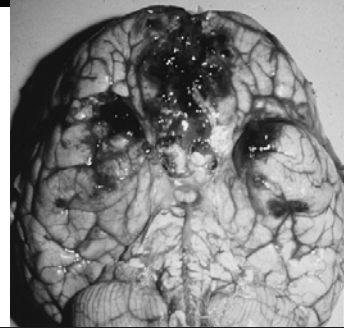

Temporal Tips
Orbitofrontal Gyri

Cerebral Cortical Contusion

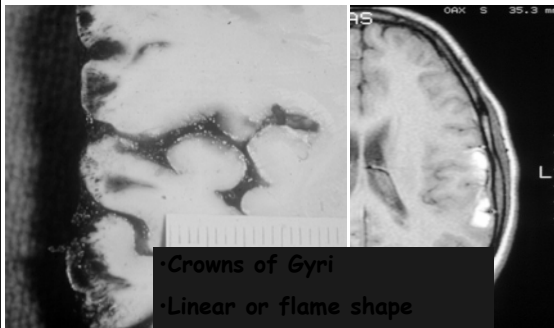

- Crowns of Gyri
- Linear or flame shape
- NOT in depths of Sulci

Cerebral Contusion



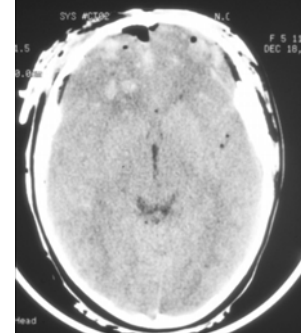

Cerebral Fx Contusion



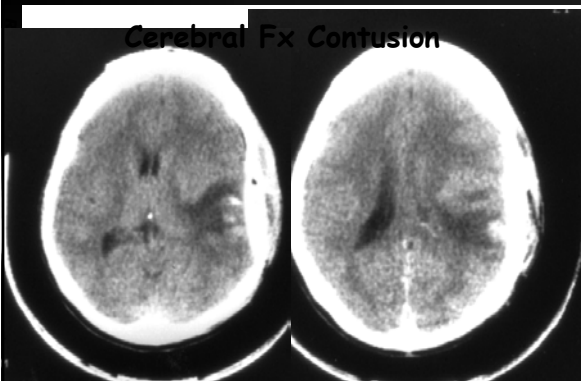

CEREBRAL CONTUSION

- CT Hypodense (EDEMA)
 - Isodense (mass)
 - Hyperdense (mottled, speckled)
- MR Variable Intensity
 - (GRE) - Hypointense
 - Hyperacute Blood
- COUP CONTUSION
 - ASSOCIATED w/Fx

Cerebral Contusion



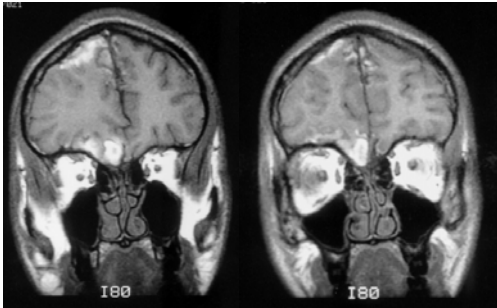

SHEARING INJURIES

- **Deep lesions**
- High Velocity (MVA) Trauma
- Acceleration/Deceleration
 - Especially CORONAL angular momentum
 - Side Impact (Running a Red Light)
- Do not require an impact or Fx.
- **"SHEARING OF AXONS"**
 - Breaks connections
 - Actual force may be tension
- **"SHEARING" of Small WM VESSELS**
 - Small (petechial) hemorrhages

Deep Lesions - Coronal Forces



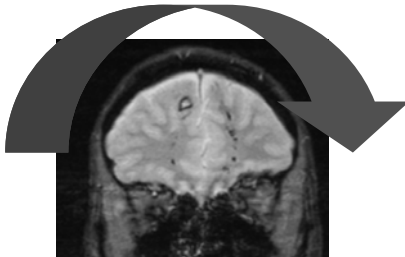

Angular momentum in the Coronal Plane:
Running a Red Light ... T-Bone the cars

Deep Lesions - Terminology

- Intermediate Contusions
- Shearing Injury
- Diffuse White-matter Injury (DWI)
- **Diffuse Axonal Injury (DAI)**

DWI/DAI = Deep Lesions

- <15mm diameter and BELOW cortex
- Subcortical and Hemispheric WM
- Corpus Callosum
 - posterior body
 - splenium
- Brain stem
 - Dorsolateral Quadrant of Upper BS
 - Deep BS
 - Ventral BS

DIFFUSE AXONAL INJURY

- Neurologic Sx Begin at Impact
- Some have Immediate L.O.C.
- Some have Persistent Vegetative State
- Pathology:
 - foci of hemorrhage in callosum, brainstem, etc.
 - axon retraction balls (ARB)
- Long-Term Survivors:
 - microglial clusters
 - foci of demyelination

Axon Retraction Balls



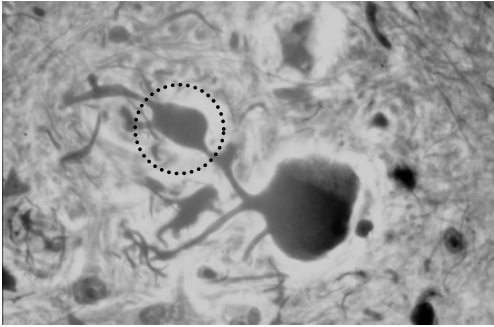

DAI or DWI

- Non limited to White Matter
 - Basal Ganglia and Thalamus
- Some patients in "Coma"
 - Different types of "Coma"
 - Global lesions
 - Small focal lesions (e.g. Reticular formation)
- Some have subtle changes on specialized psychometric tests

Experimental Model



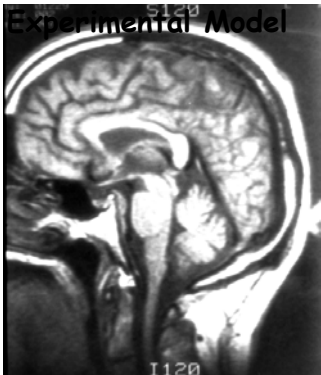

Experimental Model



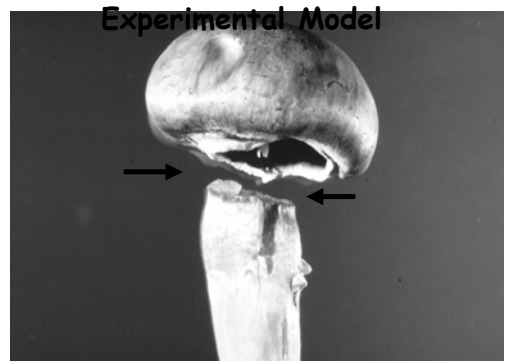

Pontomedullary Tear



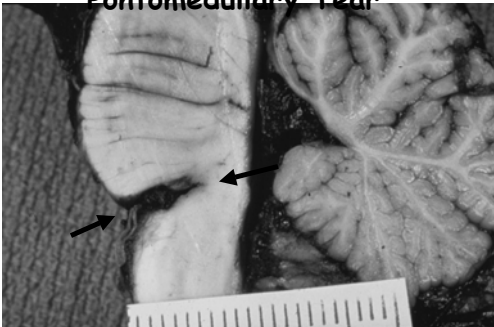

Dorsolateral Brainstem



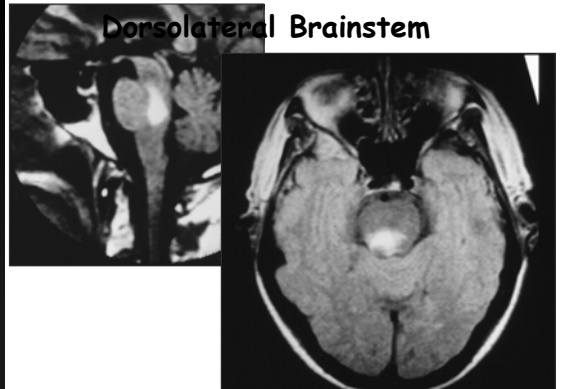

Diffuse axonal injury (Magnetic Susceptibility)



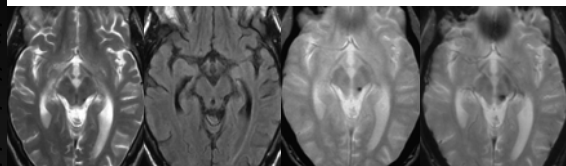

TSE T2 Turbo FLAIR FLASH T2* FLASH T2*
TE: 15 ms TE: 35 ms

Ref. Parizel PM et al. Eur. Radiol. 1998; 8: 960-965

CT vs. MR (GRE)



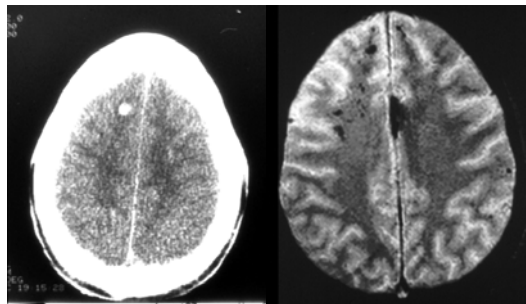

Corpus Callosum -> Ventricle



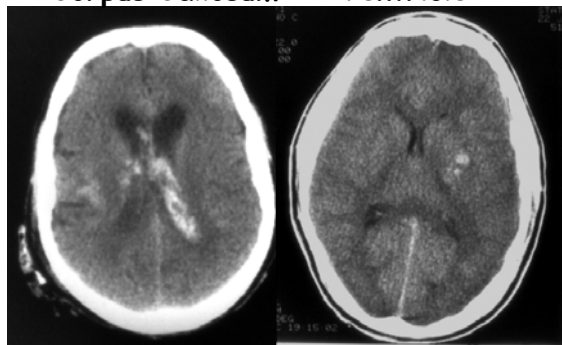

Corpus Callosum and BG

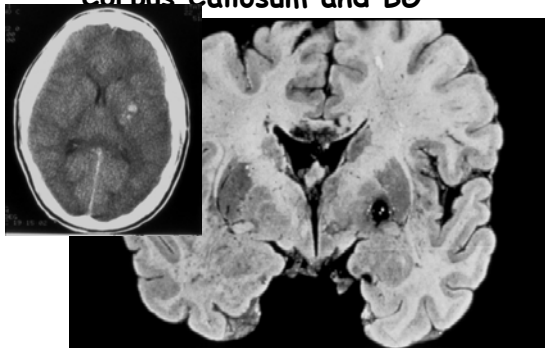

Diffuse White-Matter Injury



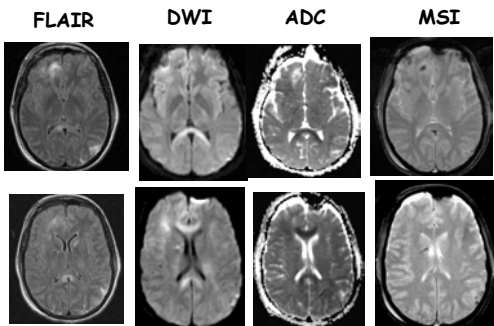

Thanks to Pam Schaefer, MGH

Unconscious Patient - CT

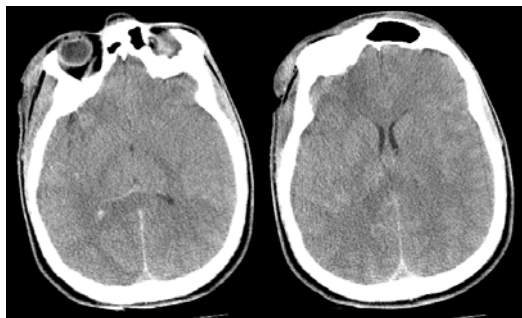

Thanks to Pam Schaefer

Diffuse Axonal Injury - FLAIR



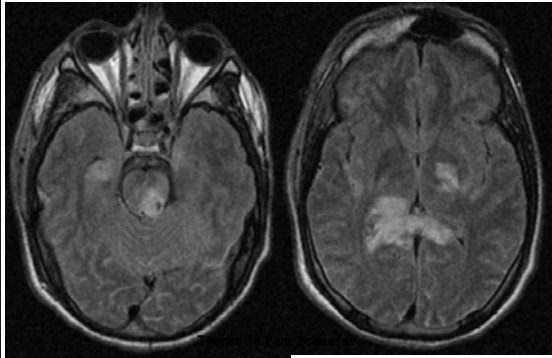

Diffuse Axonal Injury - MSI



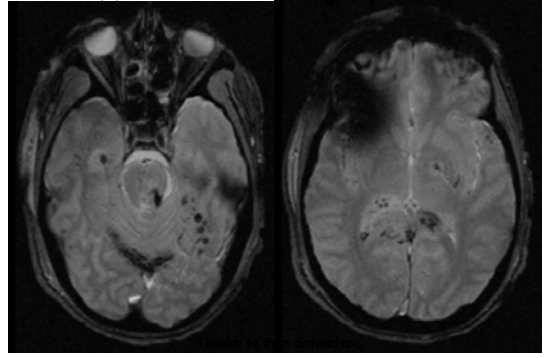

Shearing Injury - Deep Lesions



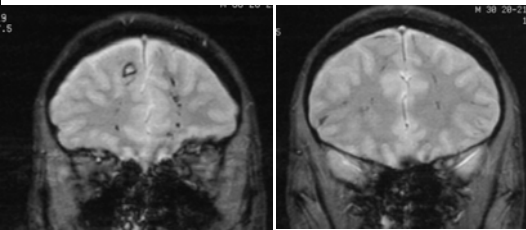

Shearing Injury vs. Contusion



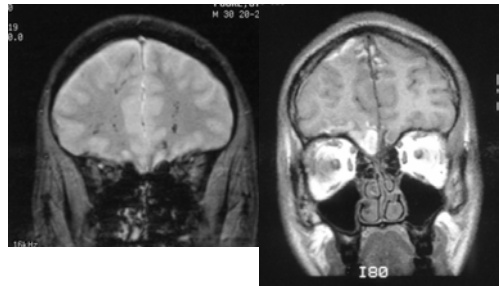

Contusions are surface lesions

CNS TRAUMA - Summary



- Epidural Hematoma (subperiosteal)
 - acute, convex, white
- Subdural hematoma (epi-arachnoid)
 - variable shape, density, age
- Contusion (petechial)
 - Surface - cortex, coup/contra
 - Dark on GRE - CT "speckled"
- Axonal injury (DAI)
 - Deep - subcortical WM, corpus callosum and basal ganglia